



# Patient Education

Before & After Gallery

---

*Kimberly Cockerham, MD, FACS*

Before & After:  
Upper Lid Blepharoplasty



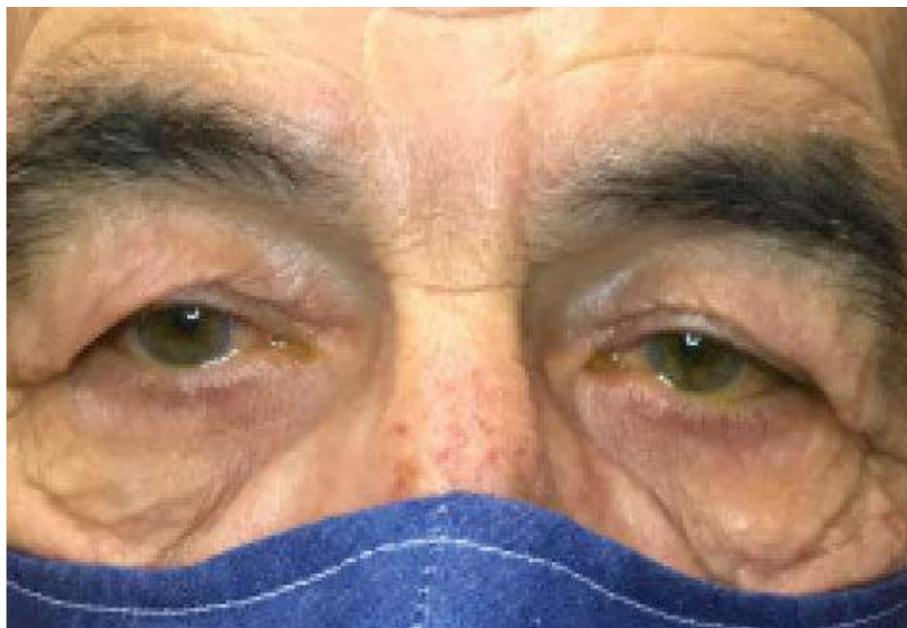

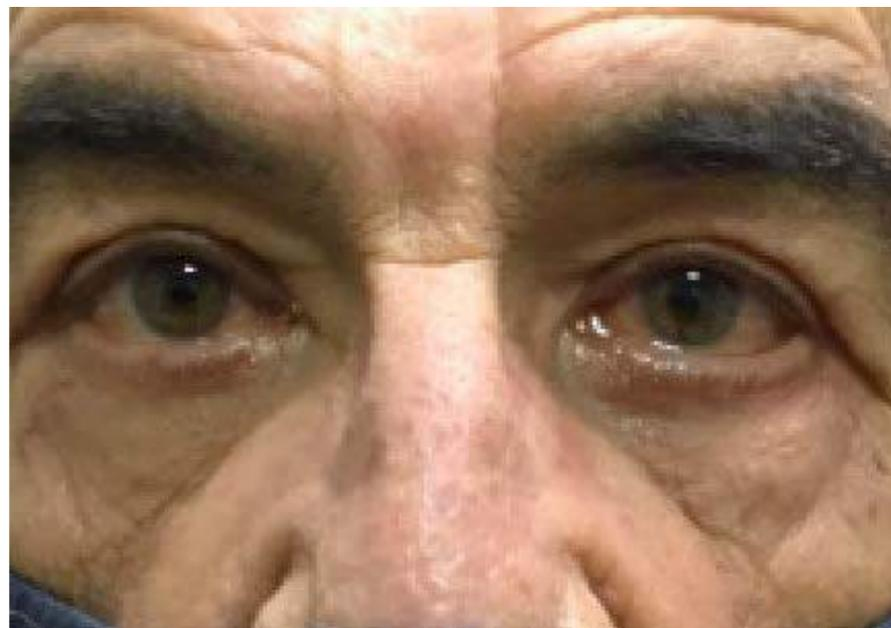

Before & After:  
Upper Blepharoplasty



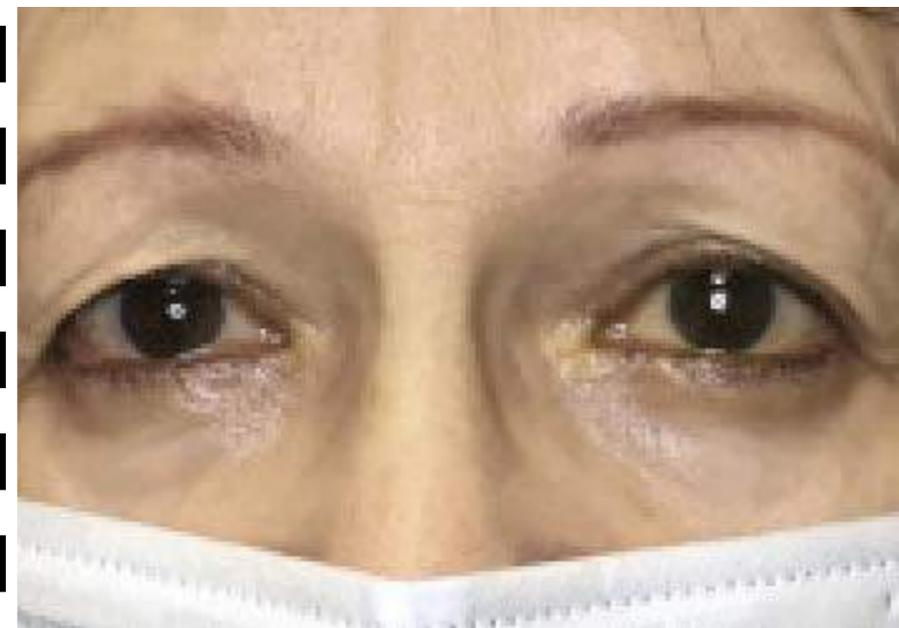

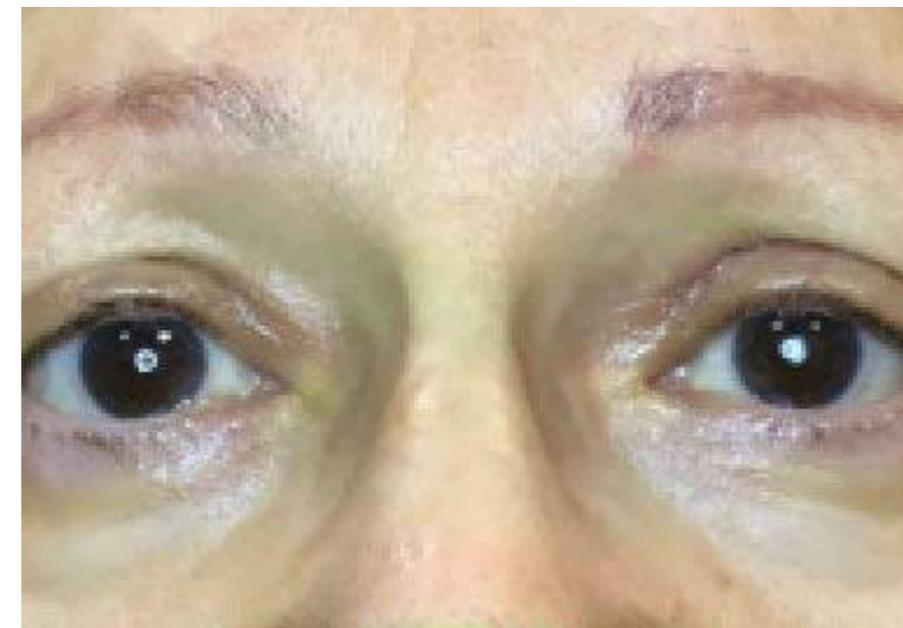

Before & After:  
Upper Lid Blepharoplasty



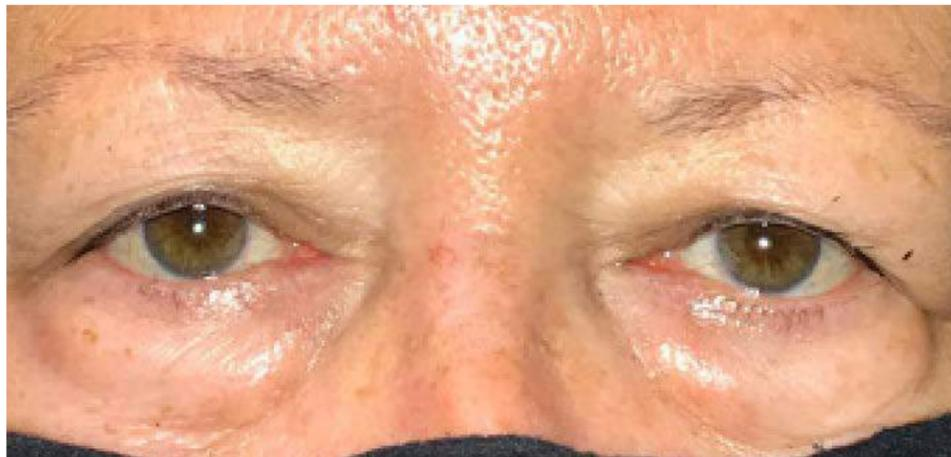

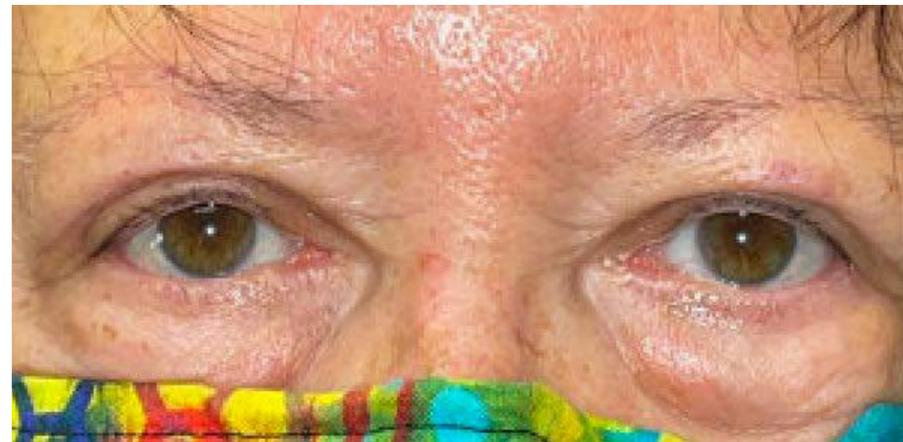

Before & After:  
Upper Lid Blepharoplasty





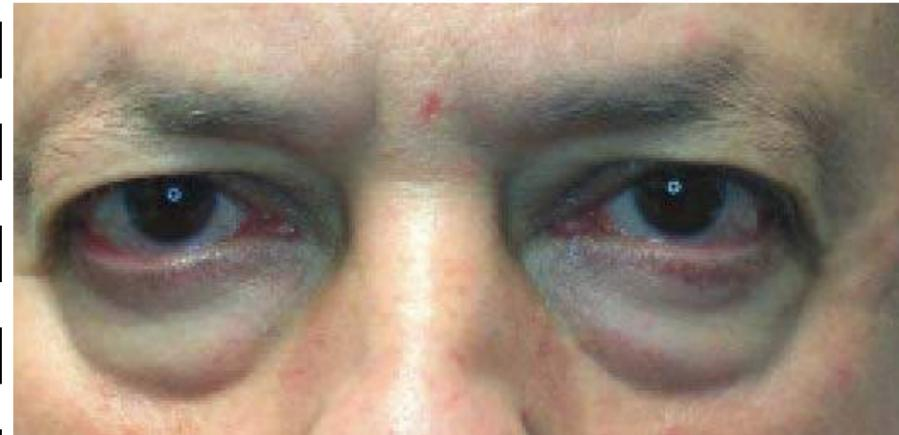

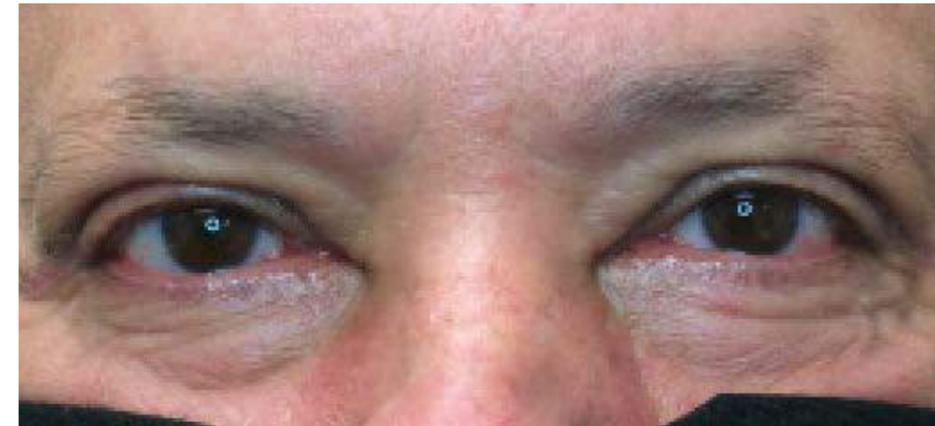

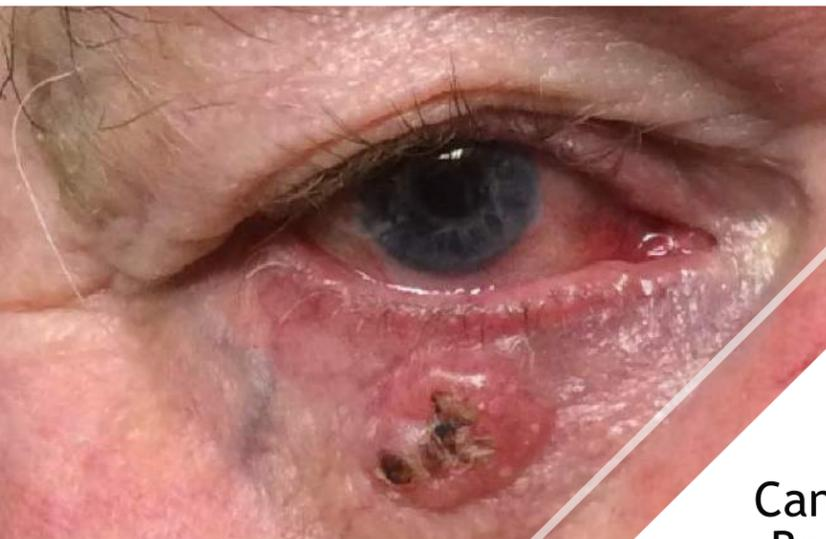

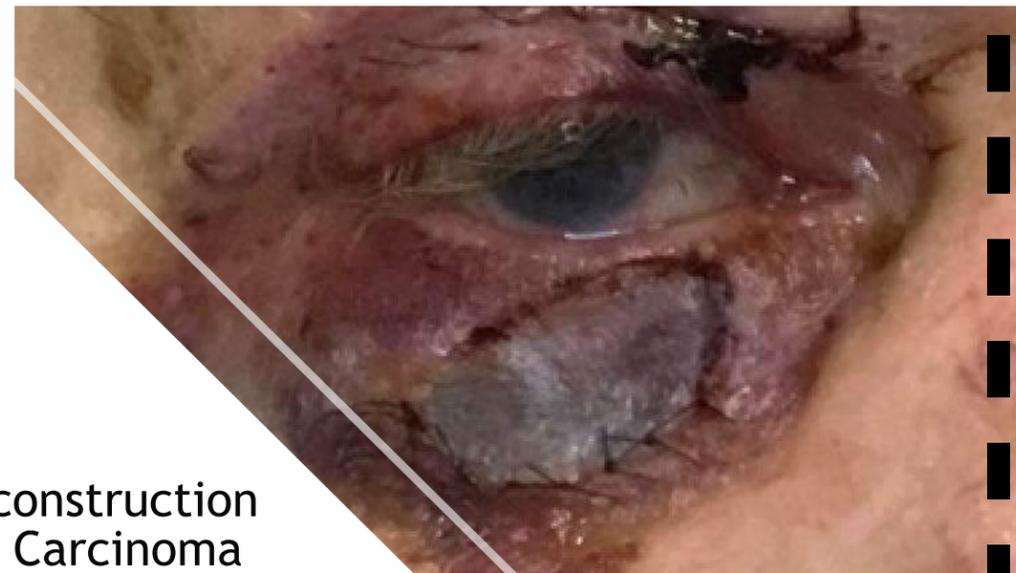

Cancer Reconstruction  
Basal Cell Carcinoma  
B & A  
skin graft



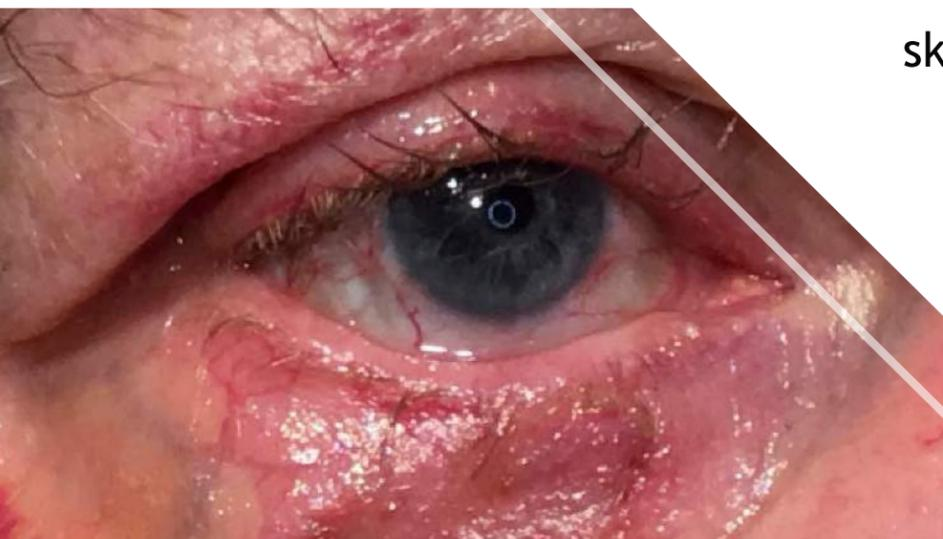

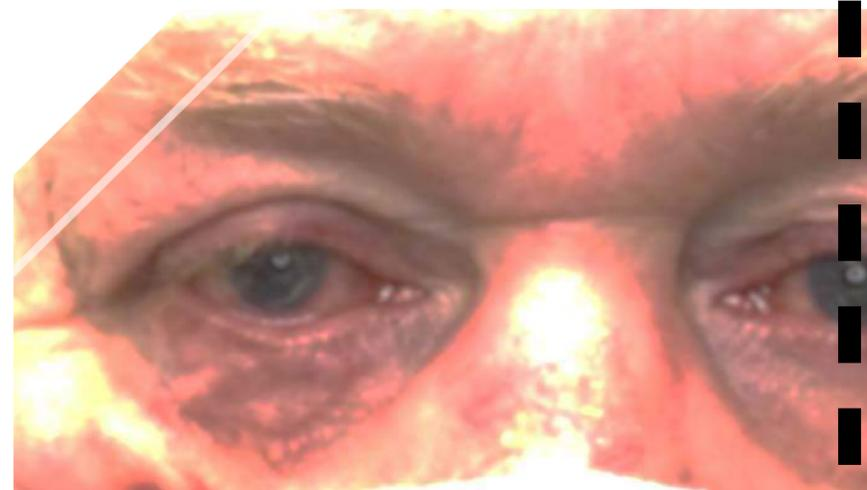

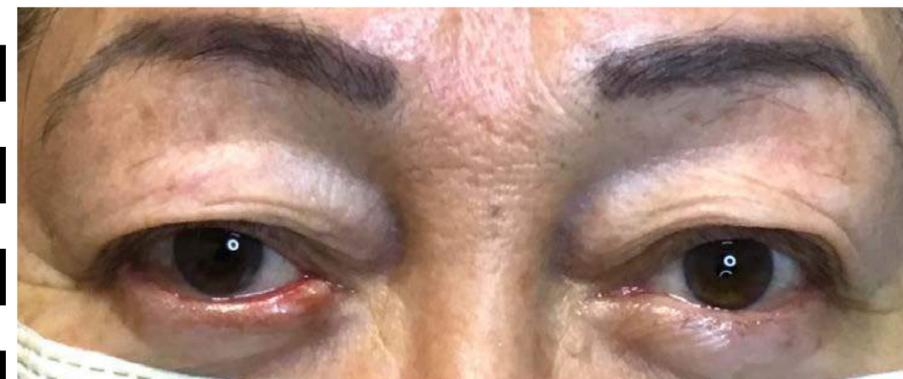

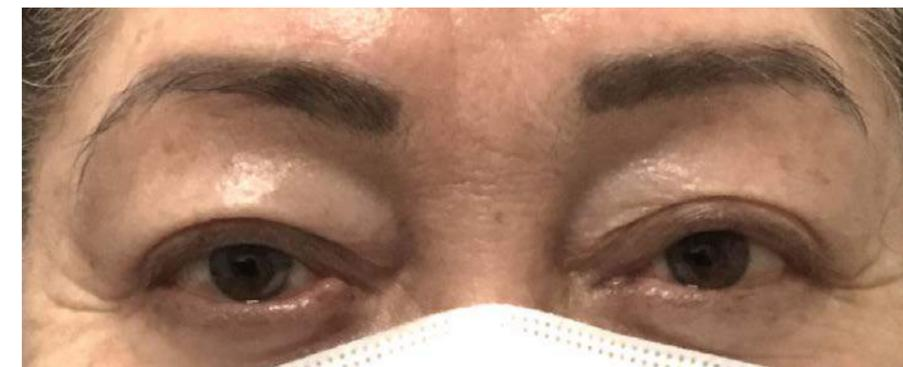

Before & After: Upper Lid Blepharoplasty  
and Right Lower Lid Ectropion



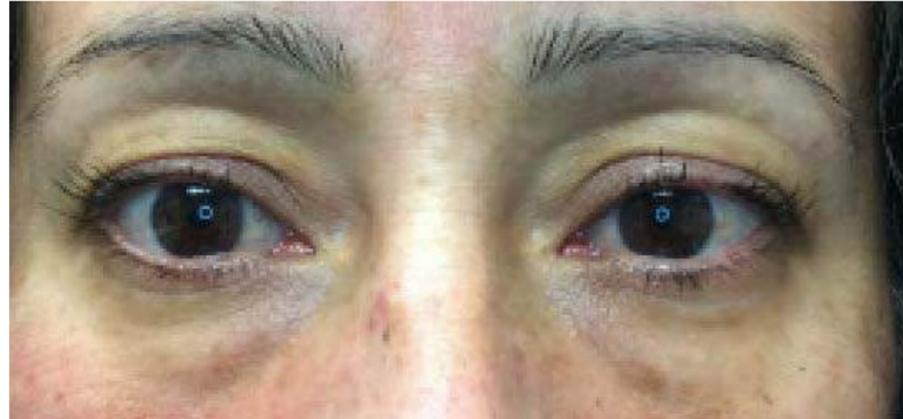

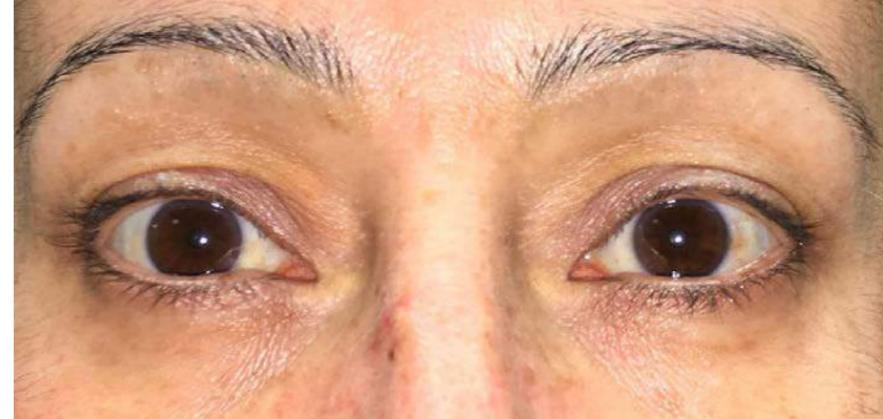

Before & After: Transconjunctival Lower Lid  
Blepharoplasty (Cosmetic Self Pay)



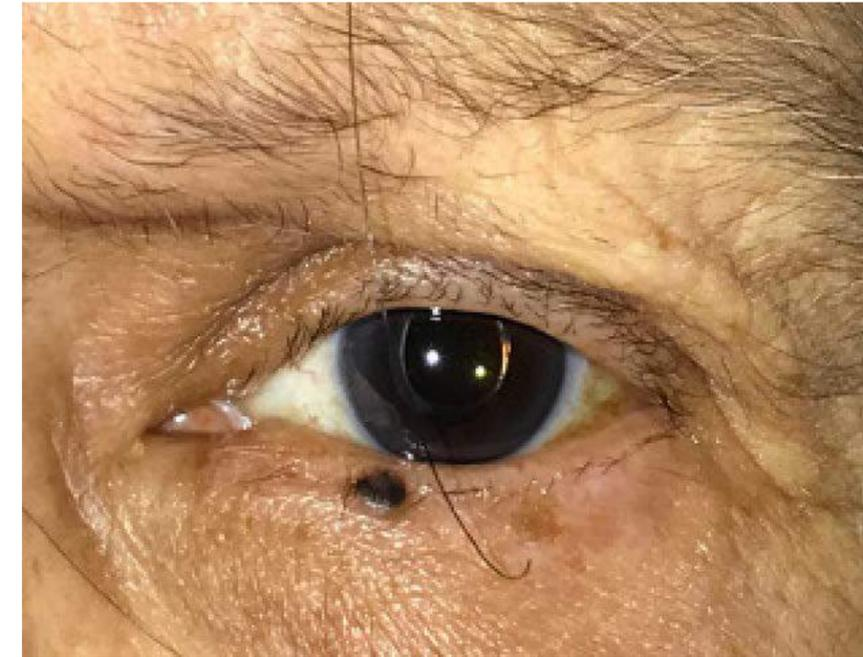

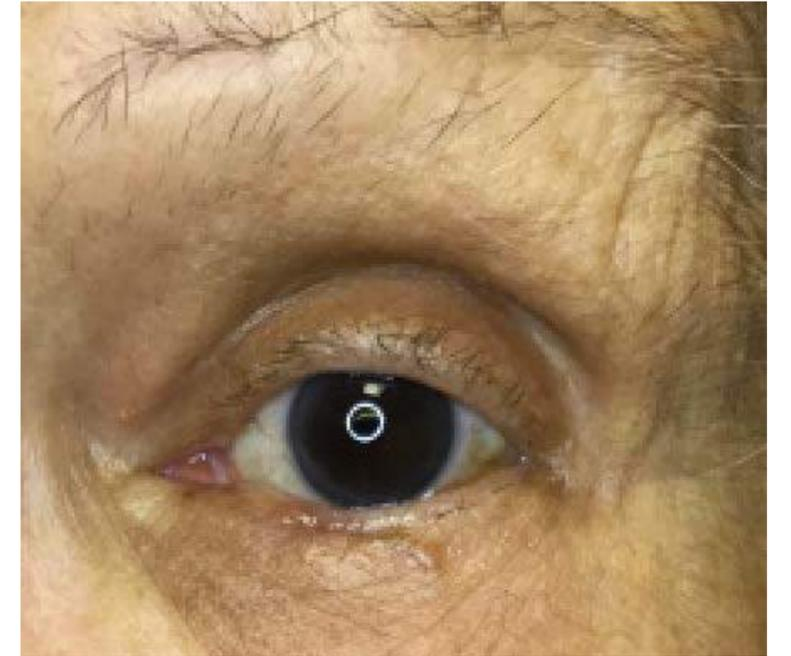

Before & After: Excisional Biopsy Left Lower  
Eyelid Melanoma with Flap Reconstruction



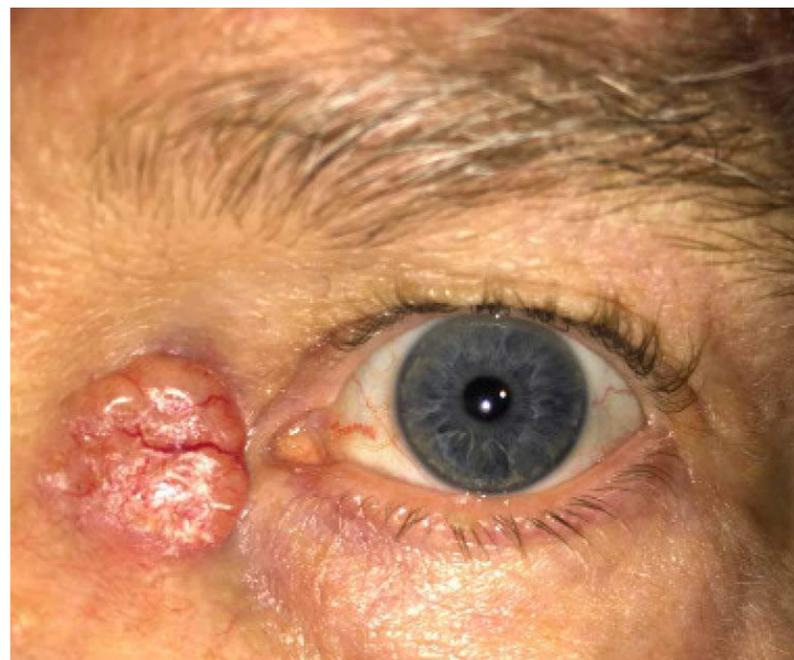

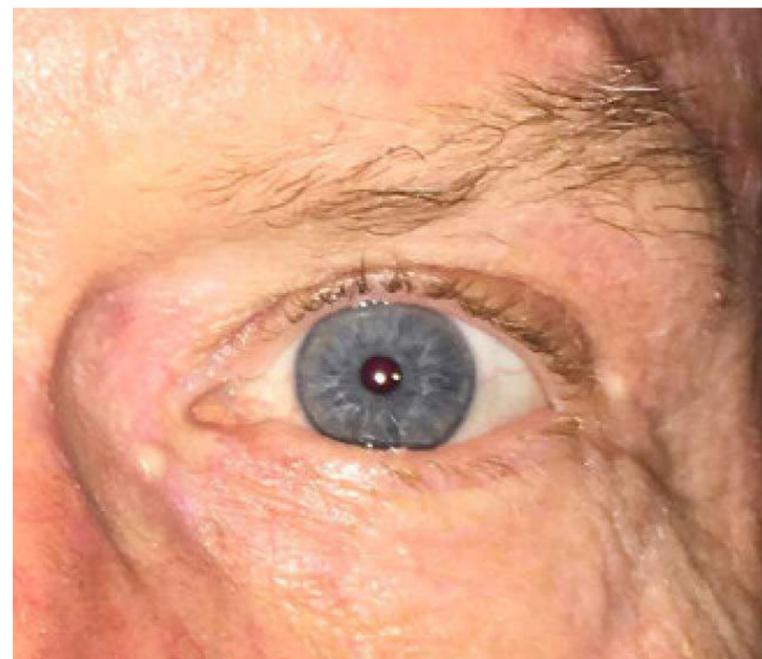

Before & After: Basal Cell Cancer  
Excision and Flap Reconstruction



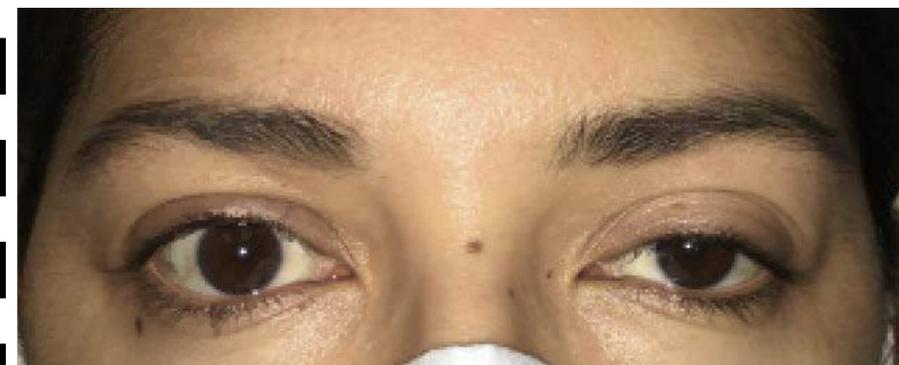

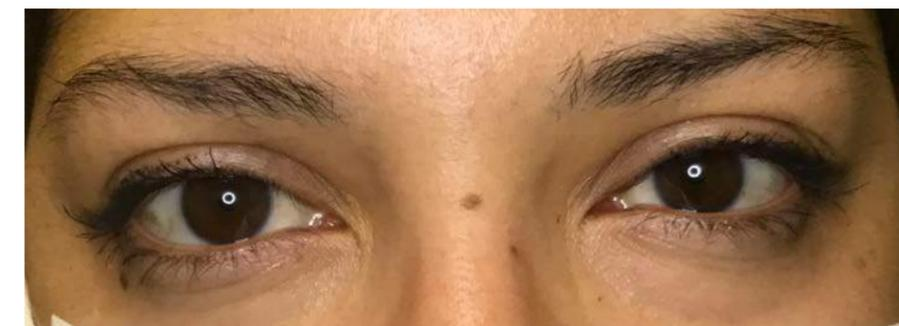

Before & After:  
Left Internal Ptosis Repair



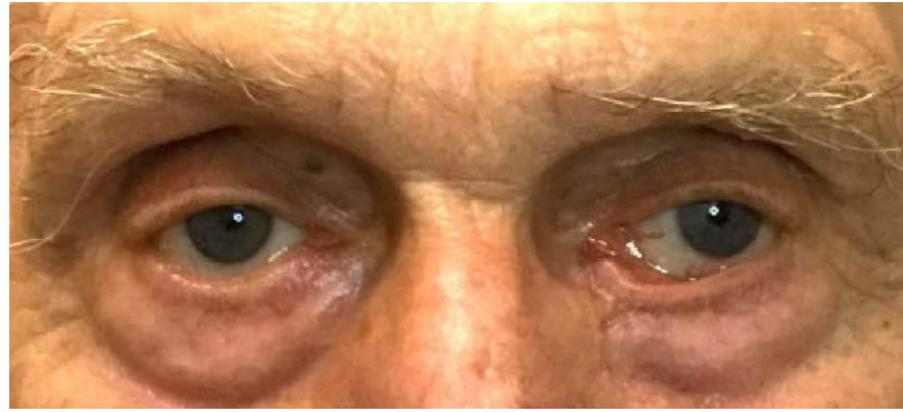

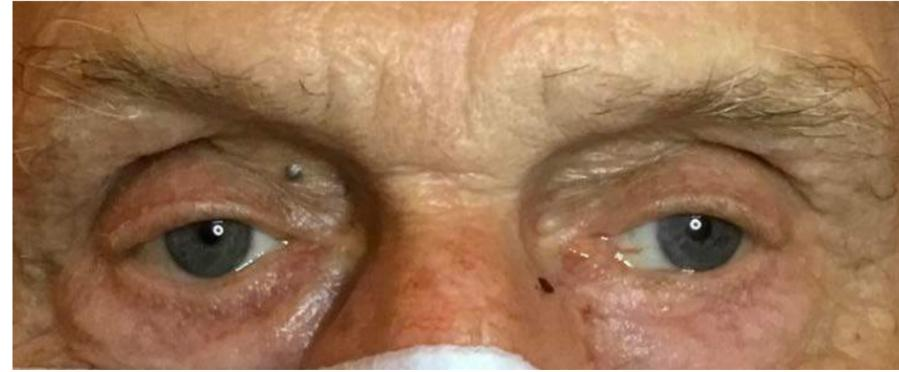

Before & After: Left Lower Eyelid Ectropion  
and Eyelid Retraction Repair



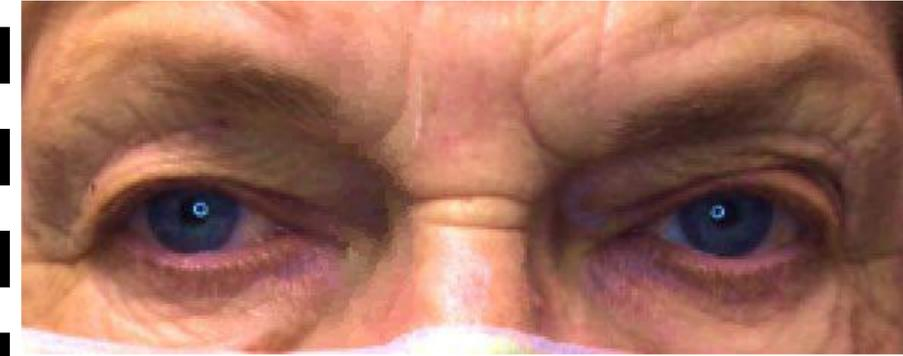

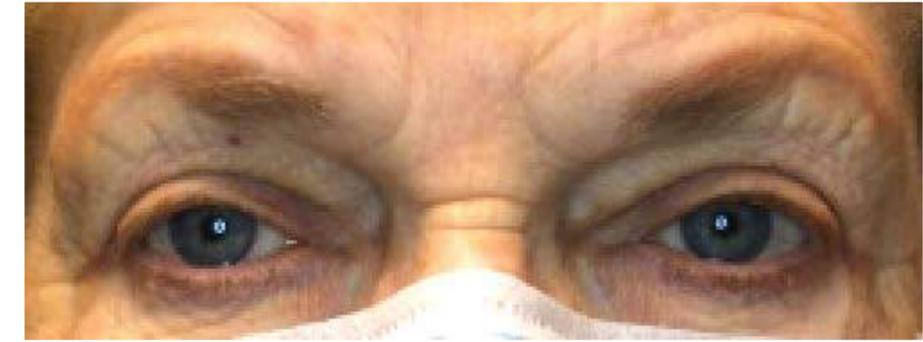

Before & After:  
Upper Lid Blepharoplasty



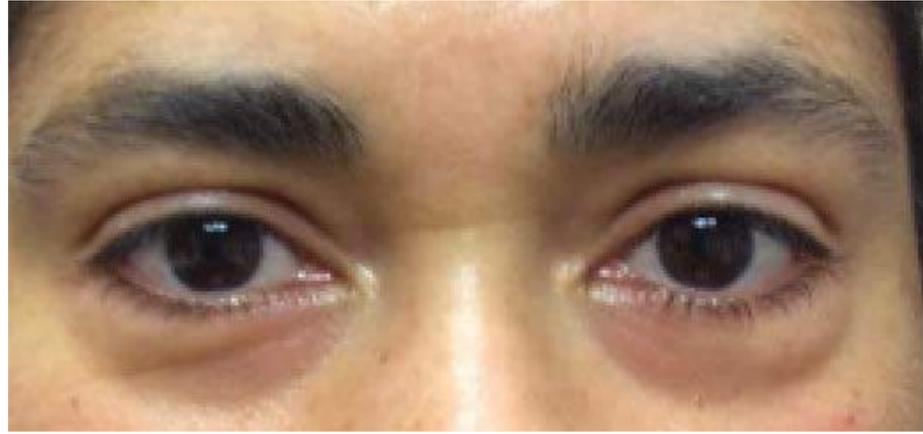

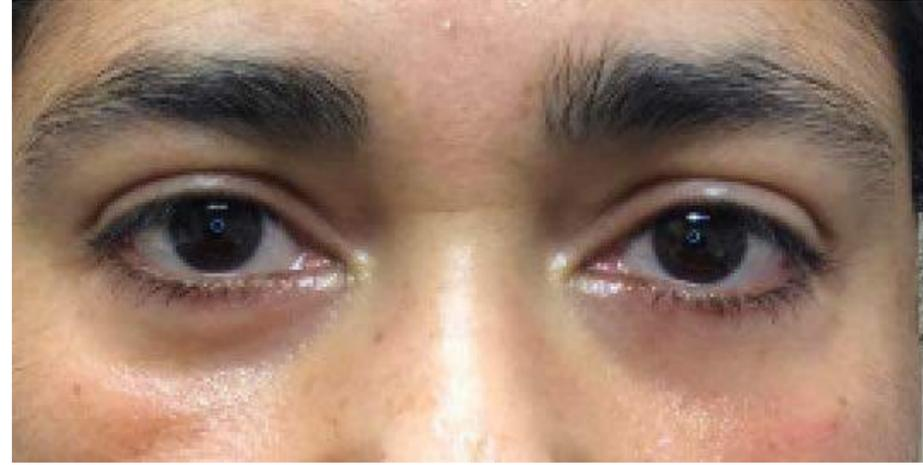

Before & After: Lower Lid Transconjunctival  
Blepharoplasty (cosmetic self pay)



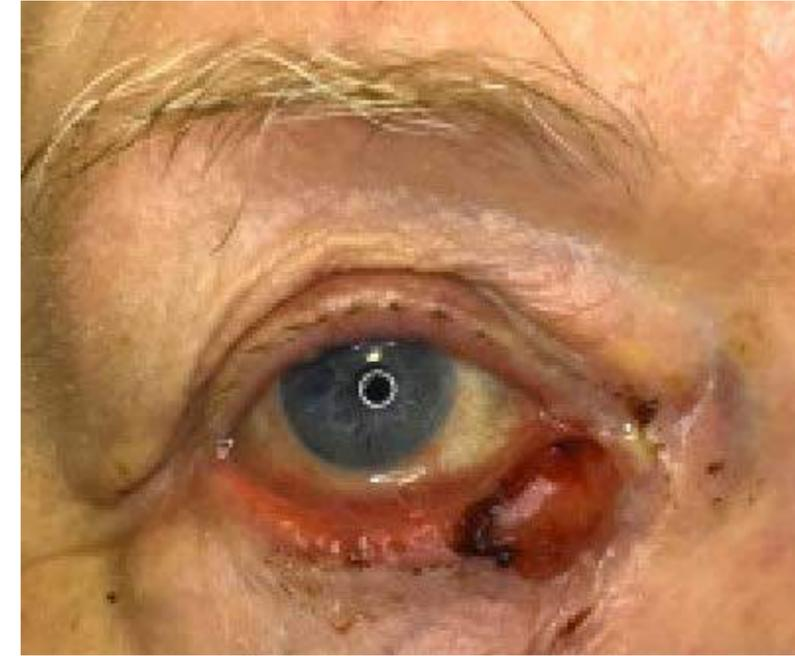

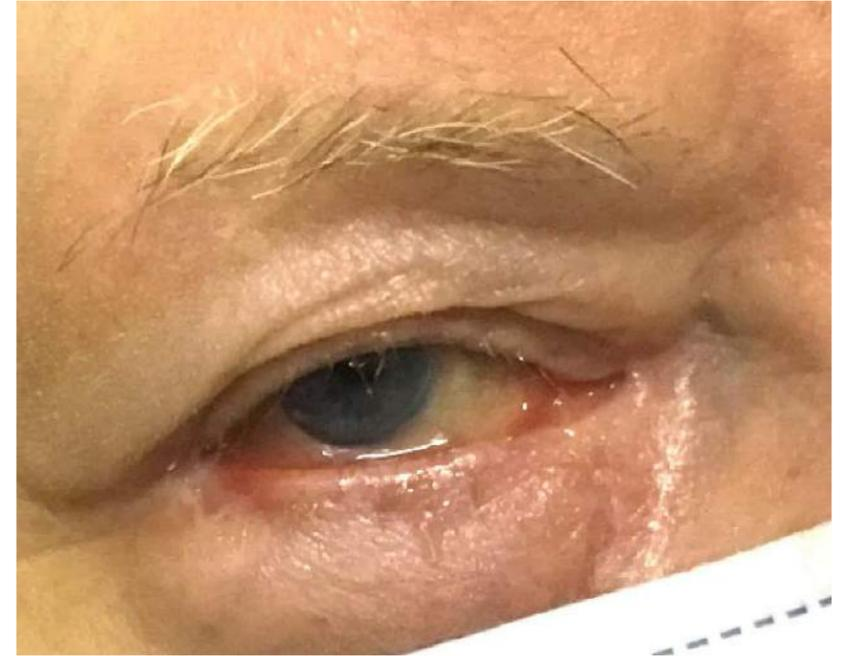

Before & After: Eyelid Cancer Resection  
and Reconstruction of Lower Lid  
(myasthenia gravis » upper eyelid drooping)



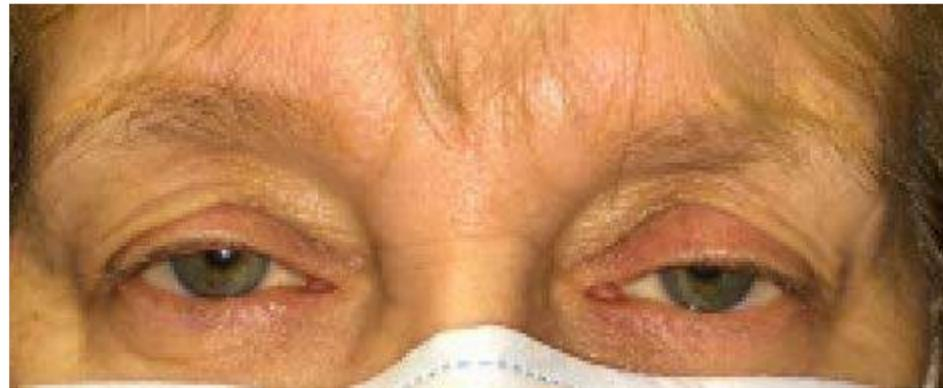

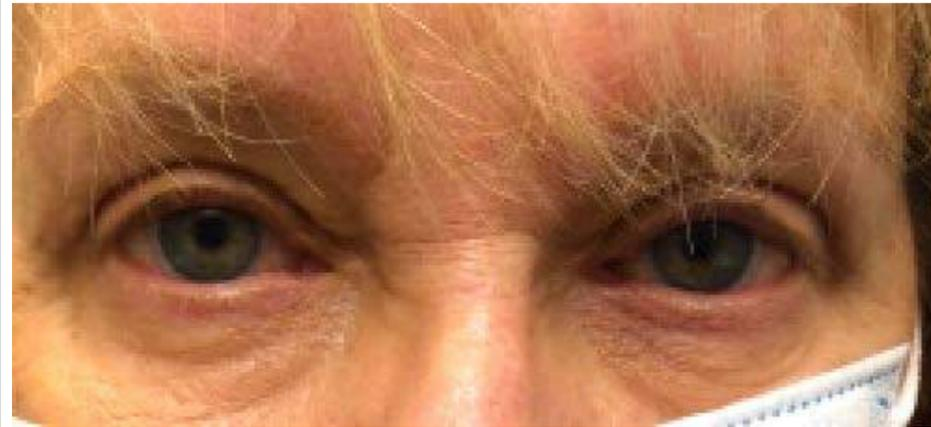

Before & After: Internal Ptosis Repair and  
Blepharoplasty Upper Eyelid Skin Removal  
and Muscle Tightening



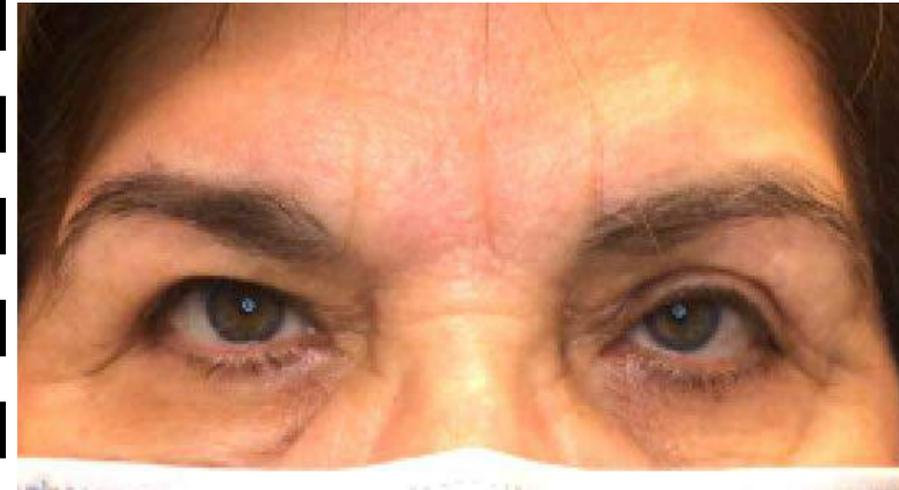

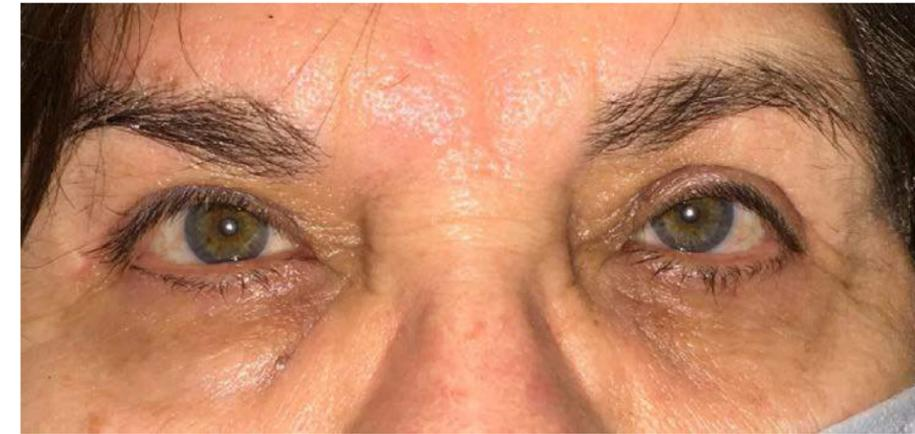

Before & After: Right Upper Eyelid  
Blepharoplasty (upper eyelid skin removal)



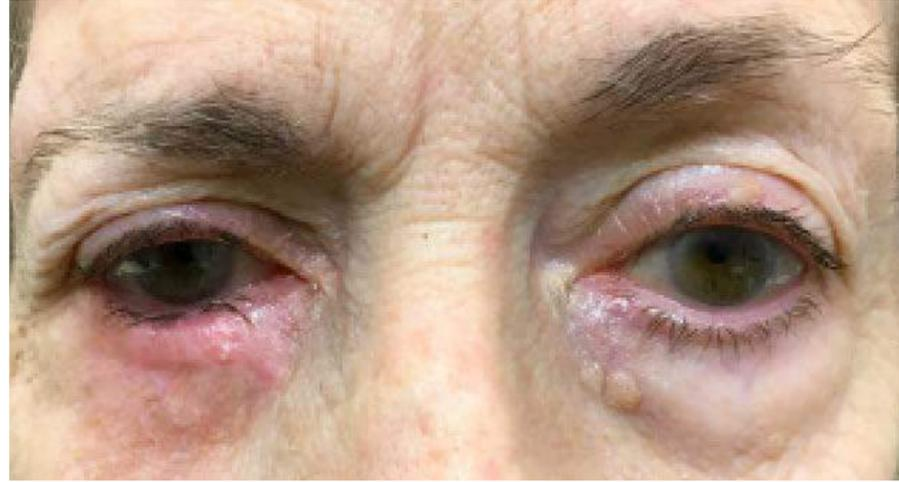

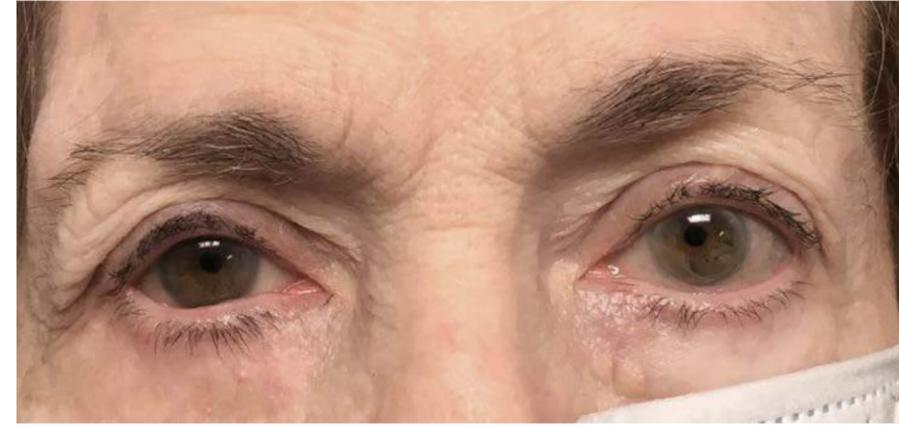

Before & After: Right Lower Eyelid Entropion  
Repair (correction of in-turning eyelids)



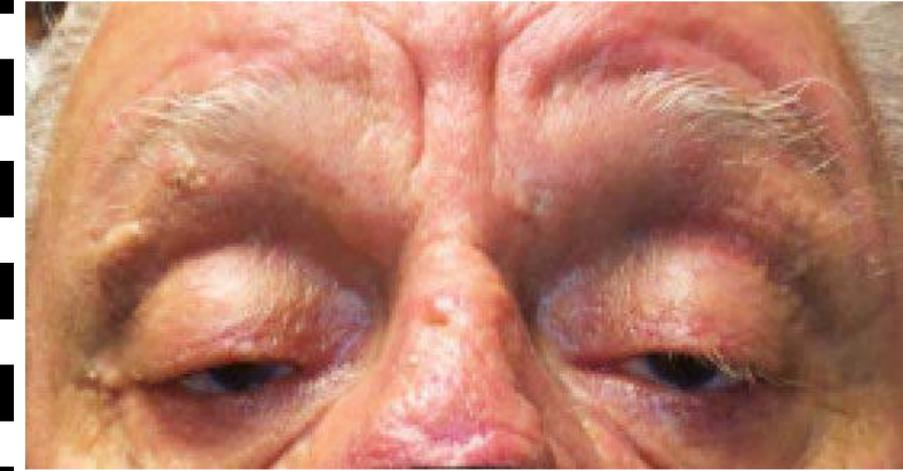

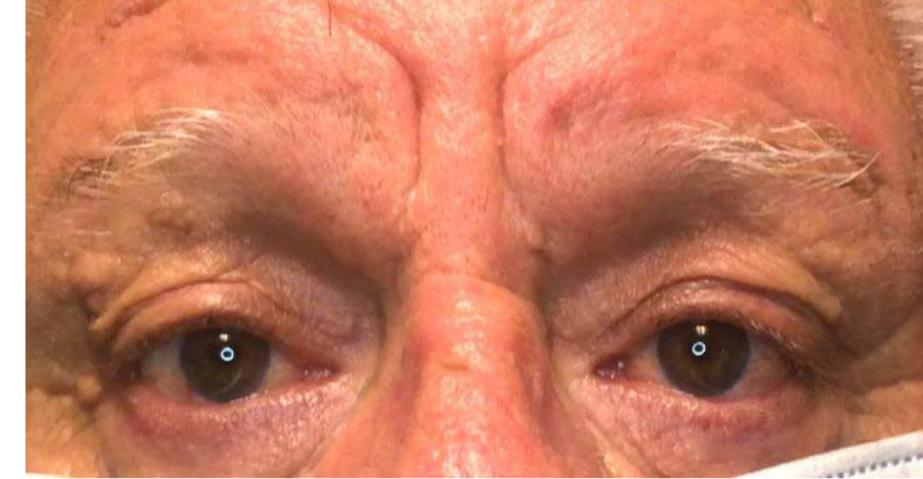

Before & After: Bilateral Eyelid Ptosis Repair  
(Internal Ptosis and Frontalis Sling) for  
Chronic Progressive Ophthalmoplegia (CPEO)

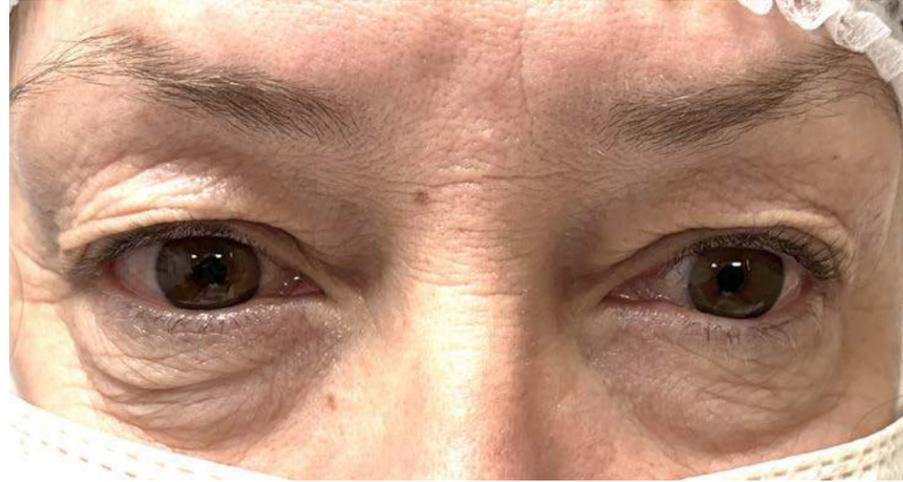

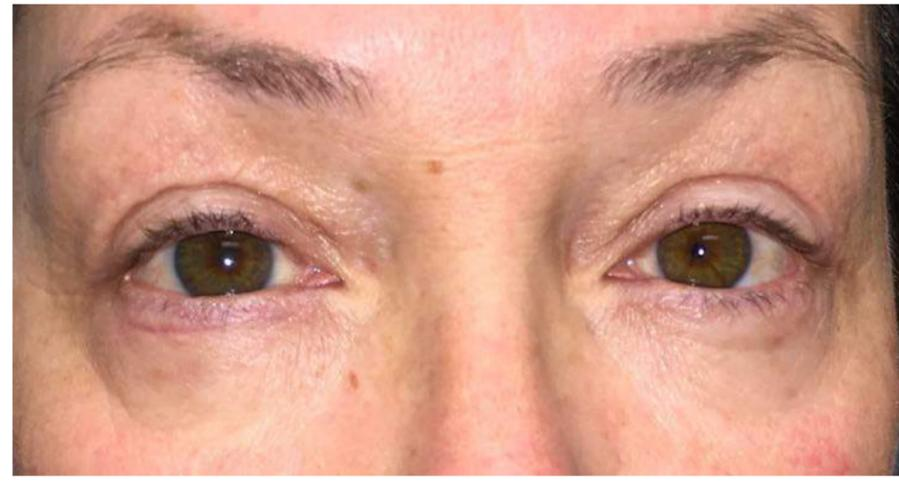

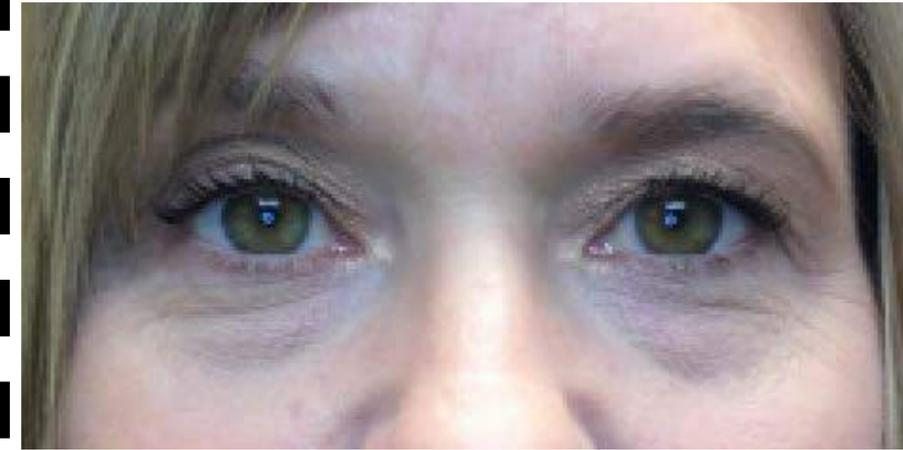

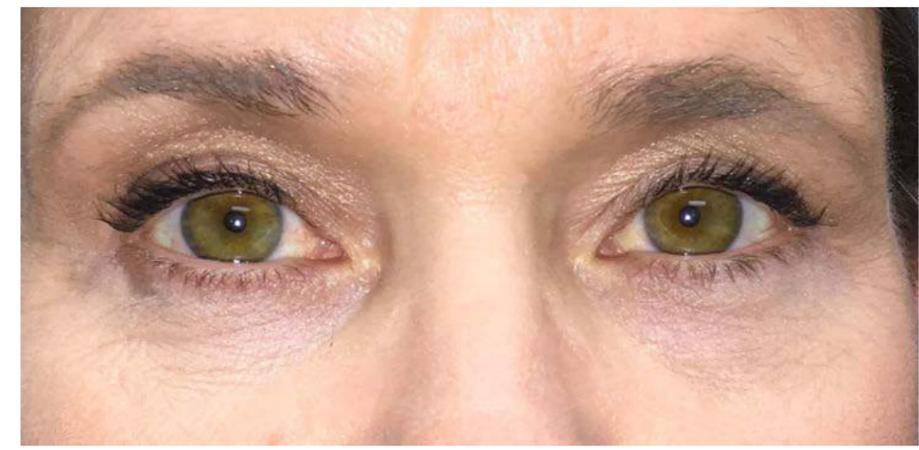

Before & After: Two weeks following  
Bilateral Upper and Lower Lid  
Blepharoplasty (cosmetic self pay)

Before & After: Bilateral Upper and Lower  
Lid Blepharoplasty (cosmetic self pay)



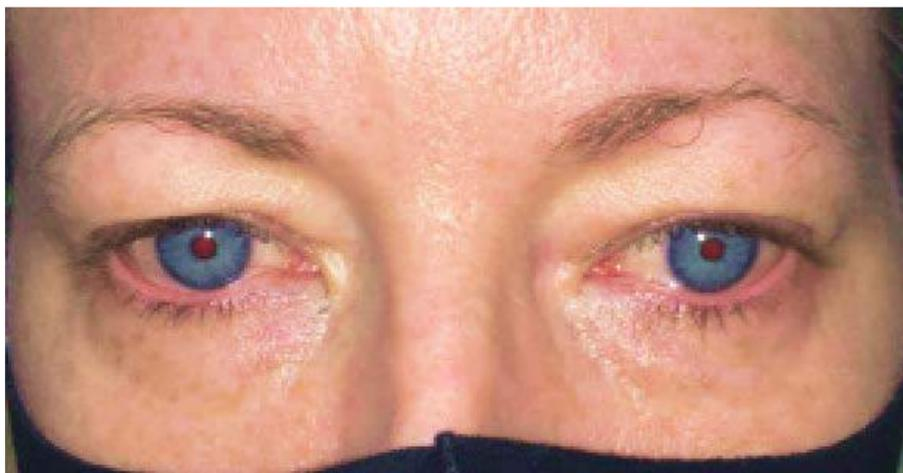

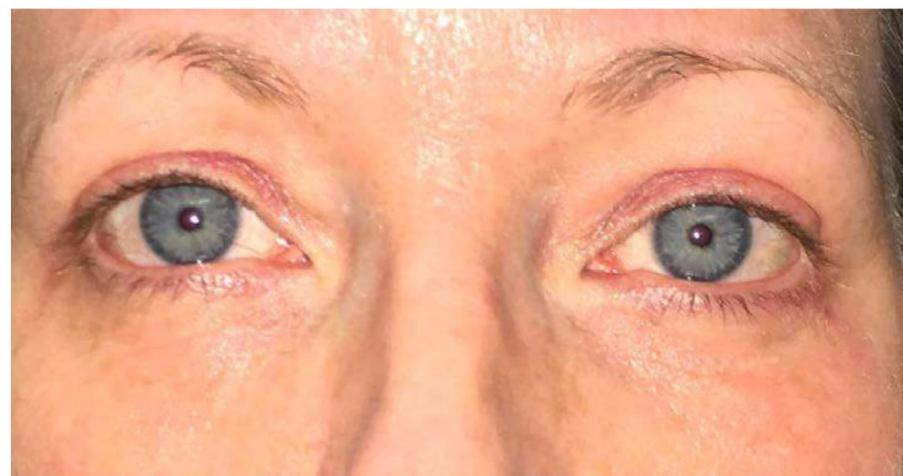

Before & Two Weeks After:  
Bilateral Upper Lid Blepharoplasty



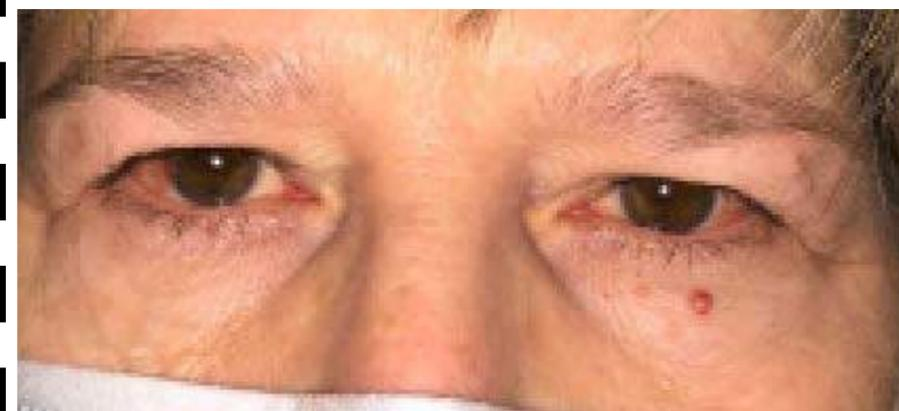

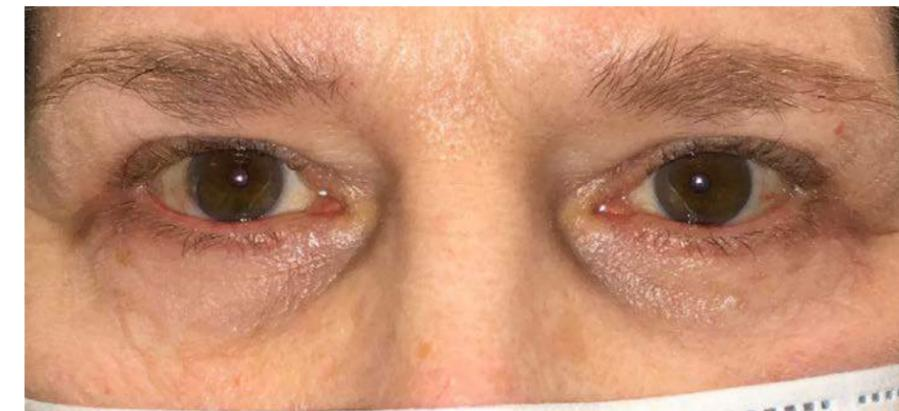

Before & After: Bilateral Upper Lid  
Blepharoplasty and Brow Lift



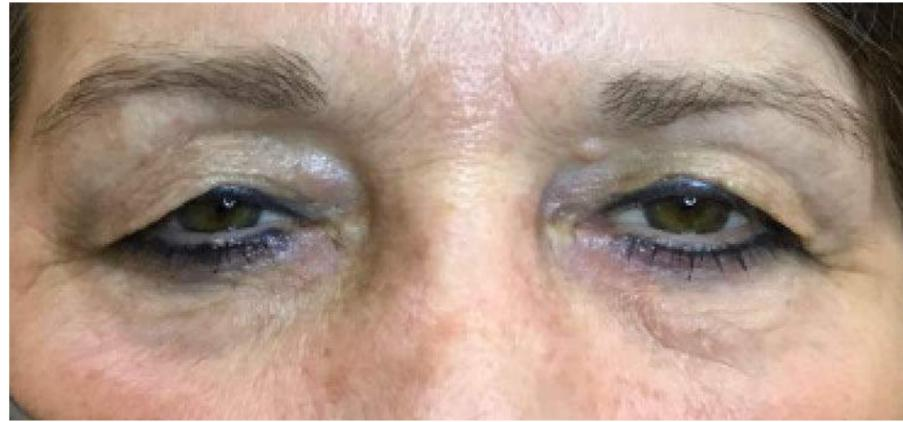

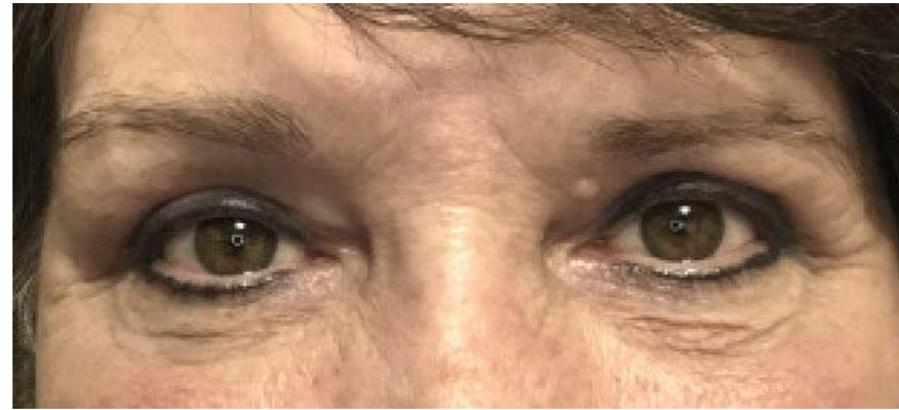

Before & After: Bilateral Upper Lid  
Blepharoplasty and Brow Lift



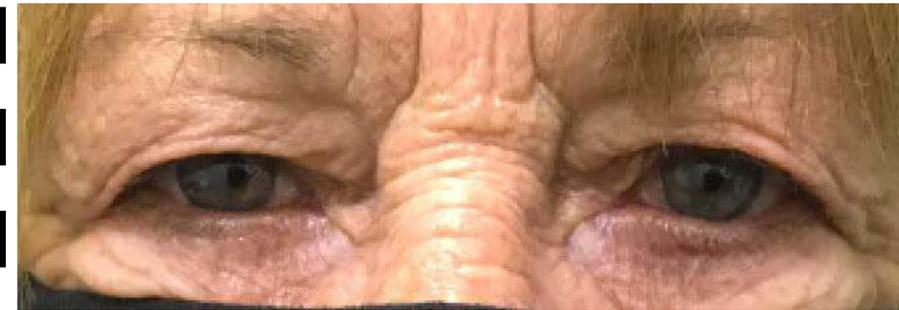

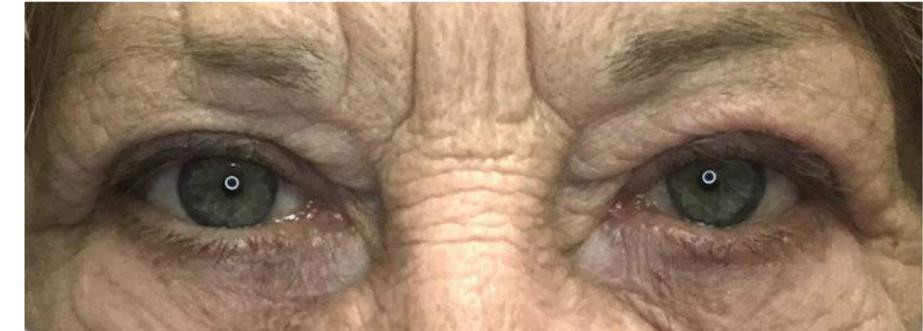

Before & After:  
Bilateral Upper Lid Blepharoplasty



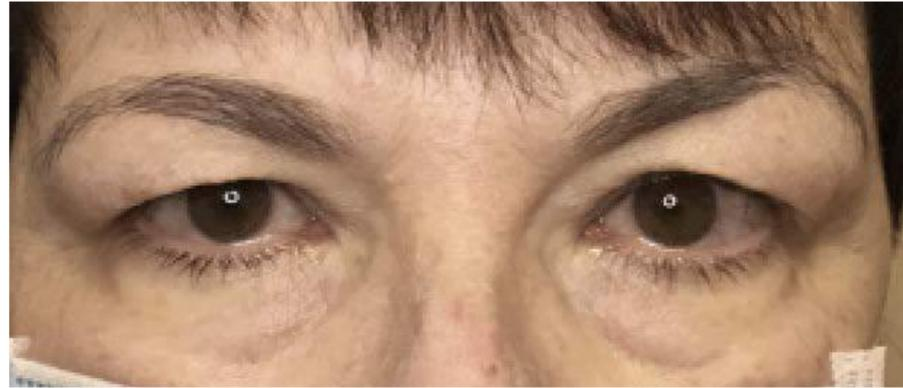

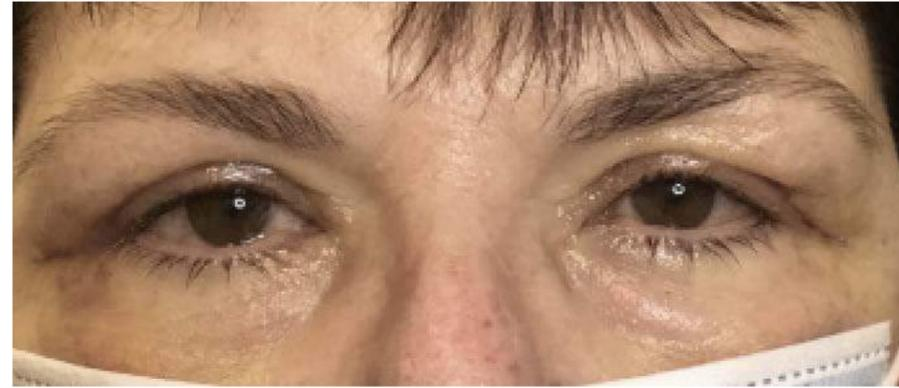

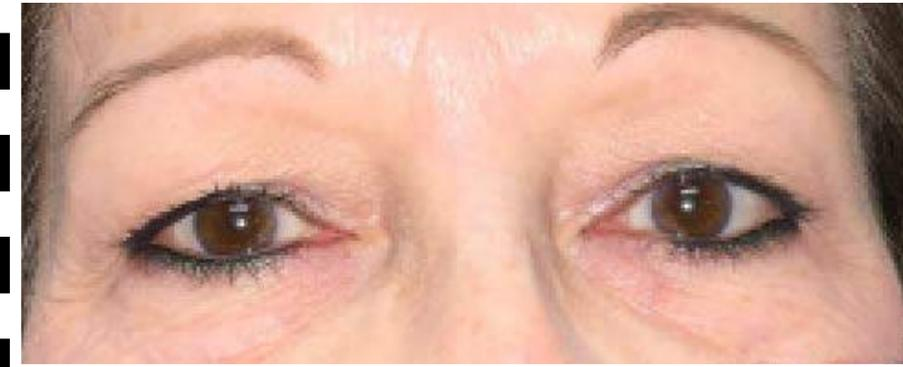

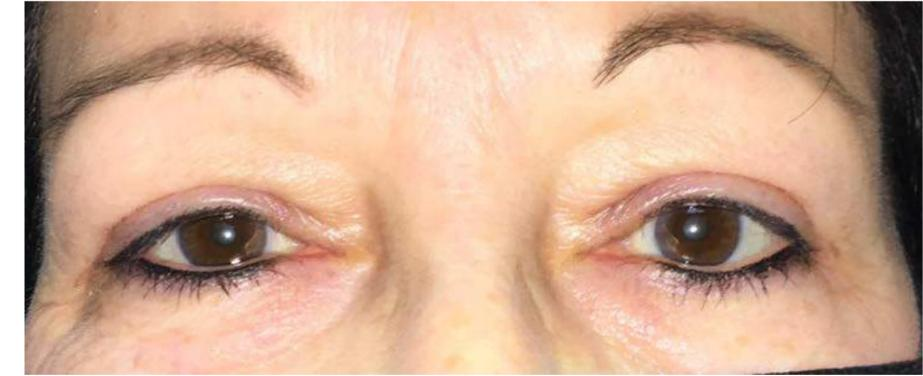

Before & After: Post-Op Day 7  
Bilateral Upper Lid Blepharoplasty

Before & After: Post-Op Day 7  
Bilateral Upper Lid Blepharoplasty



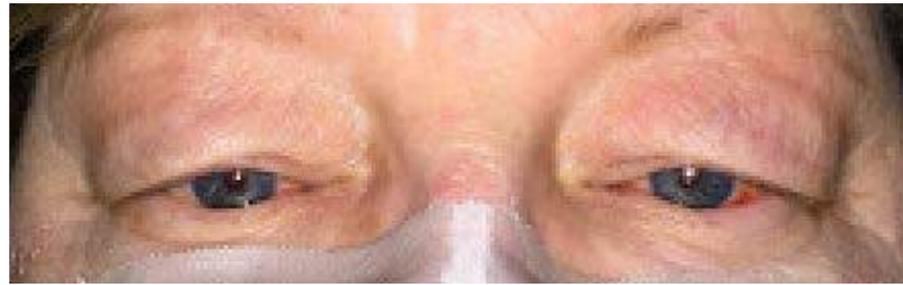

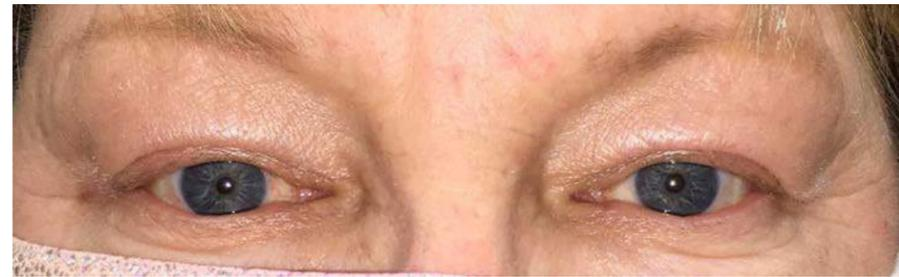

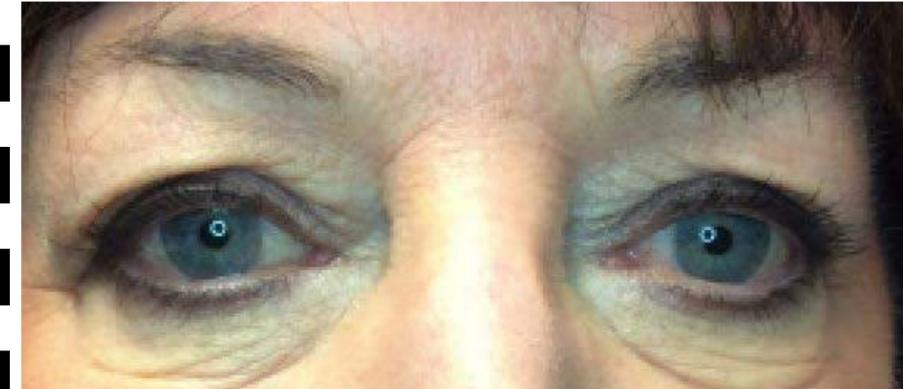

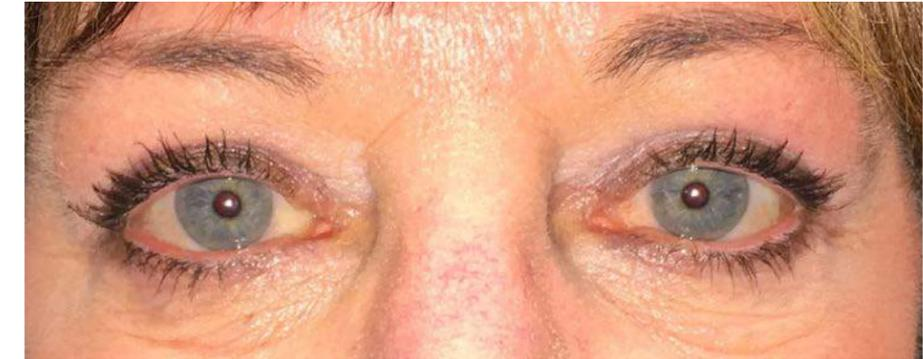

Before & One Month After:  
Bilateral Upper Lid Blepharoplasty

Before & Three Months After:  
Upper Lid Blepharoplasty and Resurfacing  
of Lower Eyelids



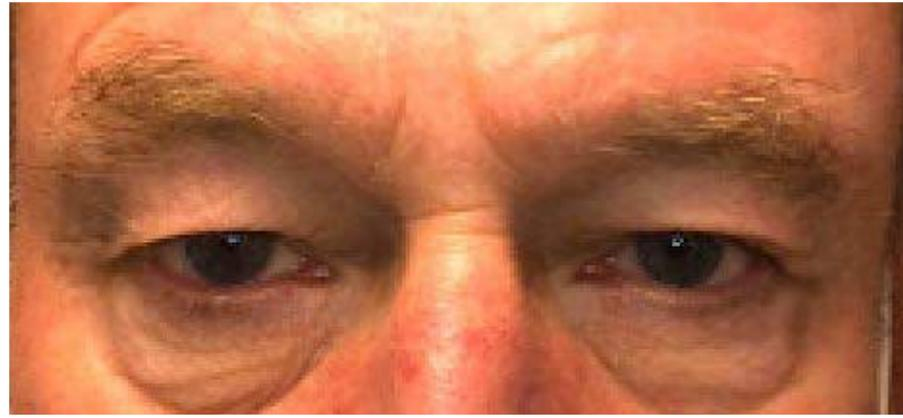

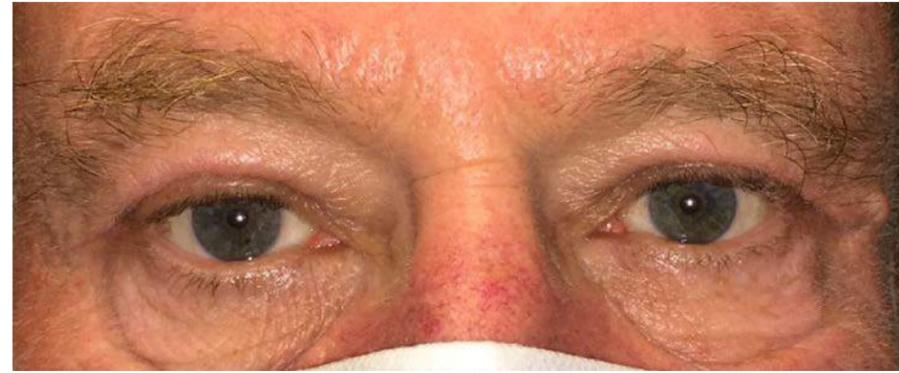

Before & One Month After:  
Bilateral Upper Lid Blepharoplasty



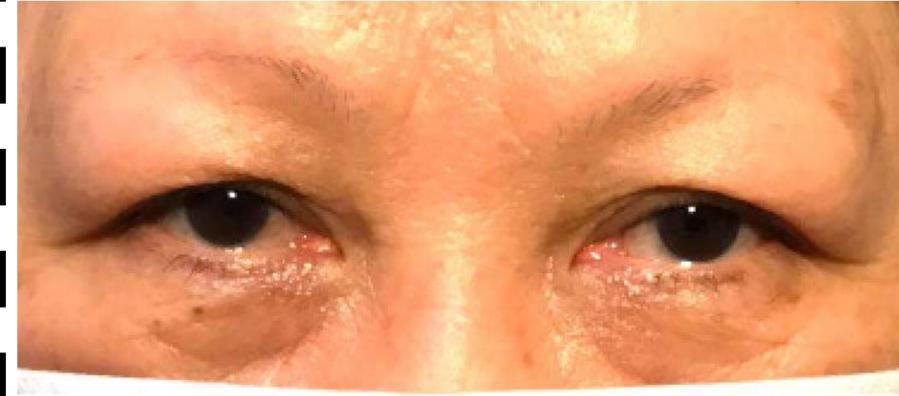

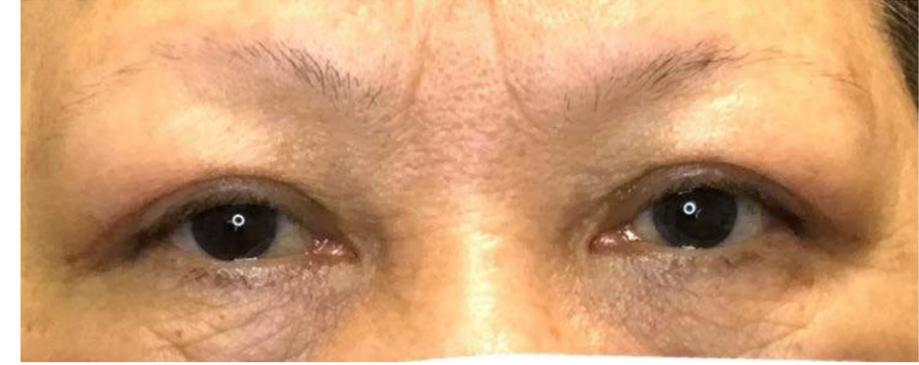

Before & One Month After:  
Upper Lid Blepharoplasty



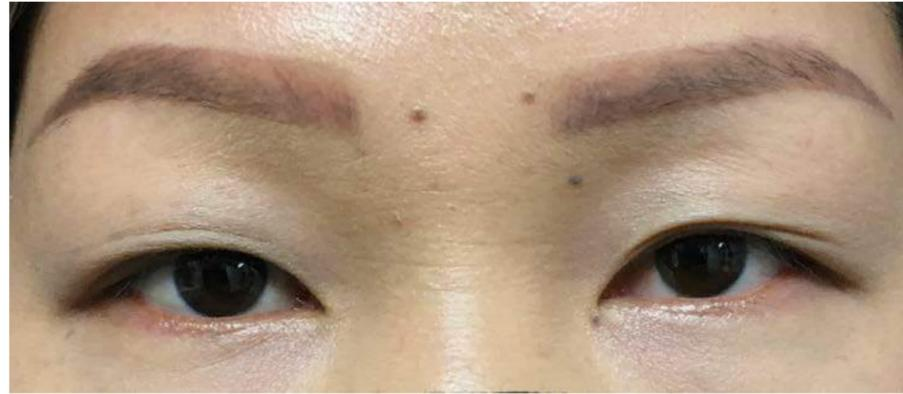

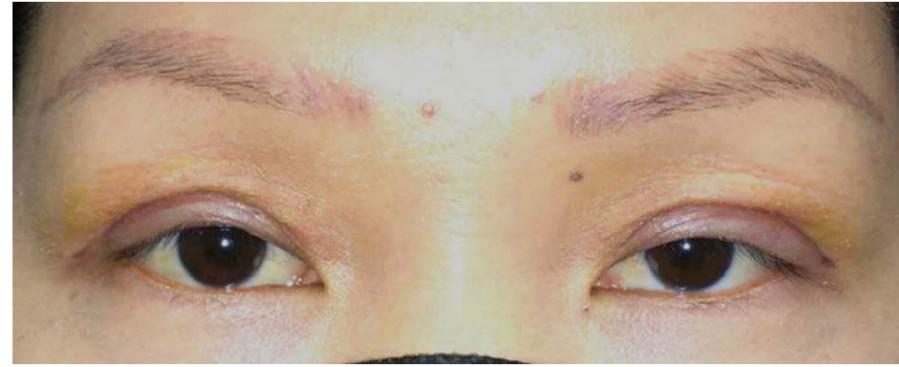

Before & One Week After:  
Double Eyelid Surgery



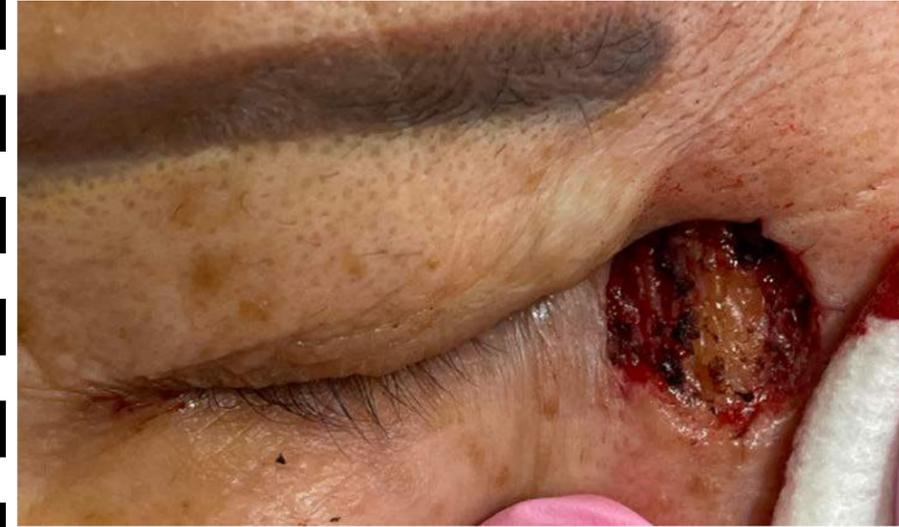

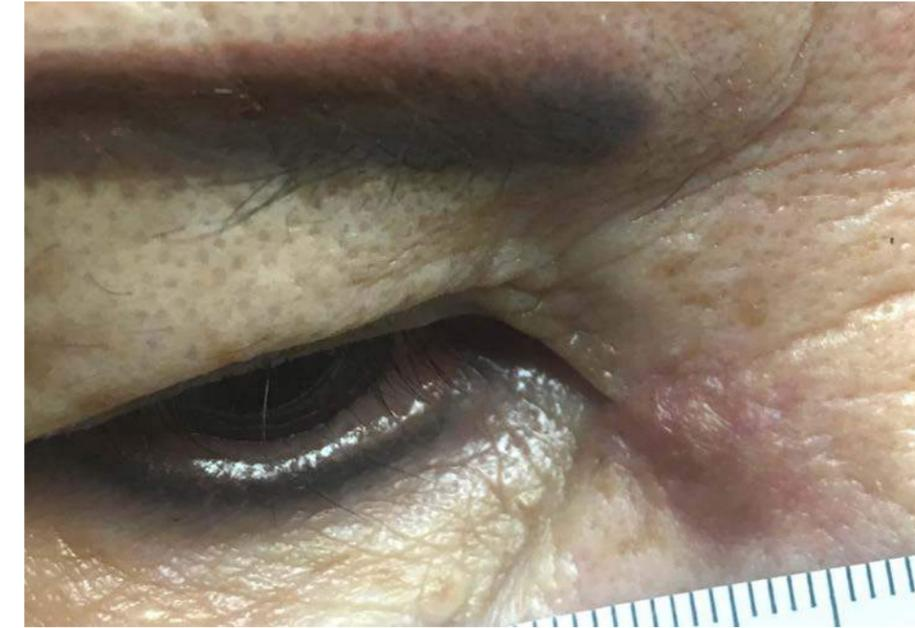

Before & One Month After:  
Post-MOHS Reconstruction for Skin Cancer



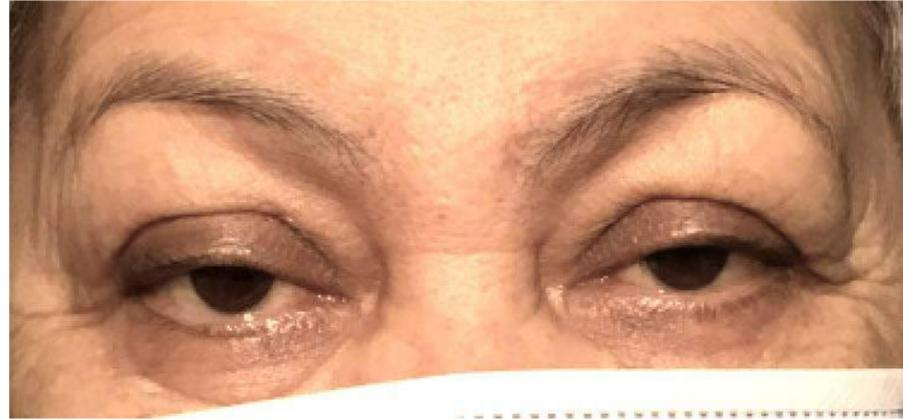

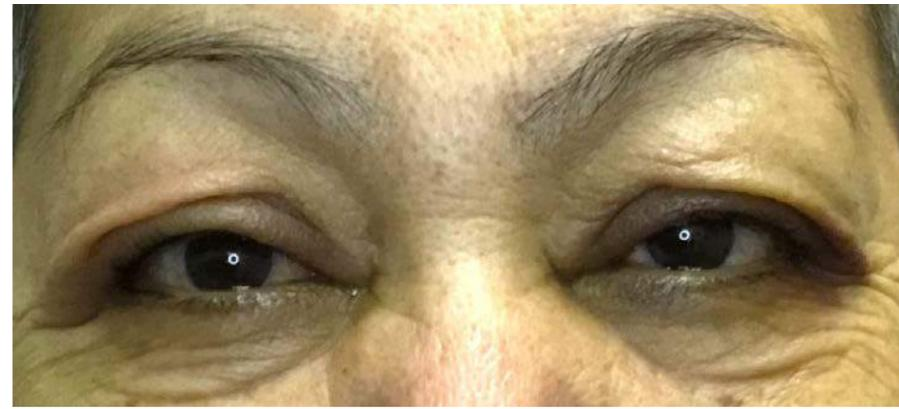

Before & One Month After: Bilateral Internal  
Ptosis Repair for Weakened Eyelid Muscle  
(No Skin Removal)



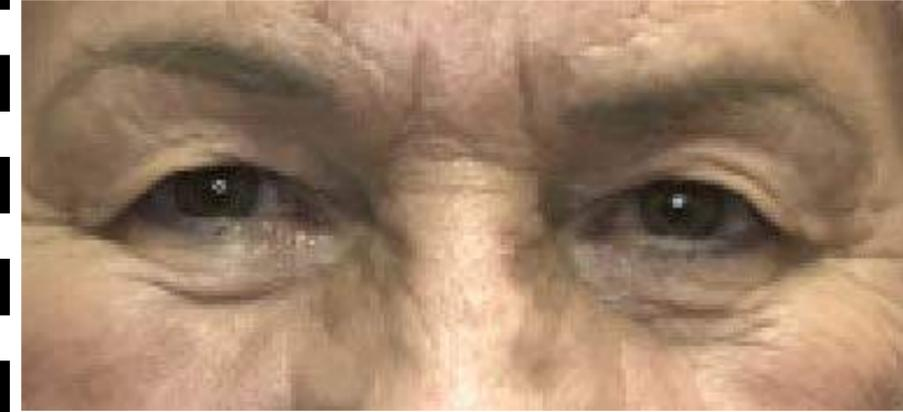

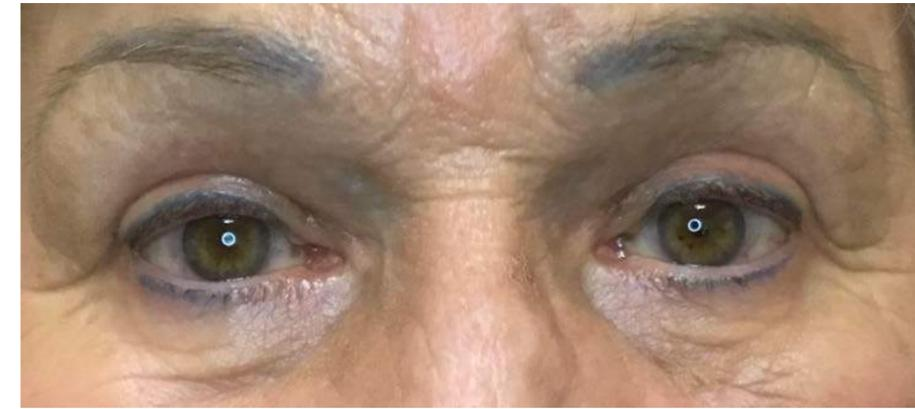

Before & Three Months After:  
Upper Lid Blepharoplasty and Brow Lift



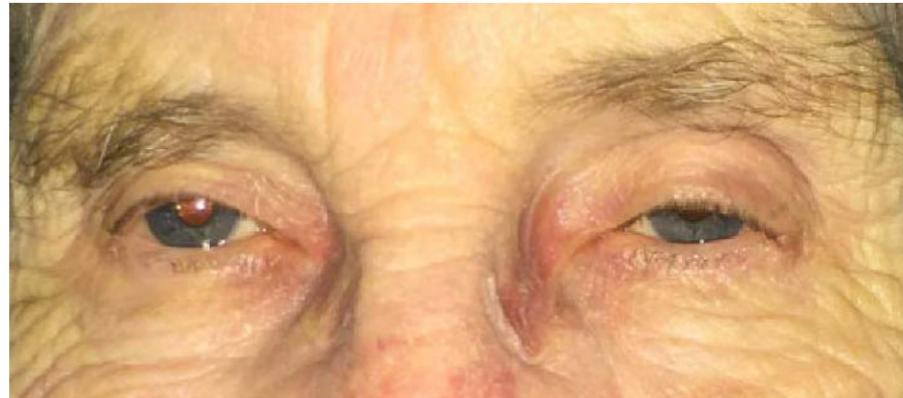

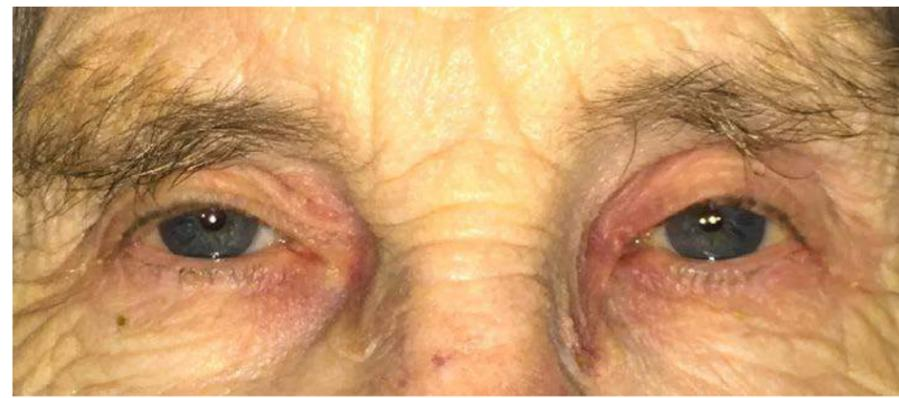

Before & Three Months After:  
Internal Ptosis Repair for Drooping Eyelids  
Due to Myasthenia Gravis



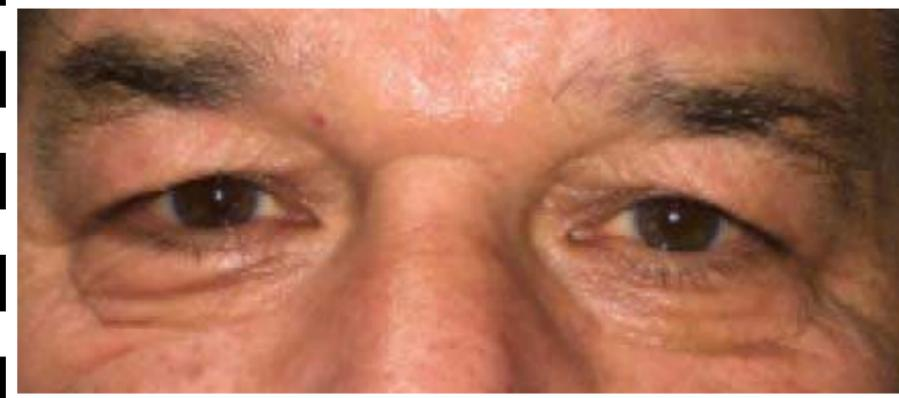

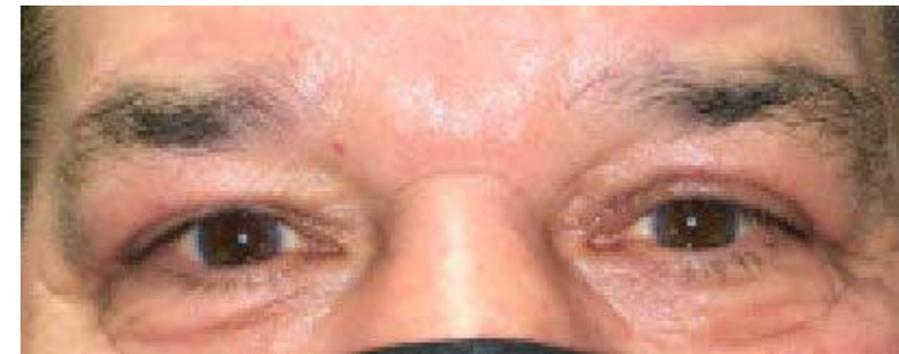

Before & Three Months After:  
Upper Lid Blepharoplasty and Brow Lift

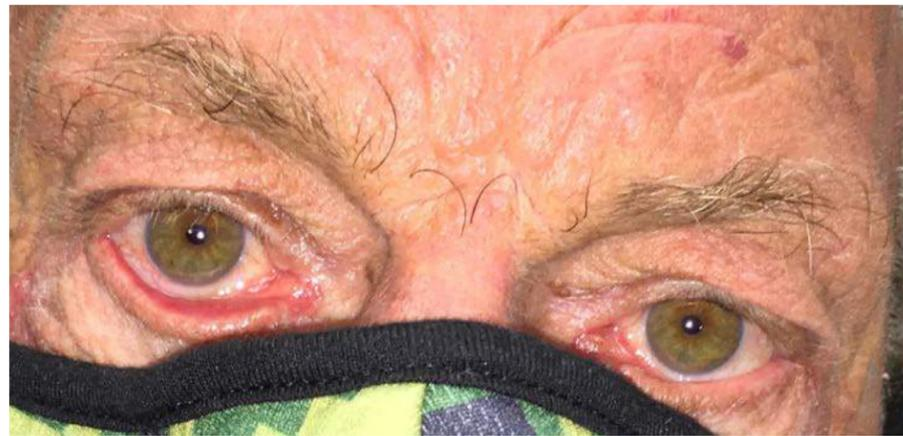

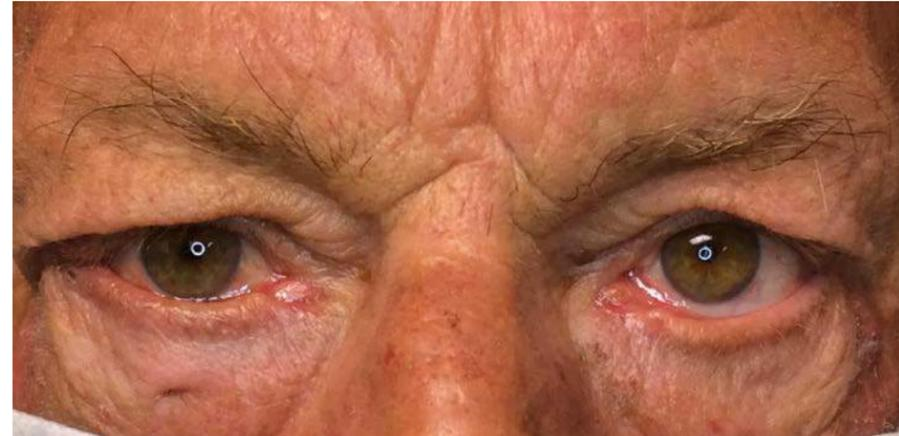

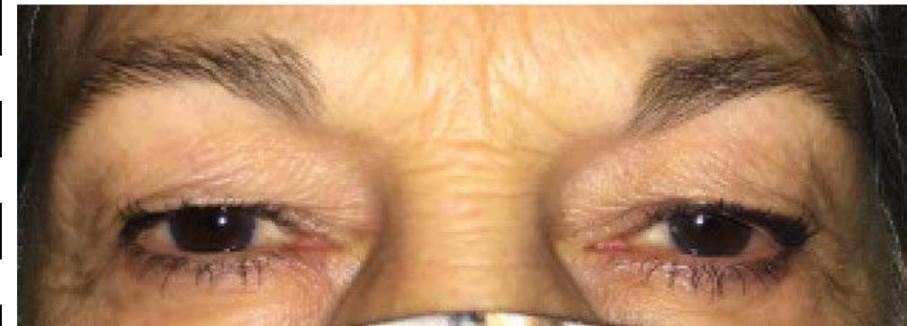

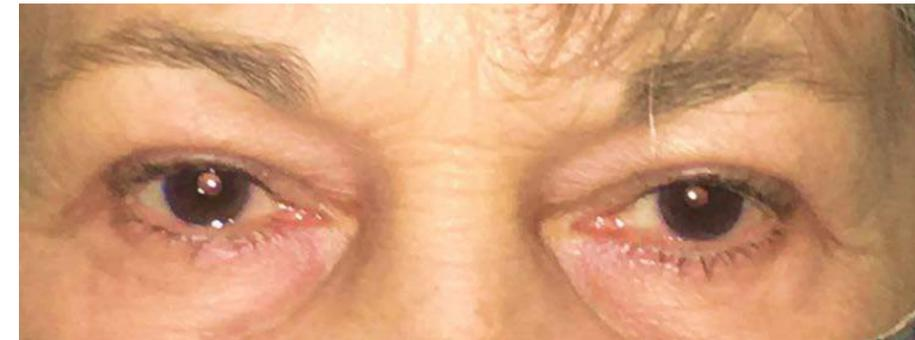

Before & Two Weeks After:

Right Lower Lid Ectropion Repair,  
Left Lower Eyelid Surgery Planned in Future

Before & One Month After:

Upper Lid Blepharoplasty



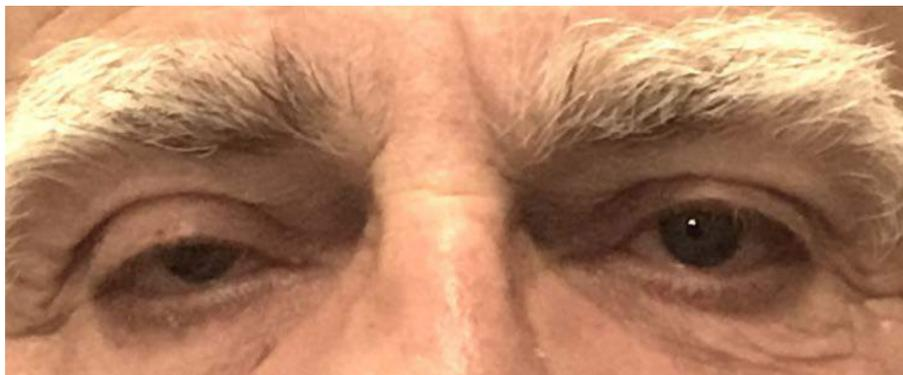

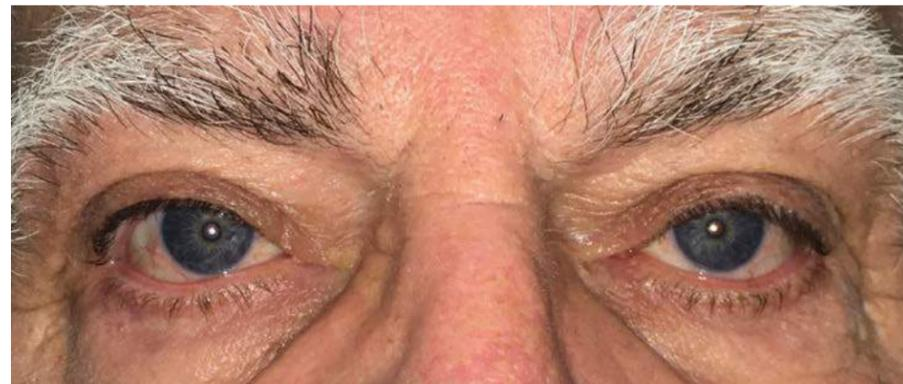

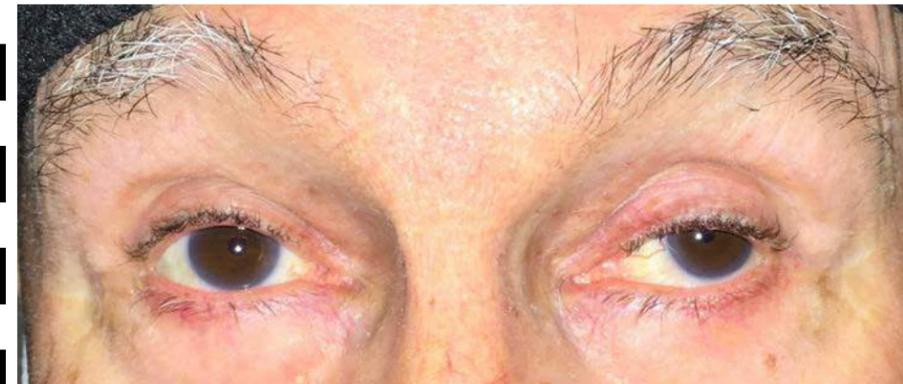

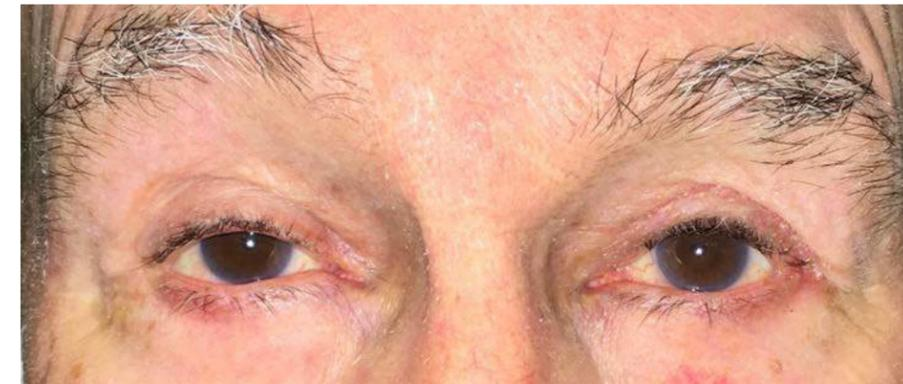

Before & One Month After:

Right Upper Eyelid Repair (Third Nerve Palsy)

Before & Two Months After:

Left External Ptosis Repair (Myasthenia Gravis)



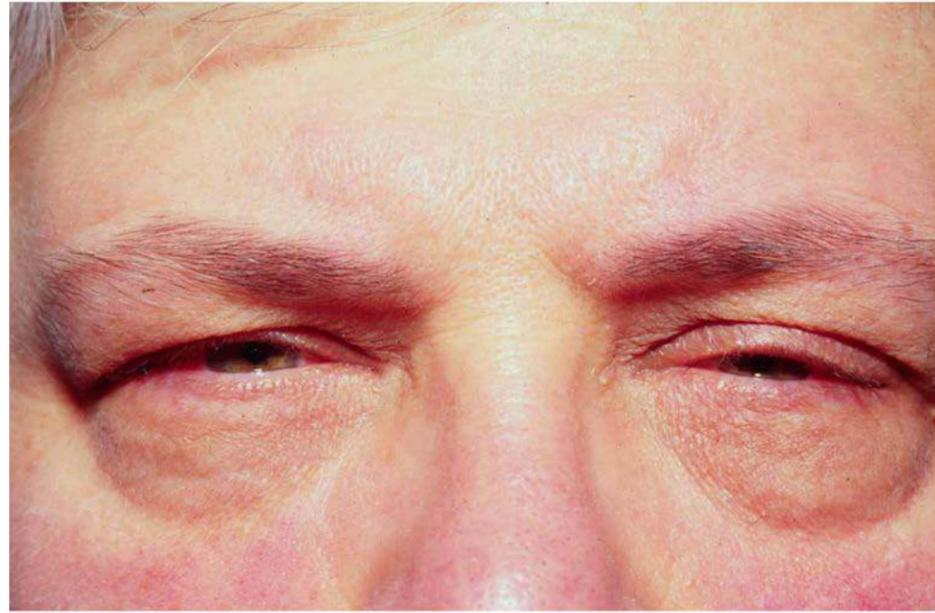

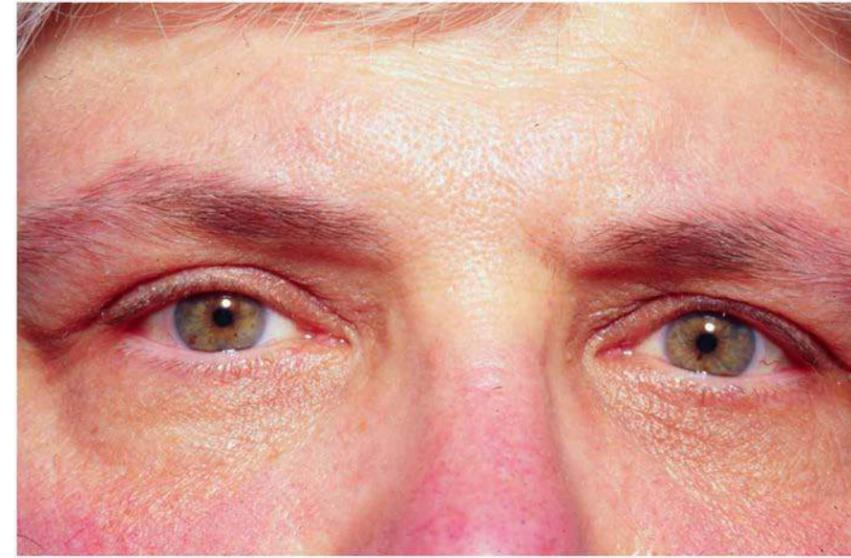

Before & Two Months After: Left External  
Ptosis Repair, Internal Brow Lift and  
Blepharoplasty (Myasthenia Gravis)



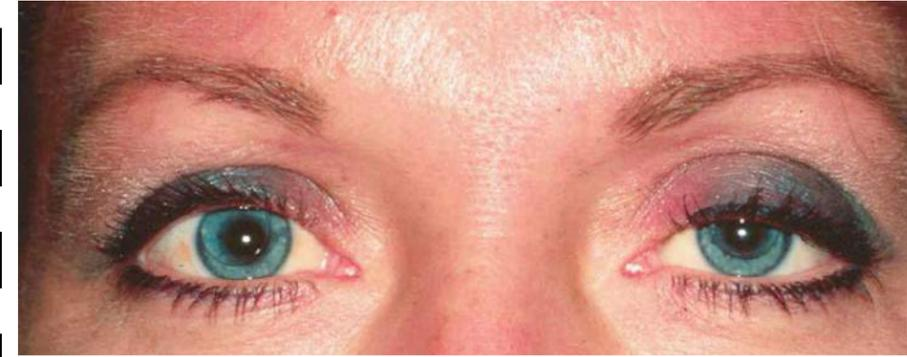

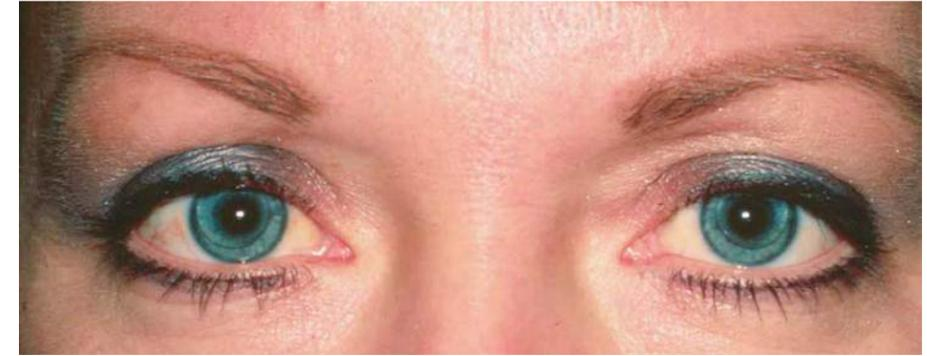

Before & After:  
Left External Levator Tuck



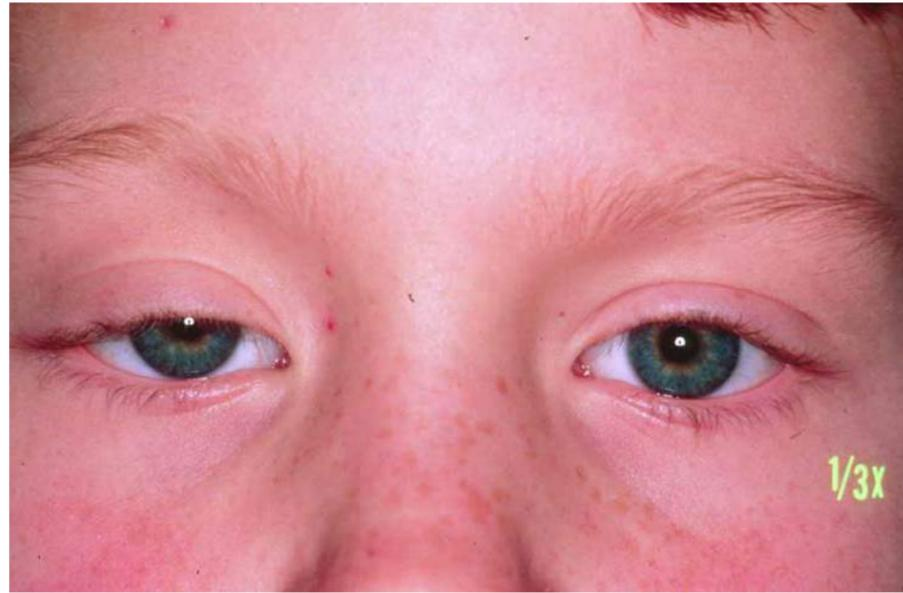

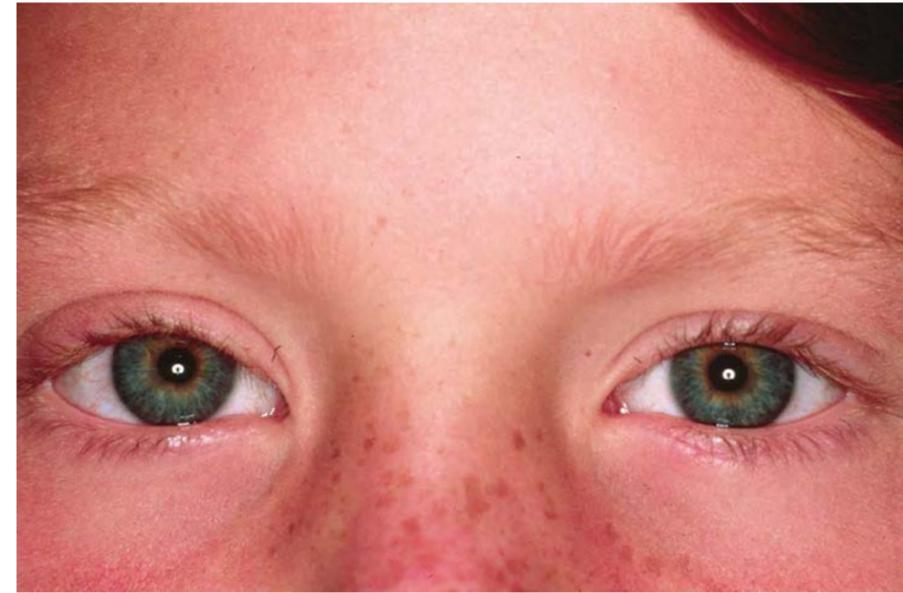

Before & After:

Unilateral Frontalis Sling For Congenital Ptosis



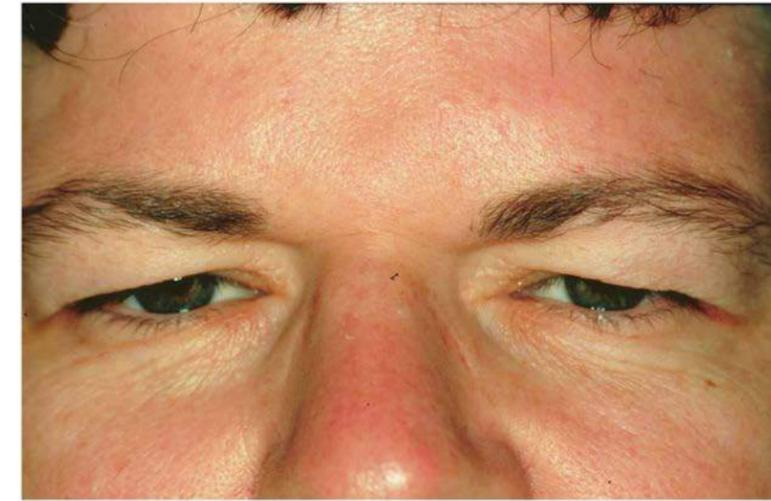

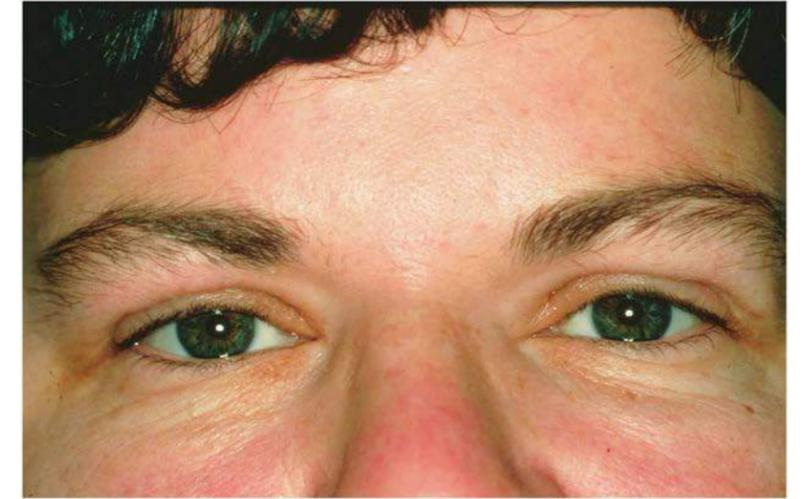

Before & After:

Upper Lid Blepharoplasty and Brow Lift



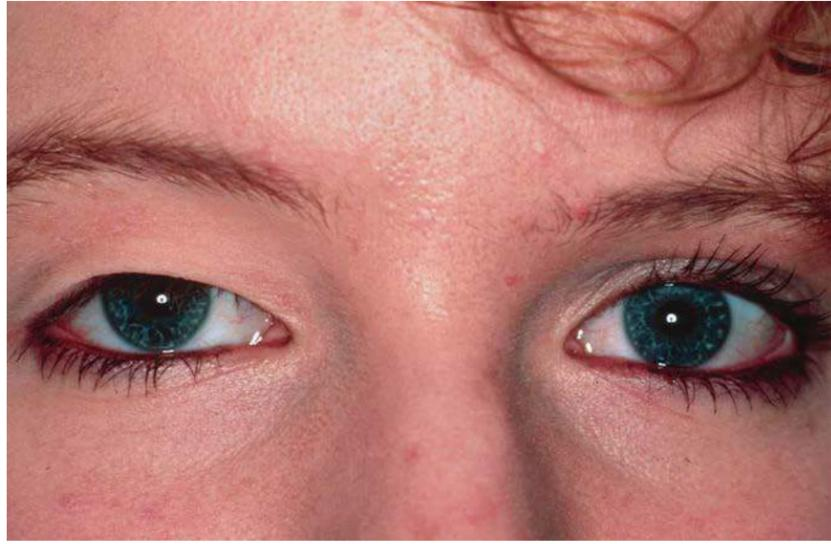

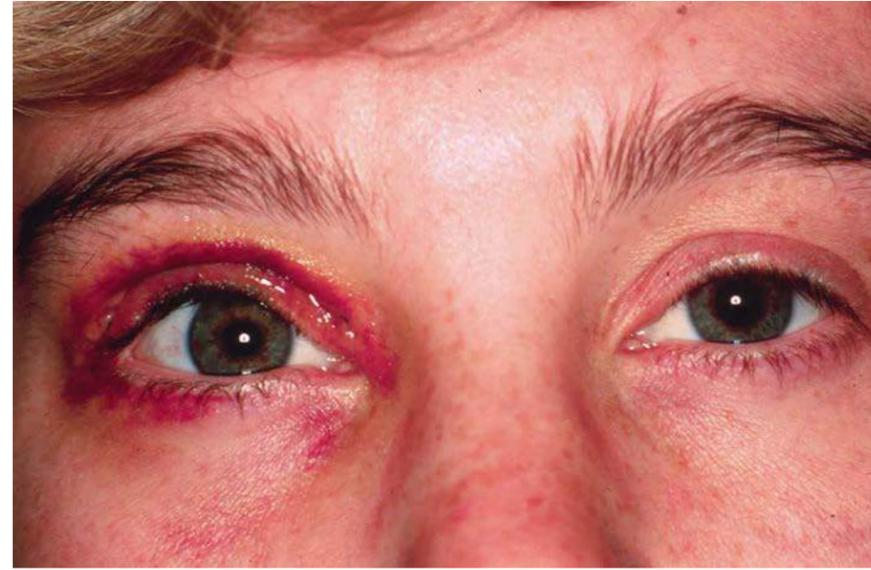

Before & One Week After:  
External Ptosis Repair for Congenital Ptosis



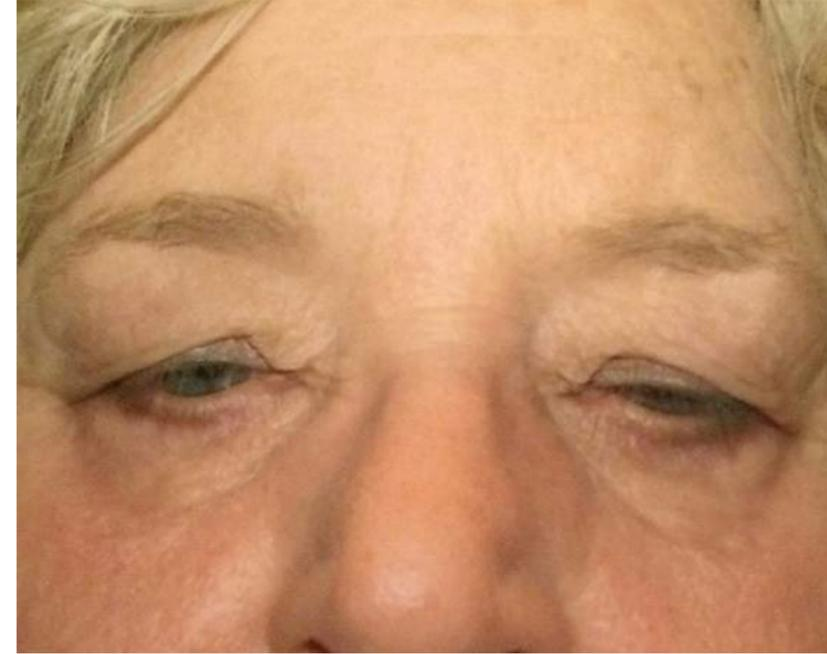

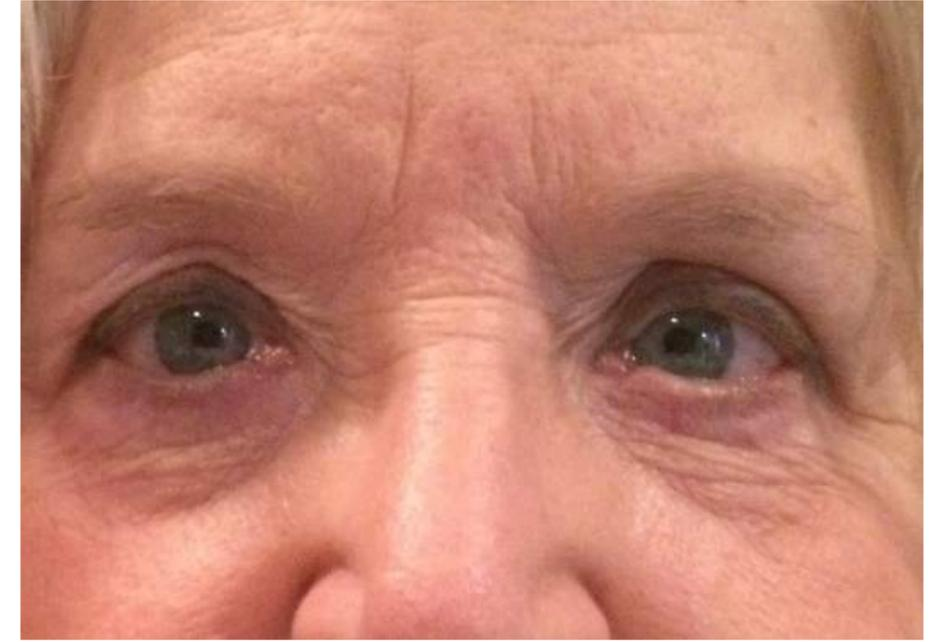

Before & After:  
Upper Eyelid Blepharoplasty



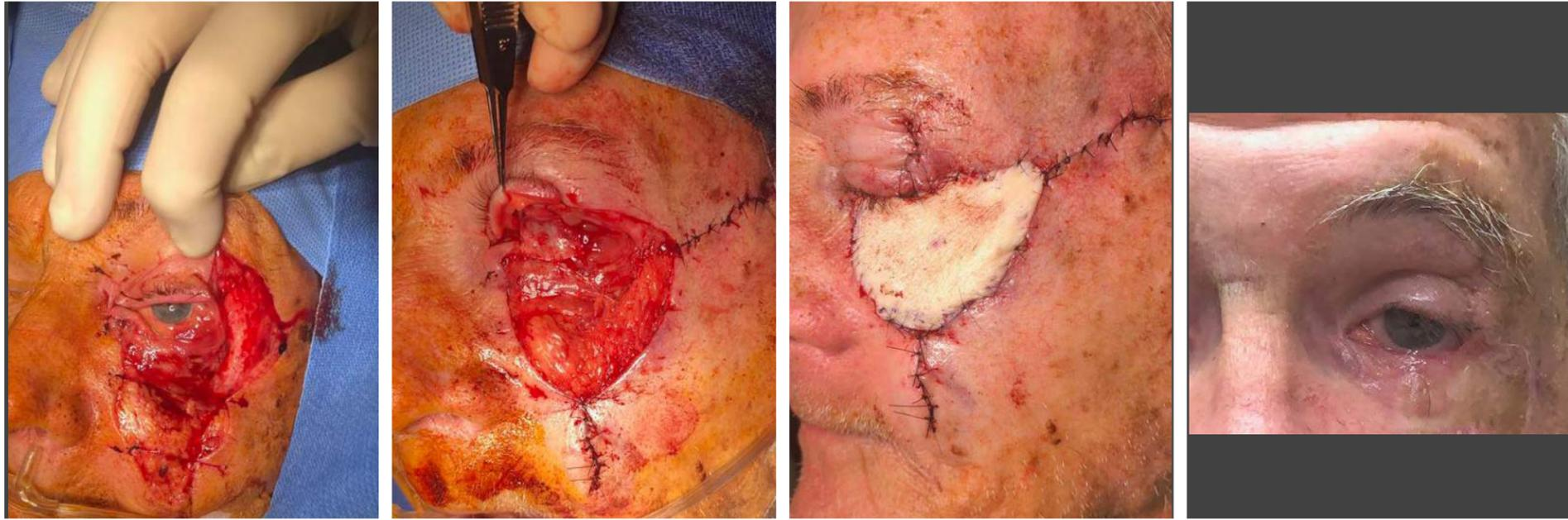

Before & After: MOHS Cancer Graft and Flap  
Reconstruction for Basal Cell Carcinoma



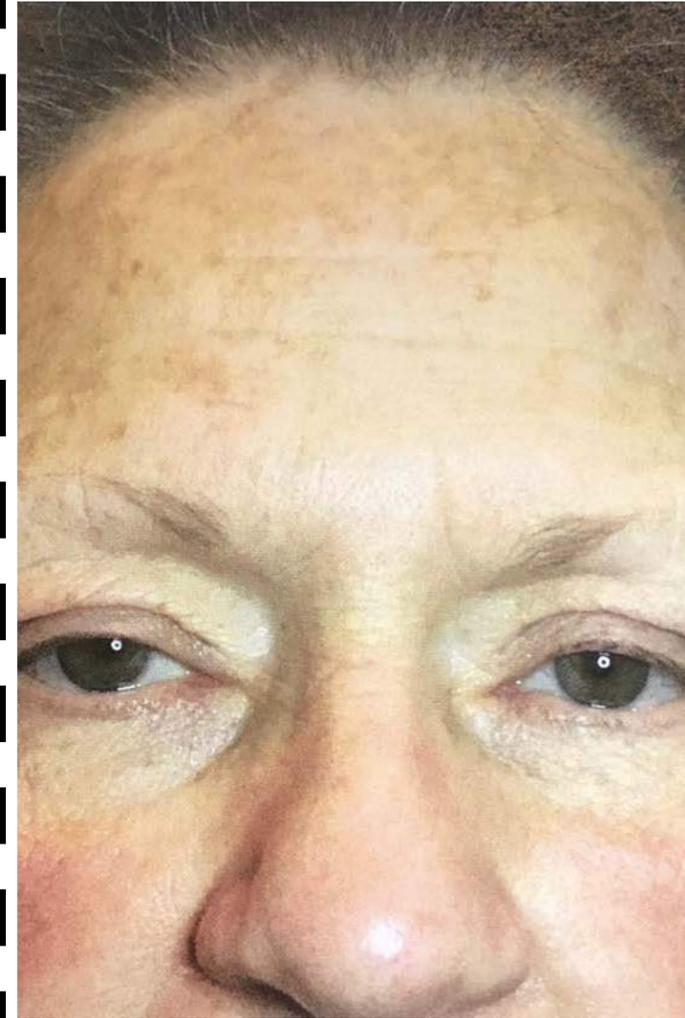

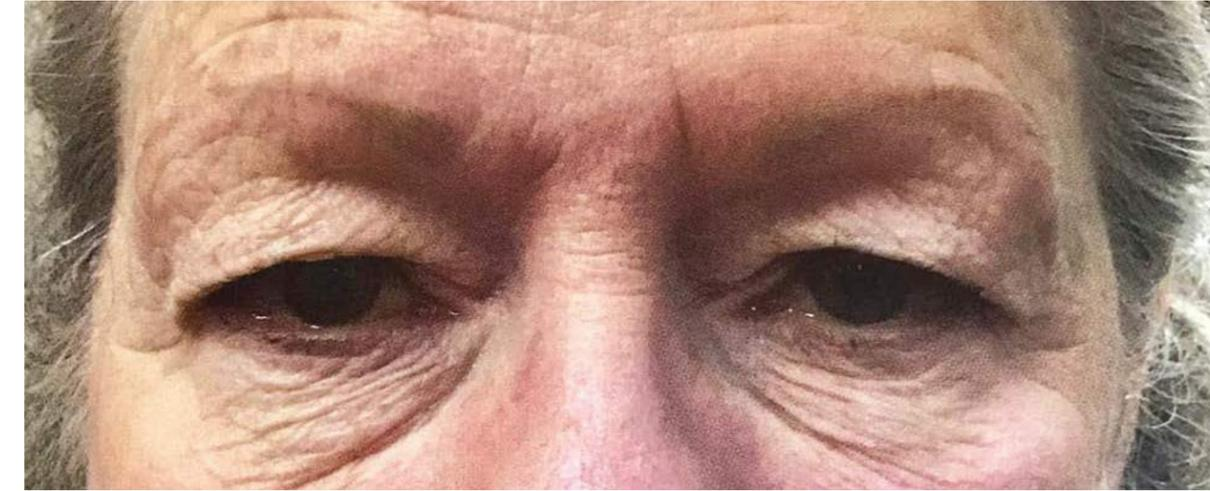

Before & After:  
Upper and Lower Eyelid  
Blepharoplasty



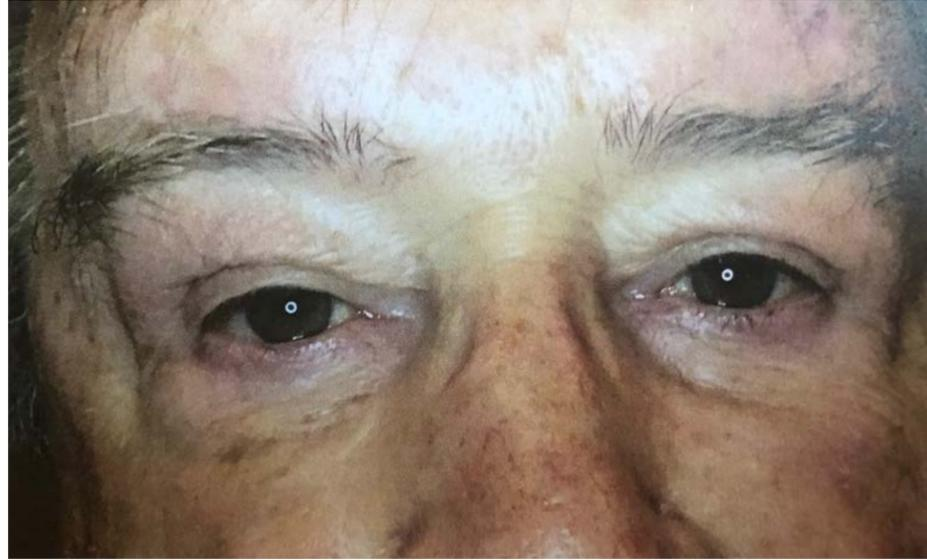

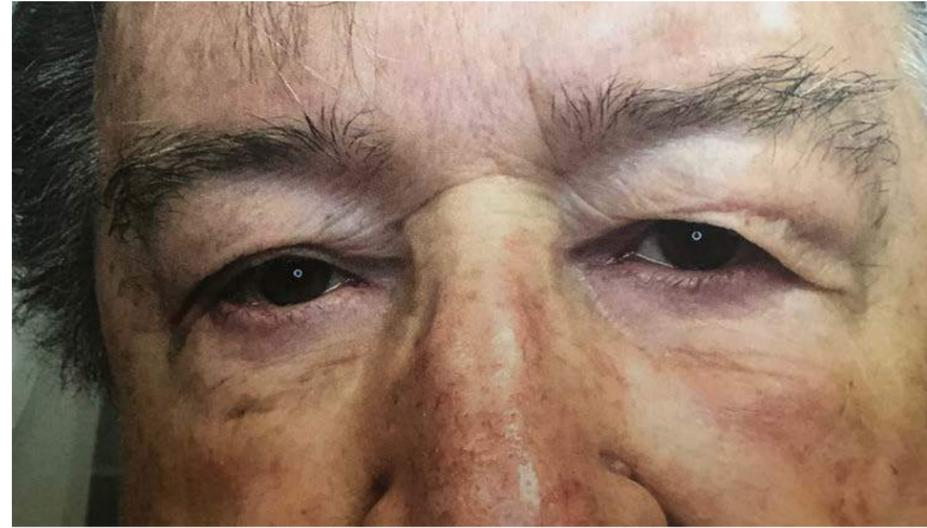

Before & After:

Upper Eyelid Blepharoplasty



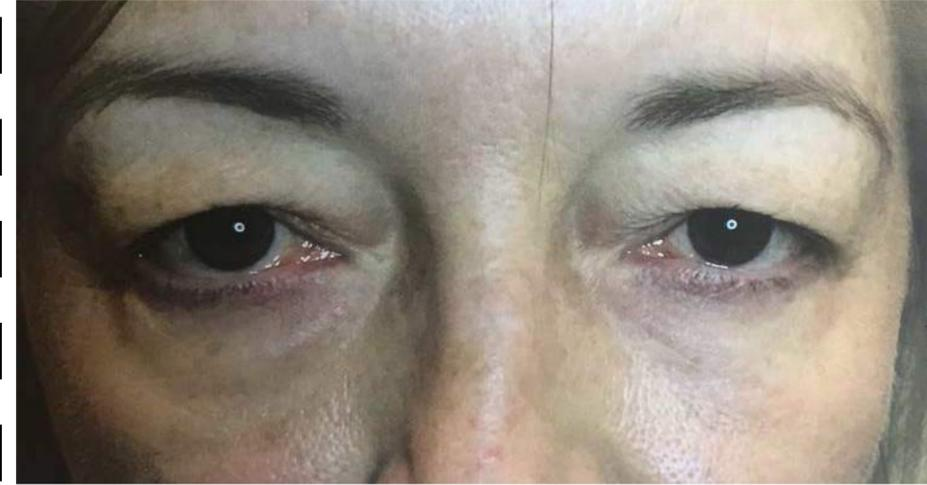

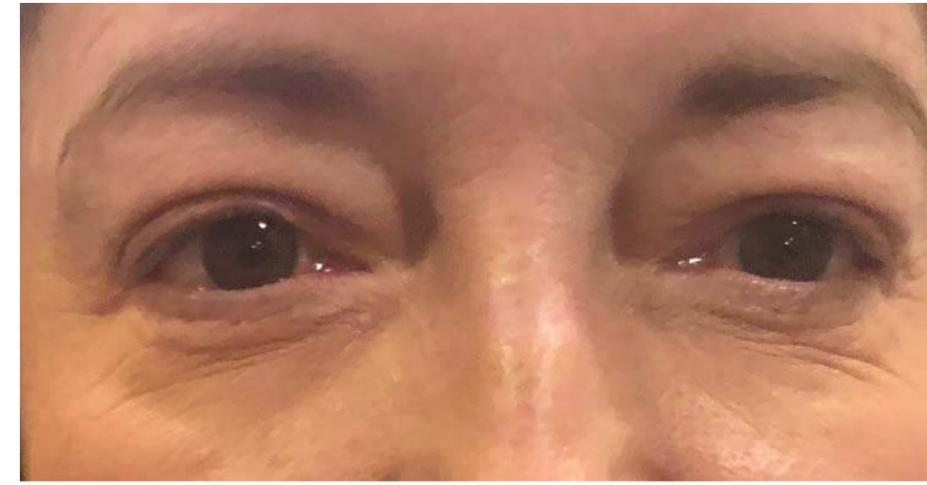

Before & After:

Upper Eyelid Blepharoplasty

Before & After:  
Upper and  
Lower Eyelid  
Blepharoplasty  
(Sleep Apnea)



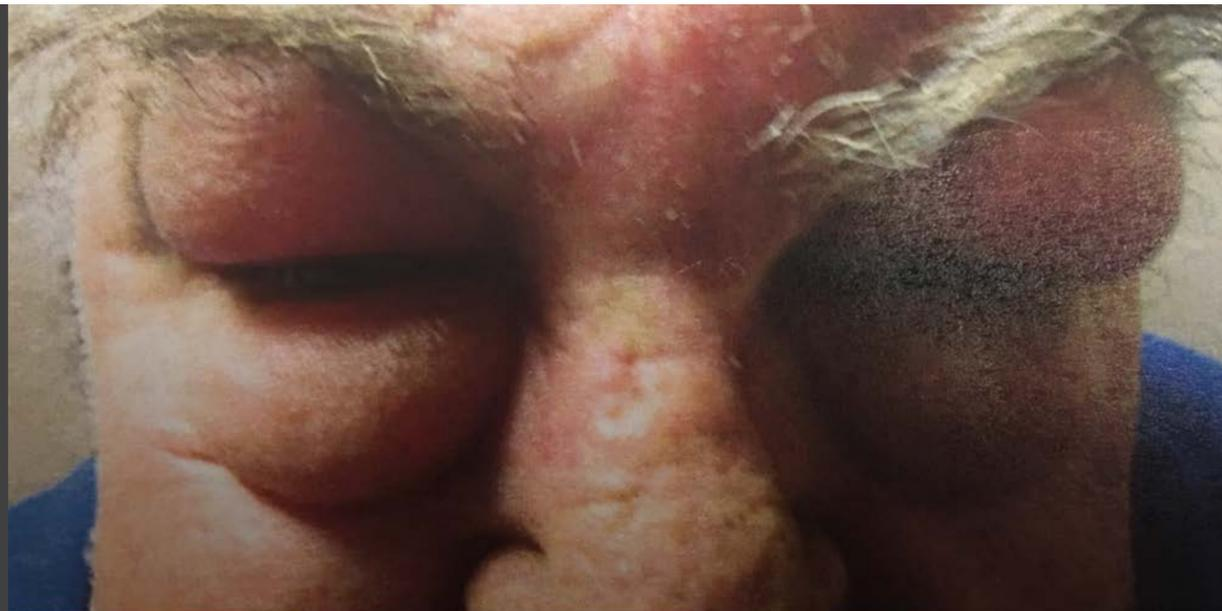

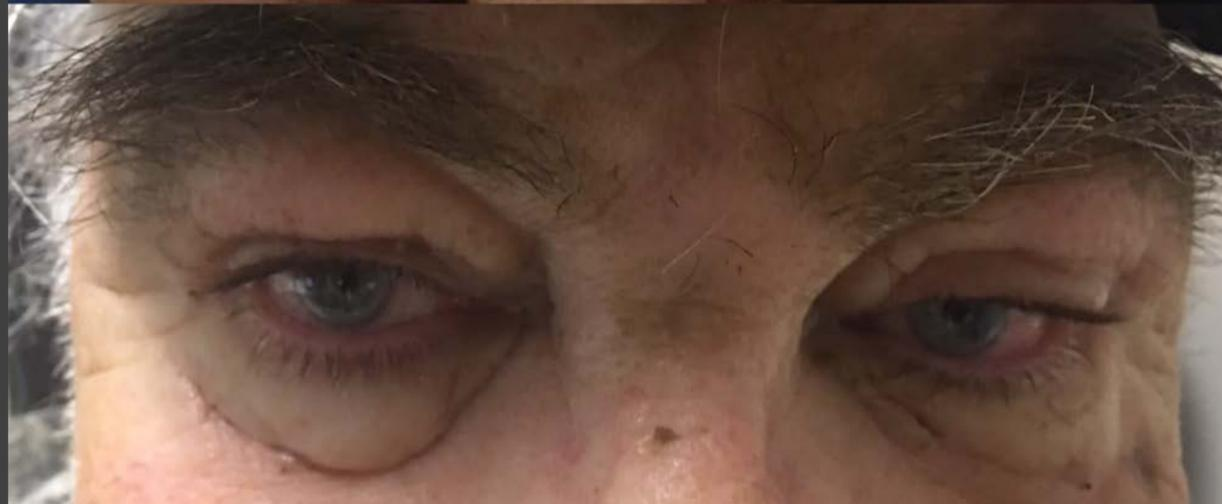

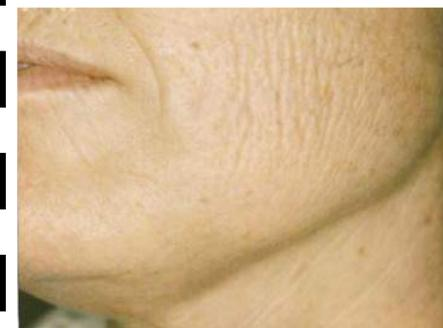

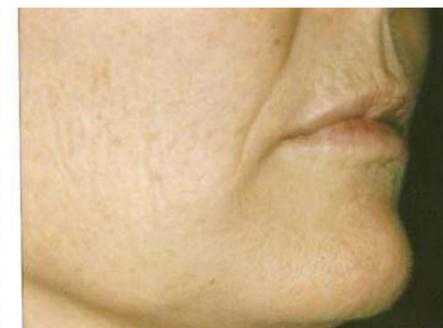

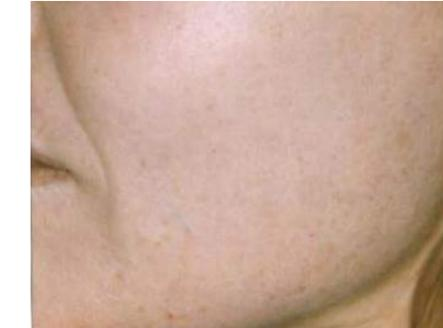

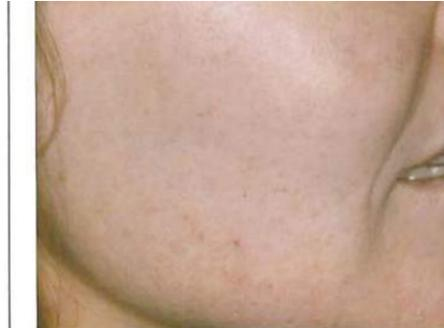

Before & One Month After:  
Skin Resurfacing



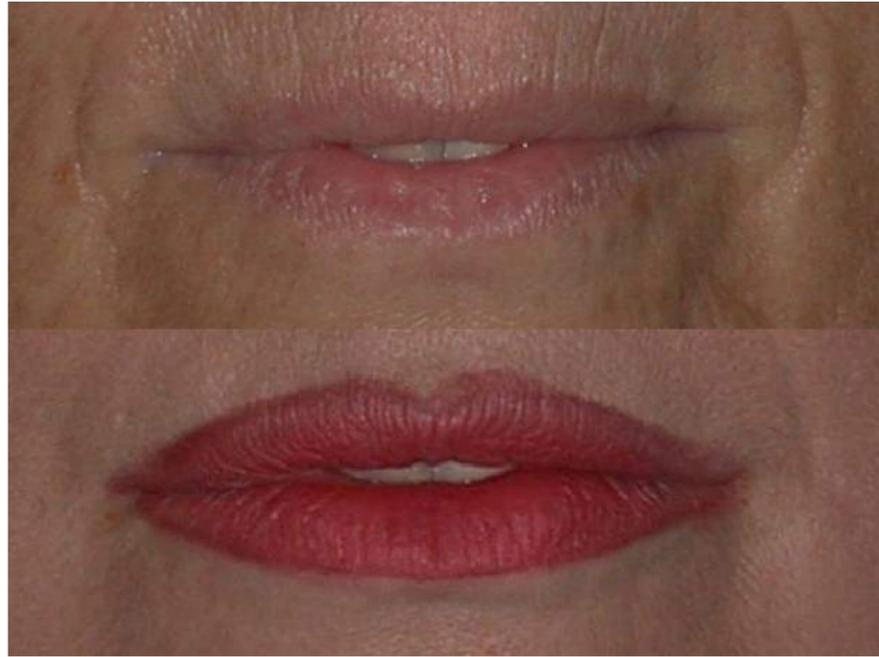

Before & One Month After:  
Botox Lip Flip and Restylane Refyne



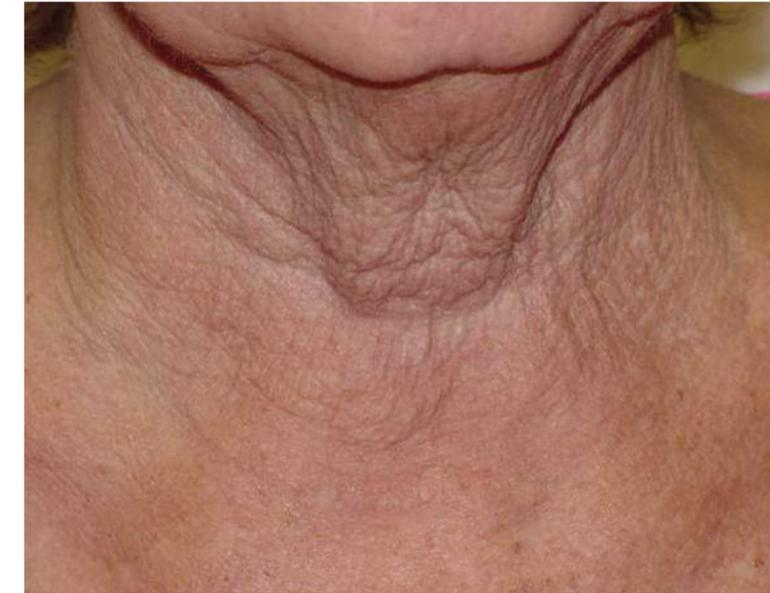

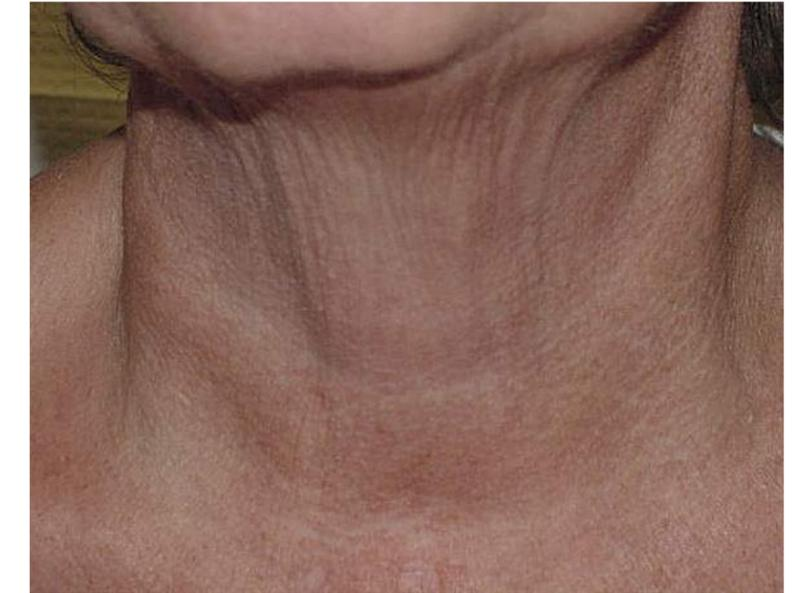

Before & Three Months After:  
Skin Resurfacing x 3



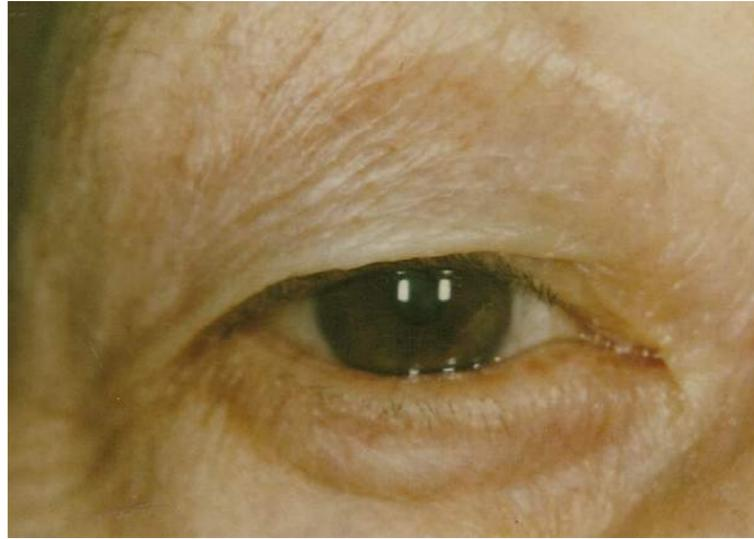

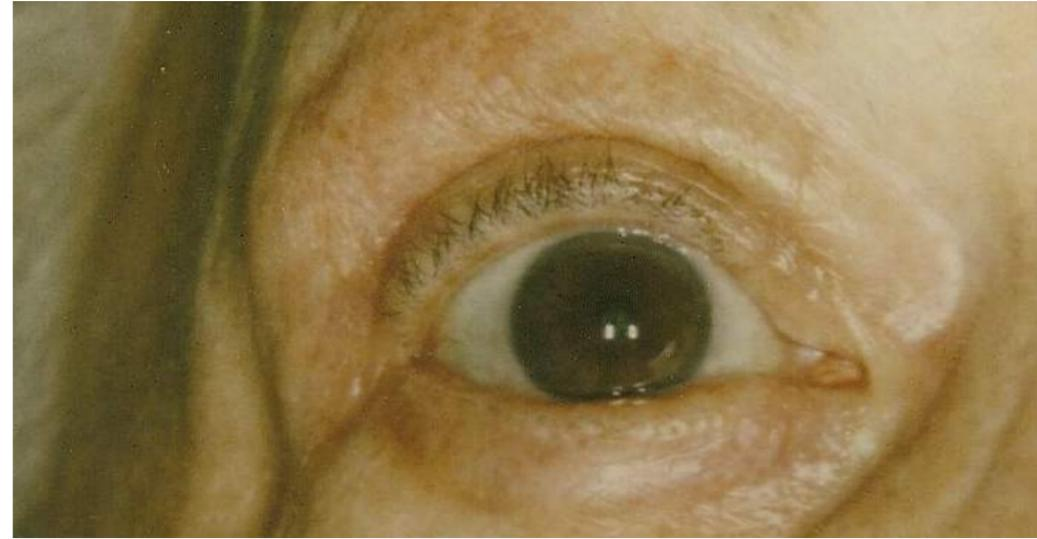

Before & After: Upper Lid Blepharoplasty  
and External Levator Muscle Lift



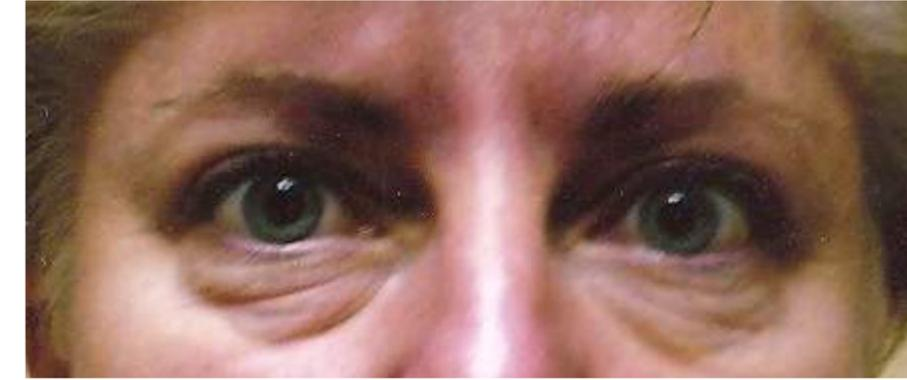

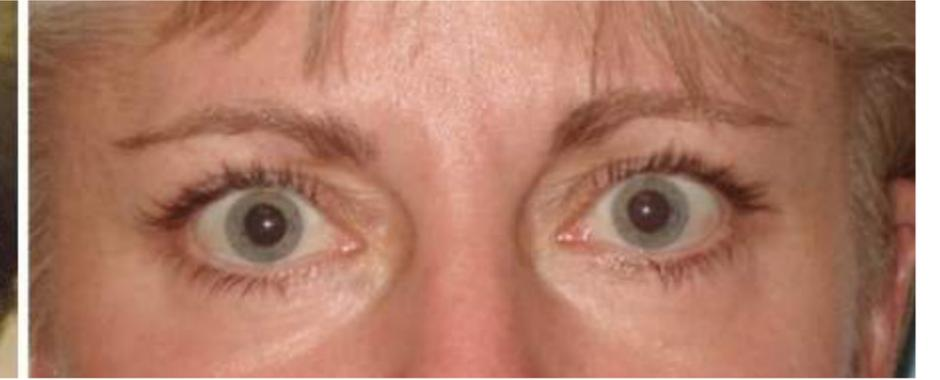

Before & After:  
Lower Lid Blepharoplasty & Skin Resurfacing



## Kimberly Cockerham, MD



C: 650-804-9270

O: 619-810-1275

F: 619-215-0404



CockerhamMD@gmail.com



CockerhamMD.com

