

A close-up photograph of a camera lens, showing the internal elements and the outer ring. The lens is positioned on the left side of the frame. The background is a soft, out-of-focus bokeh of purple, pink, and blue light. A dark grey semi-transparent banner is overlaid on the bottom right of the image, containing white text.

Patient Education

Before & After Gallery

Kimberly Cockerham, MD, FACS

Before & After:
Upper Lid Blepharoplasty



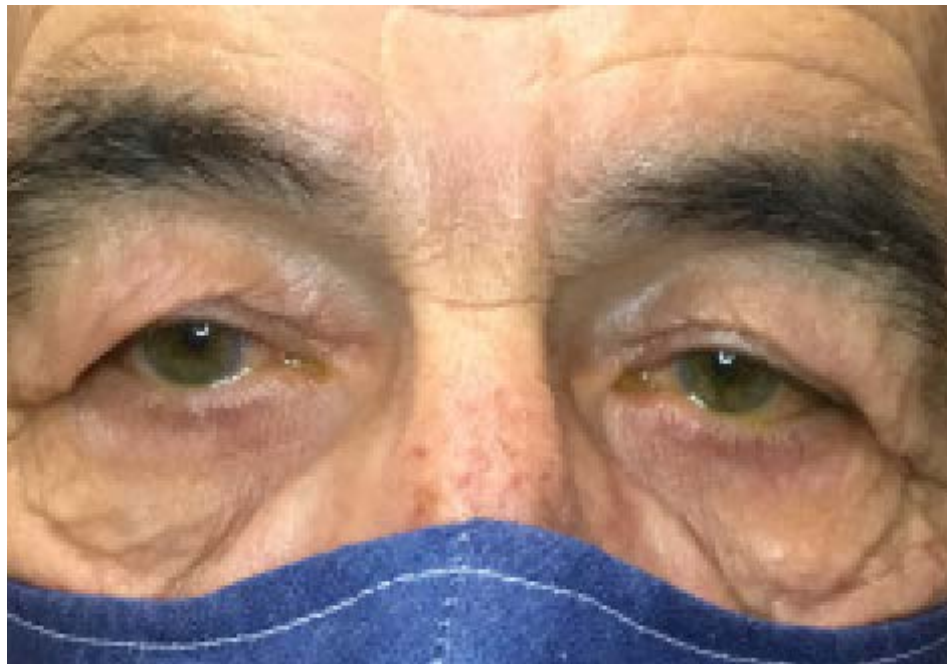

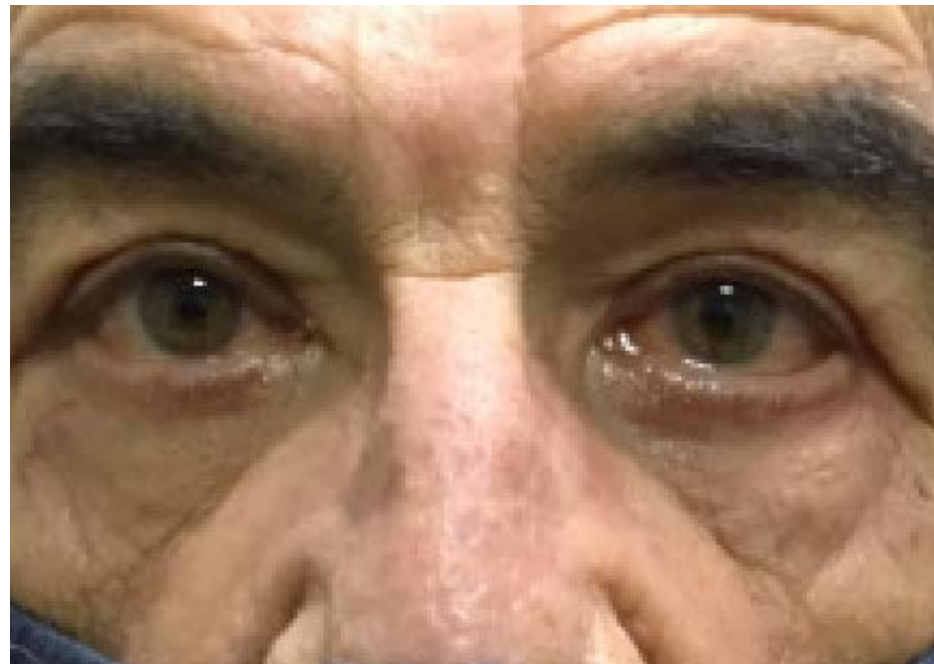

Before & After:
Upper Blepharoplasty



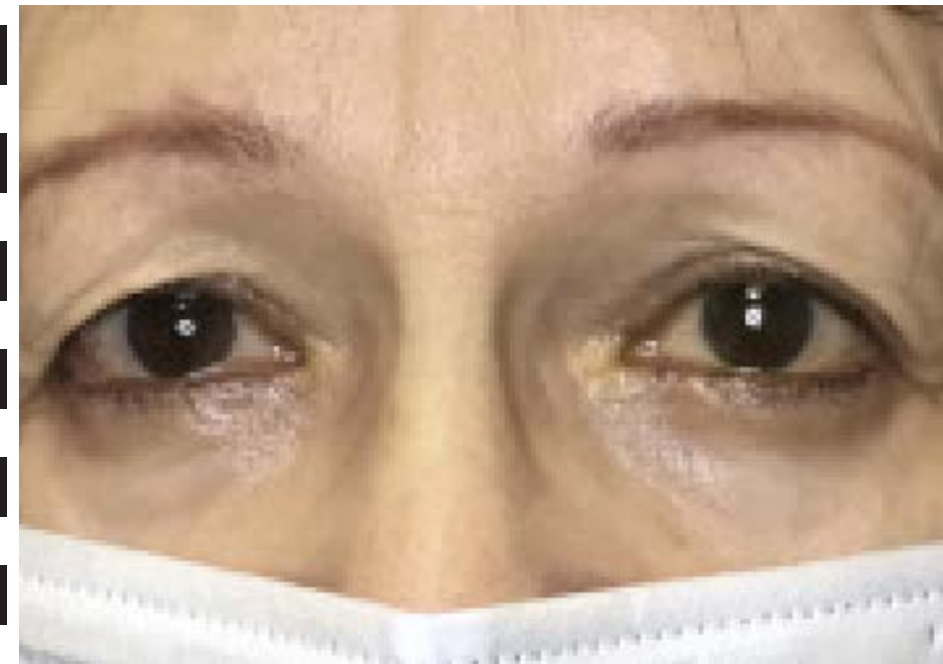

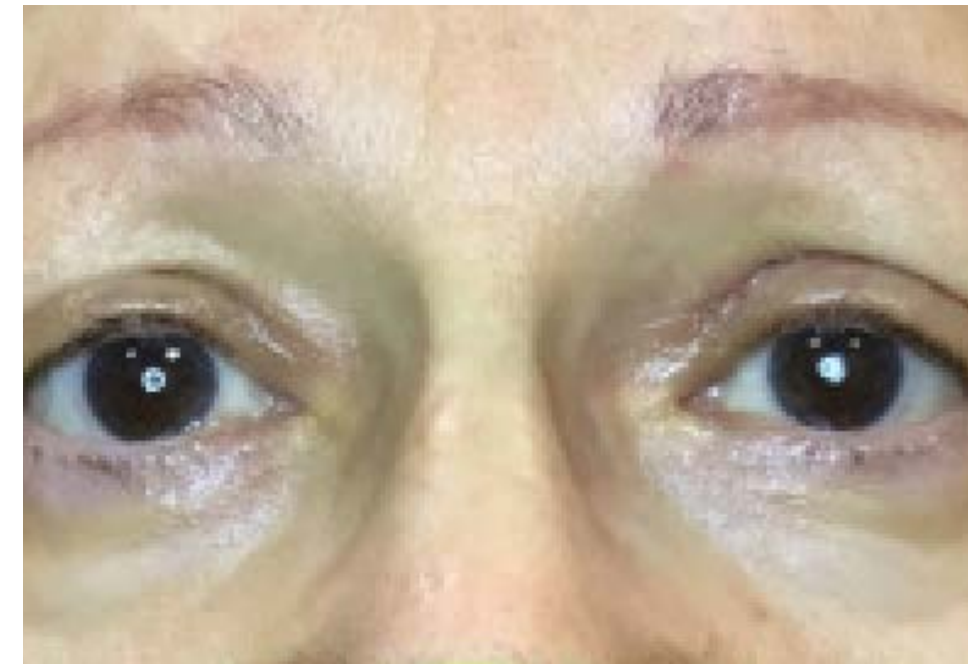

Before & After:
Upper Lid Blepharoplasty

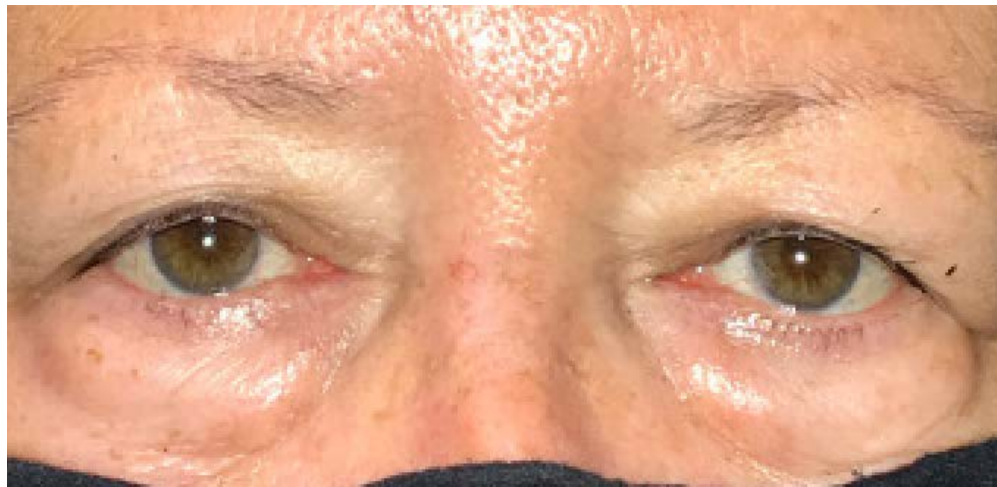

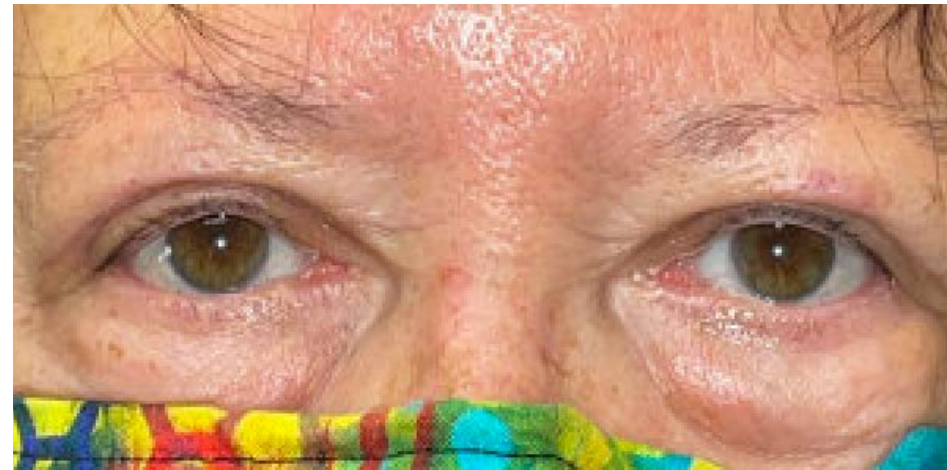

Before & After:
Upper Lid Blepharoplasty

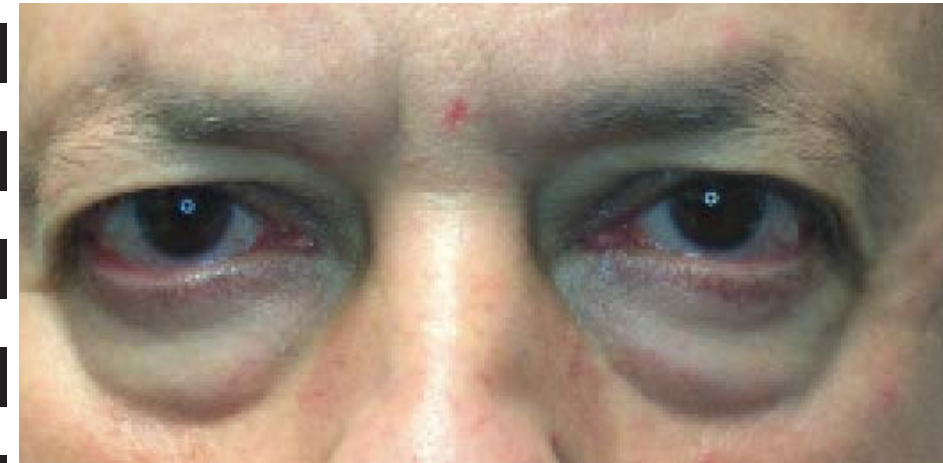

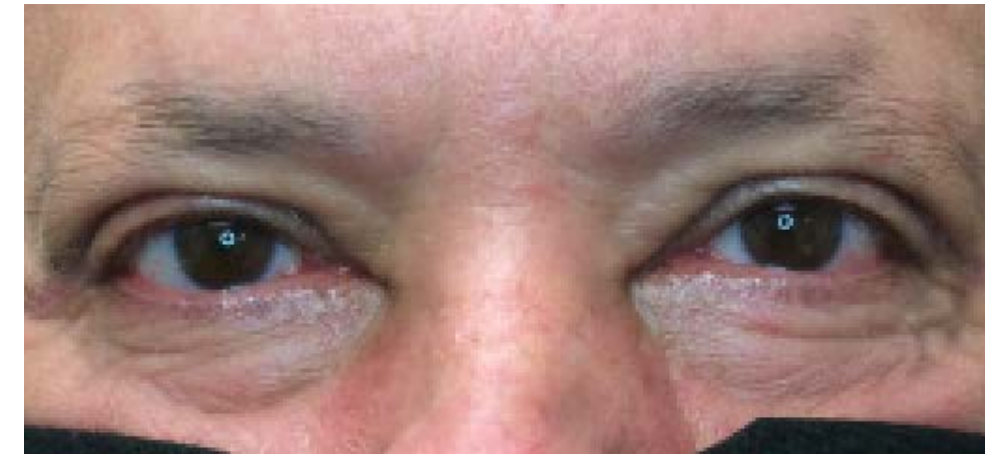

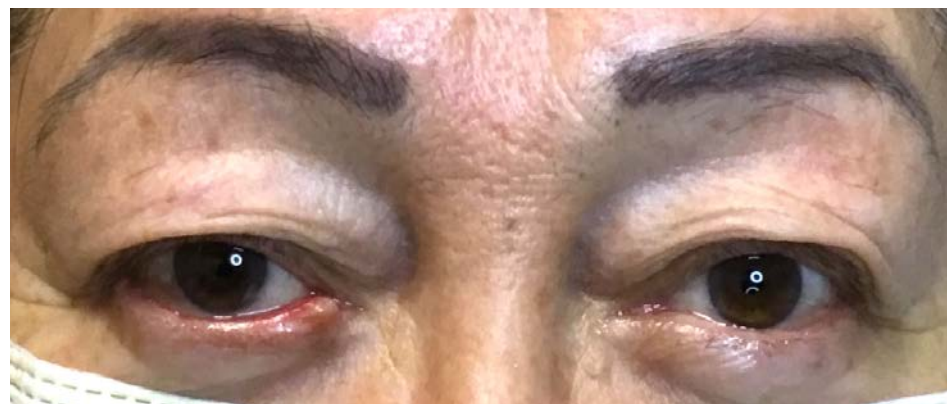

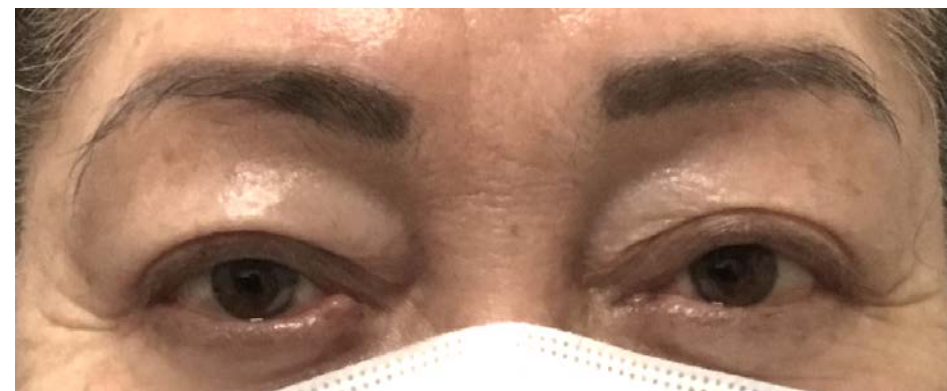

Before & After: Upper Lid Blepharoplasty
and Right Lower Lid Ectropion



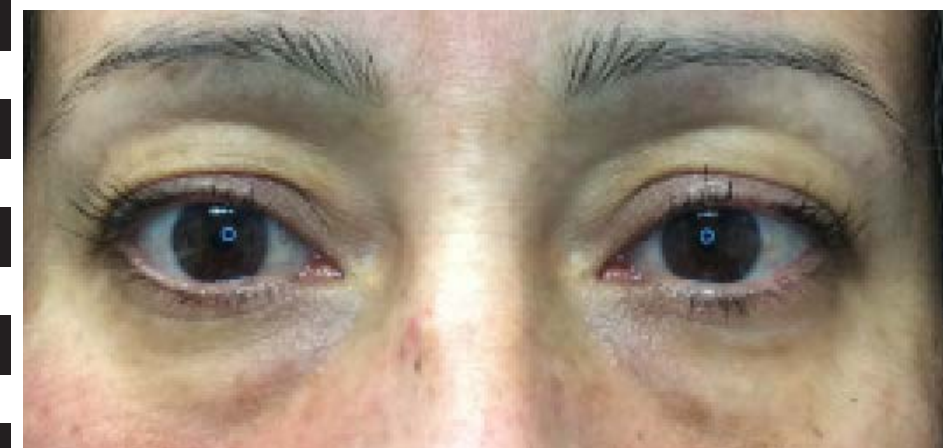

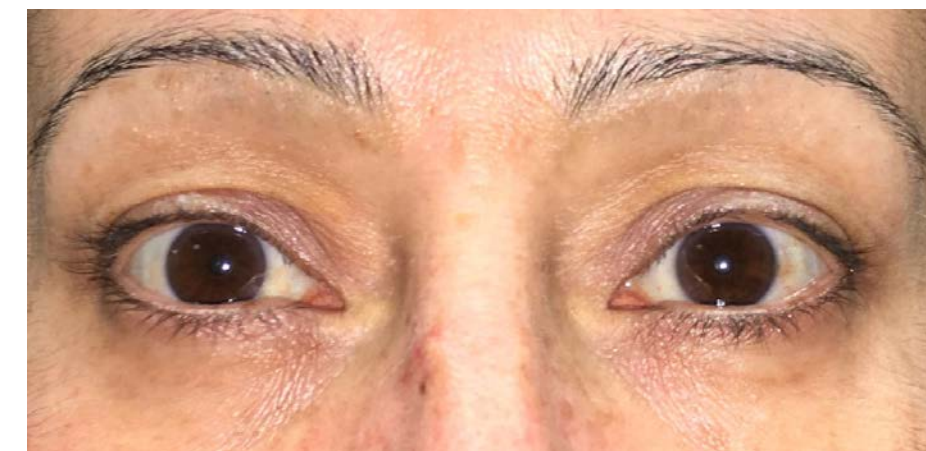

Before & After: Transconjunctival Lower Lid
Blepharoplasty (Cosmetic Self Pay)



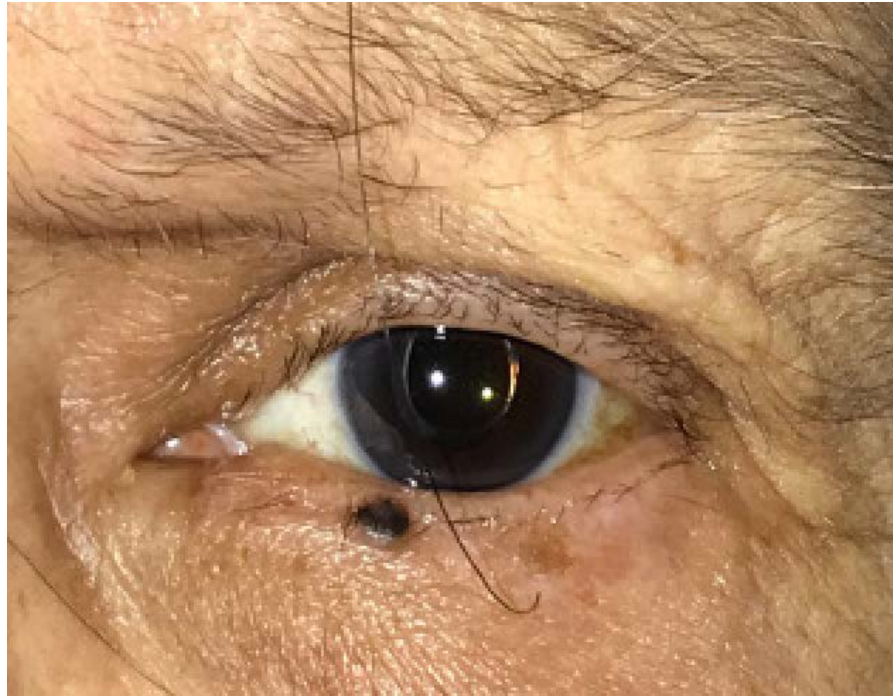

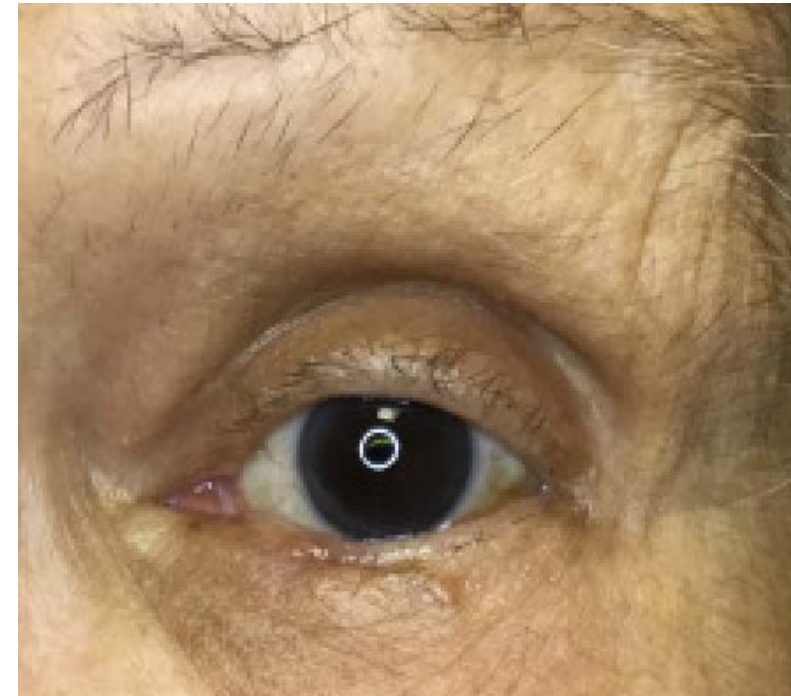

Before & After: Excisional Biopsy Left Lower
Eyelid Melanoma with Flap Reconstruction



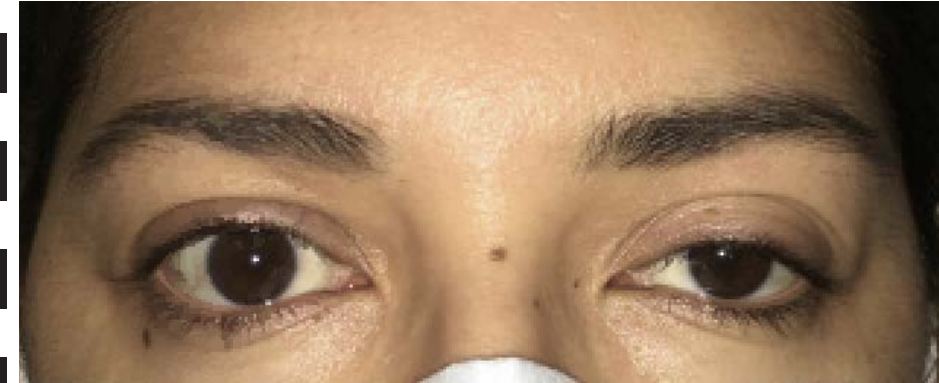

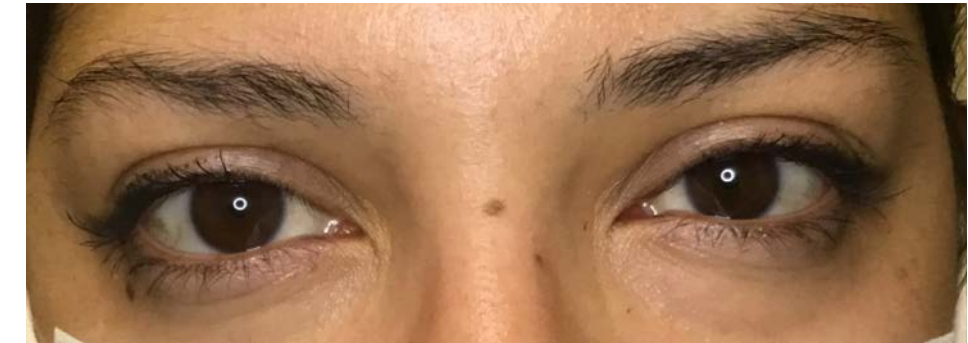

Before & After:
Left Internal Ptosis Repair



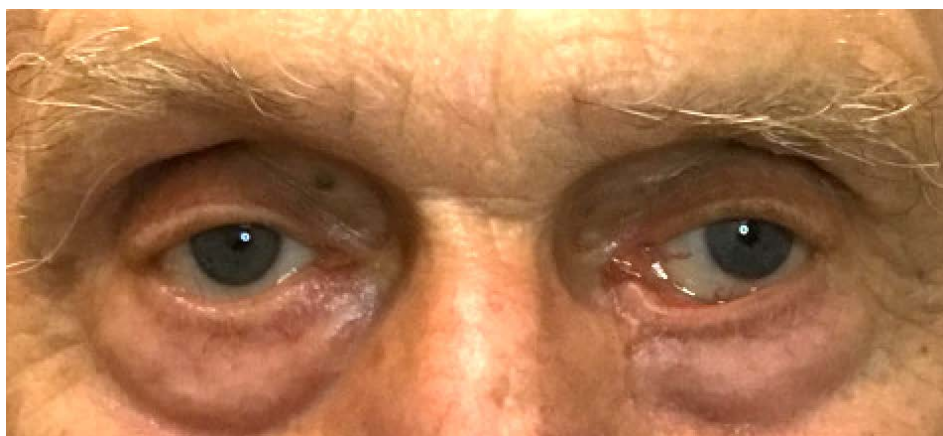

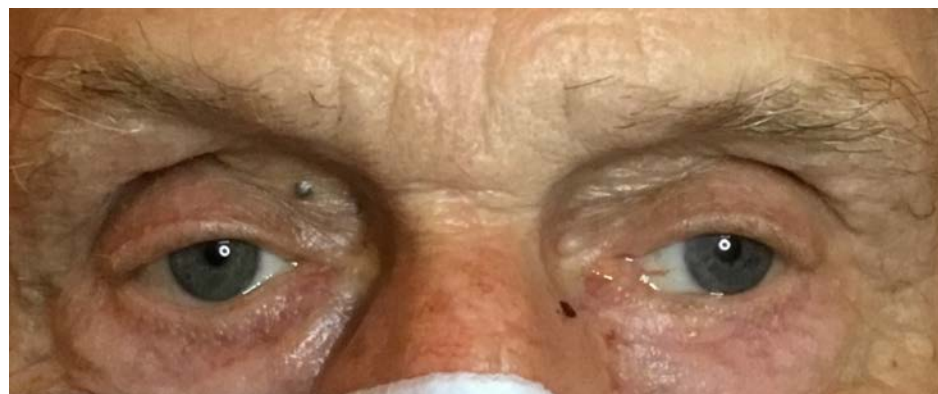

Before & After: Left Lower Eyelid Ectropion
and Eyelid Retraction Repair



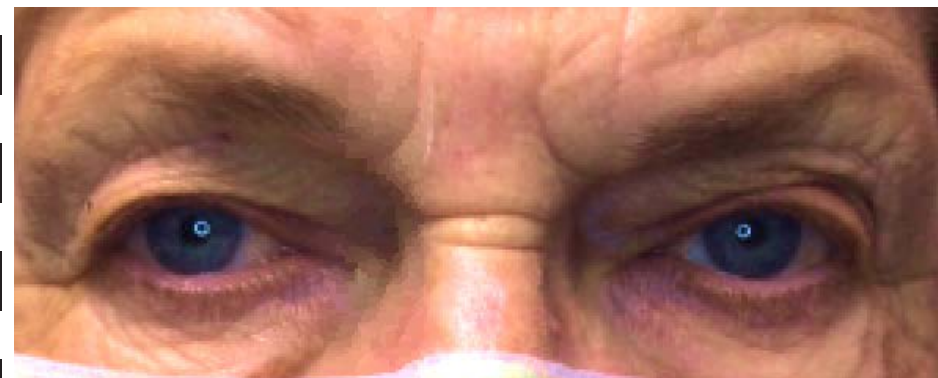

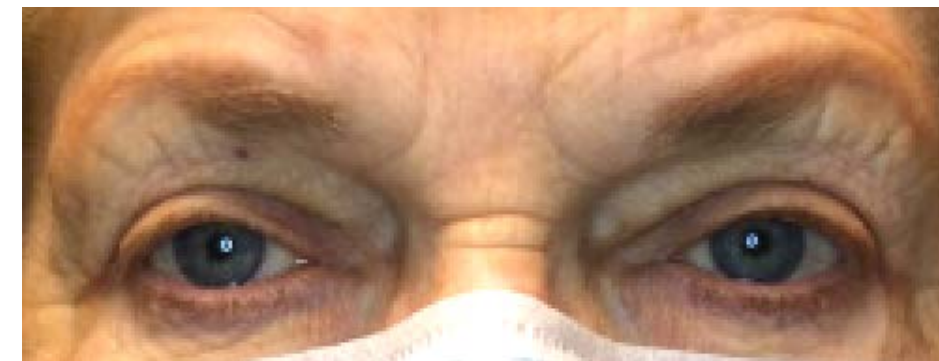

Before & After:
Upper Lid Blepharoplasty



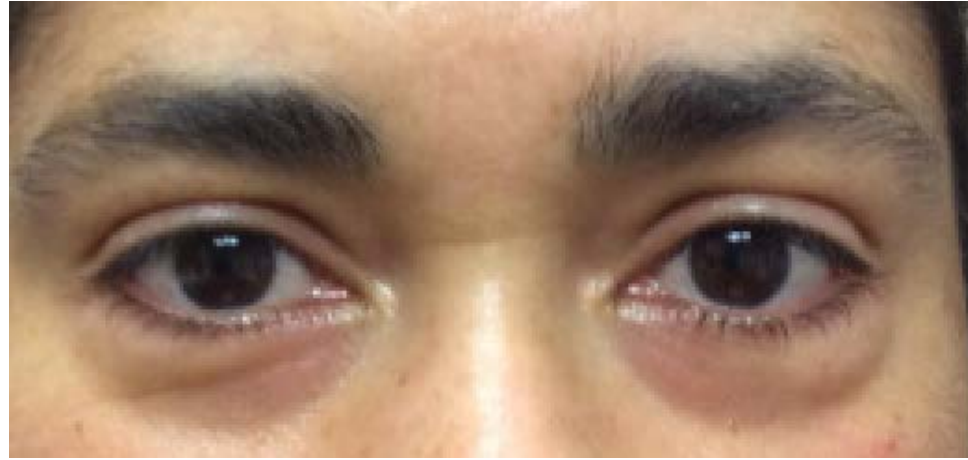

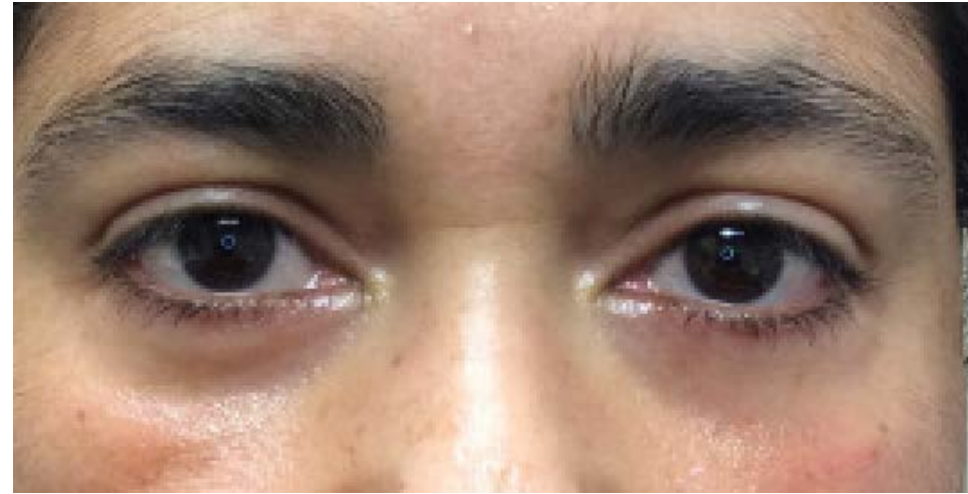

Before & After: Lower Lid Transconjunctival
Blepharoplasty (cosmetic self pay)



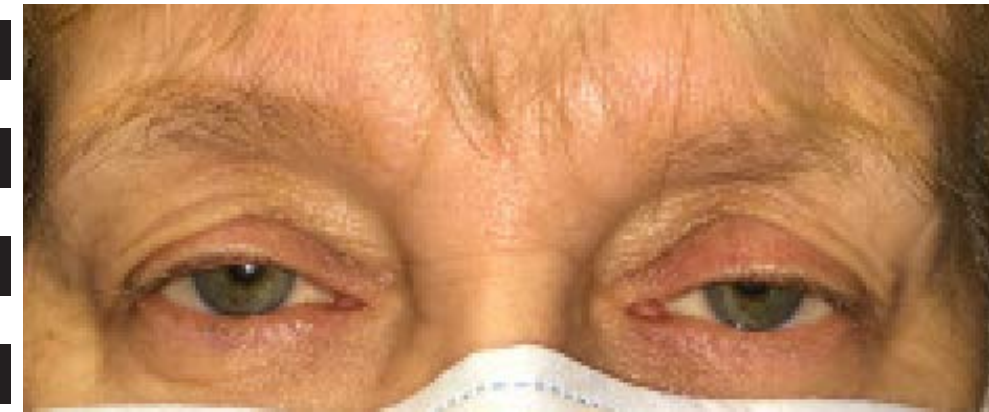

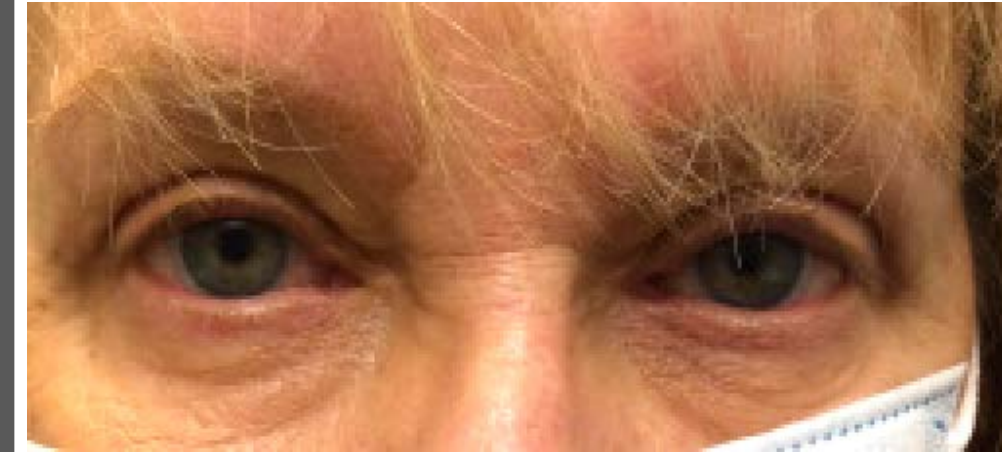

Before & After: Internal Ptosis Repair and
Blepharoplasty Upper Eyelid Skin Removal
and Muscle Tightening



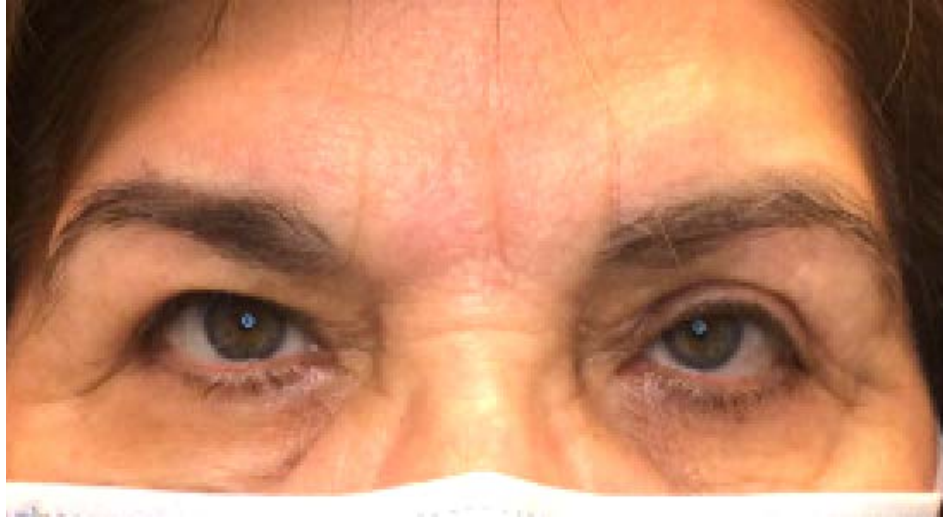

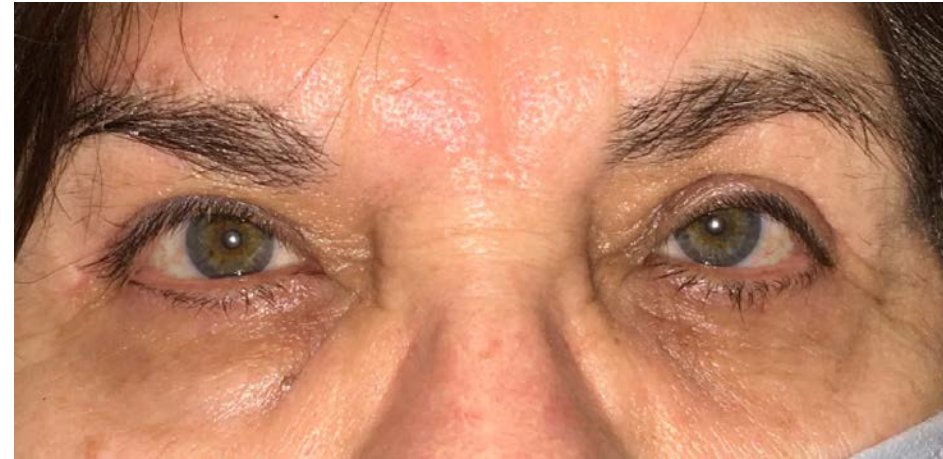

Before & After: Right Upper Eyelid
Blepharoplasty (upper eyelid skin removal)



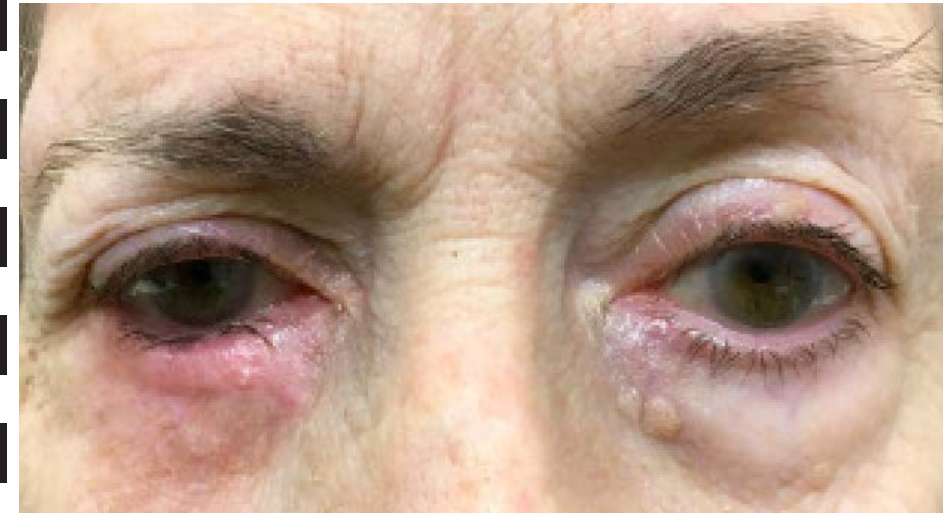

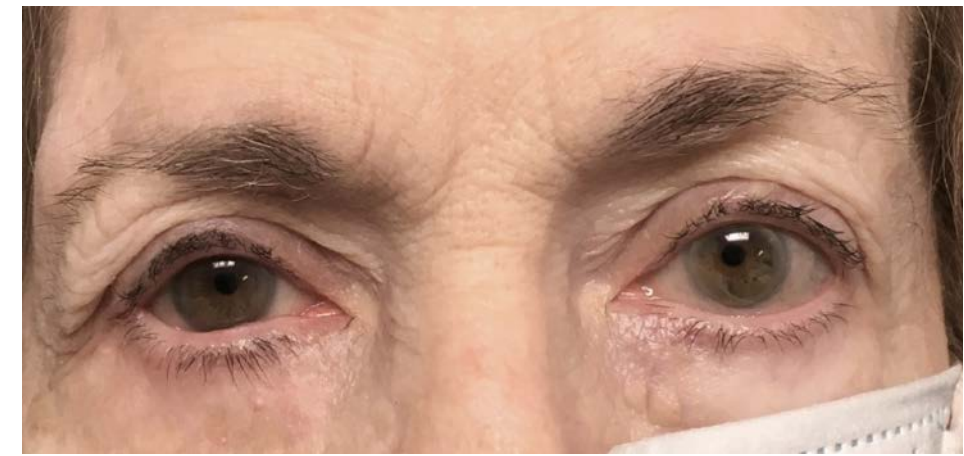

Before & After: Right Lower Eyelid Entropion
Repair (correction of in-turning eyelids)



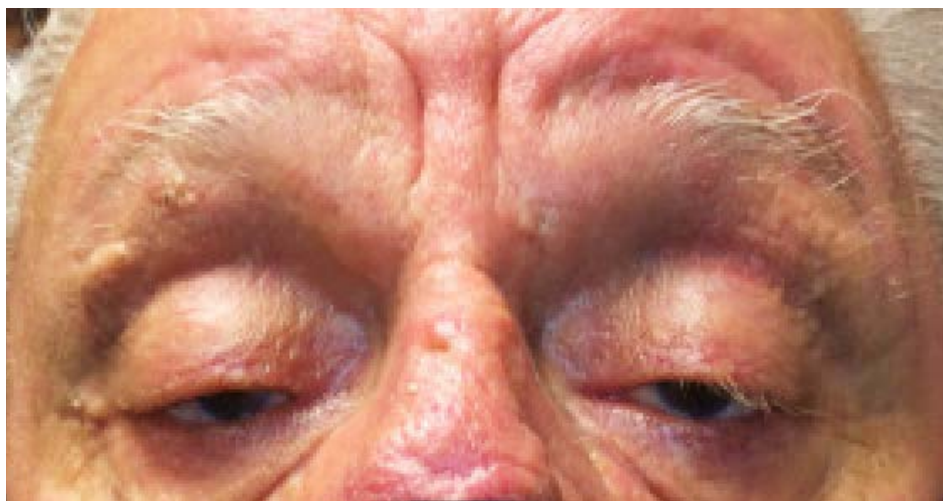

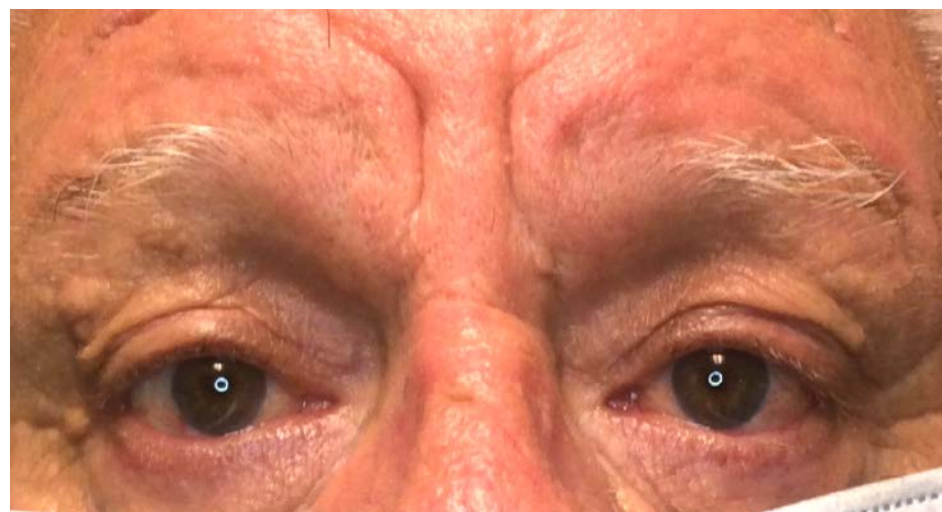

Before & After: Bilateral Eyelid Ptosis Repair
(Internal Ptosis and Frontalis Sling) for
Chronic Progressive Ophthalmoplegia (CPEO)



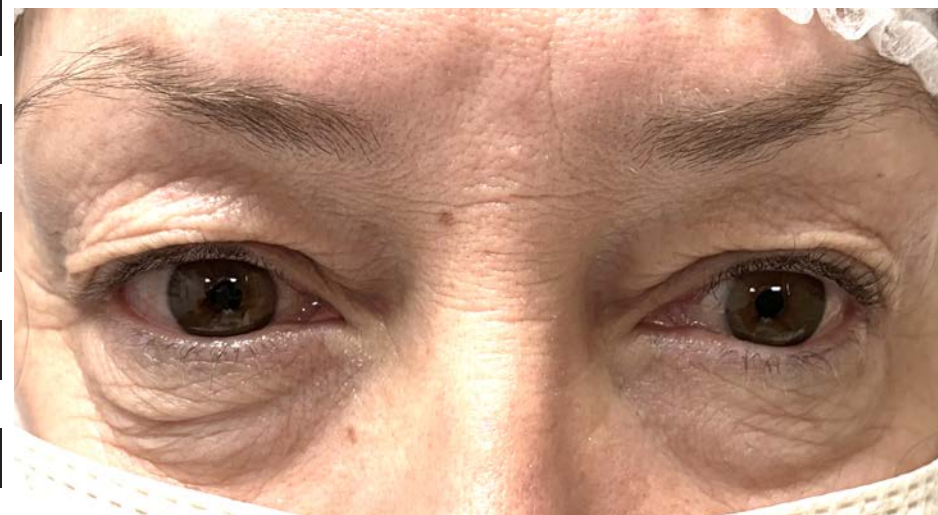

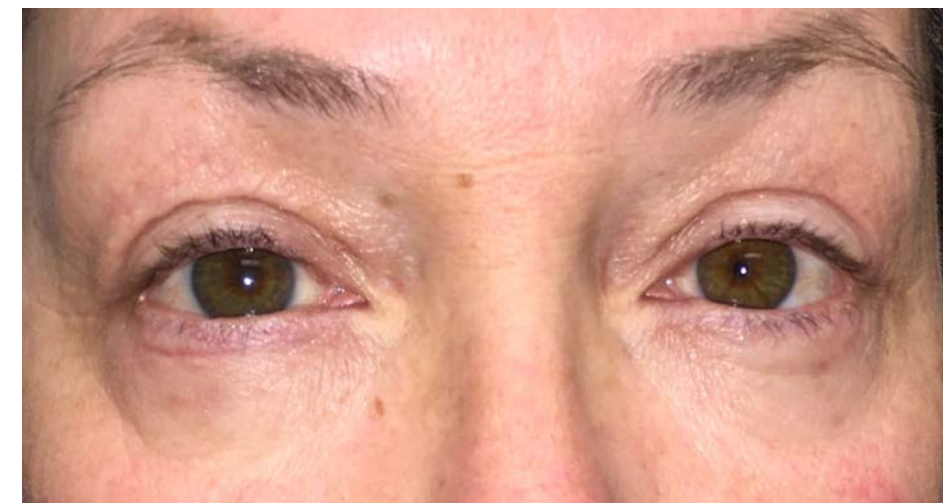

Before & After: Two weeks following
Bilateral Upper and Lower Lid
Blepharoplasty (cosmetic self pay)



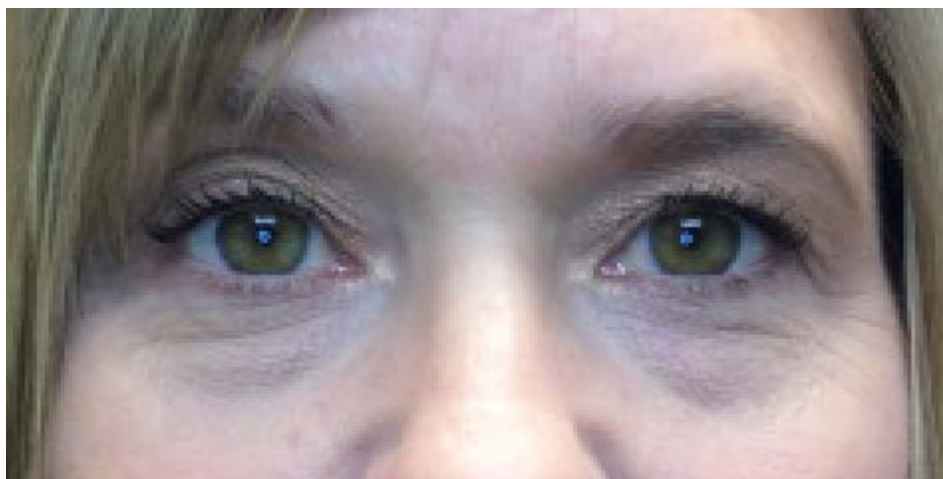

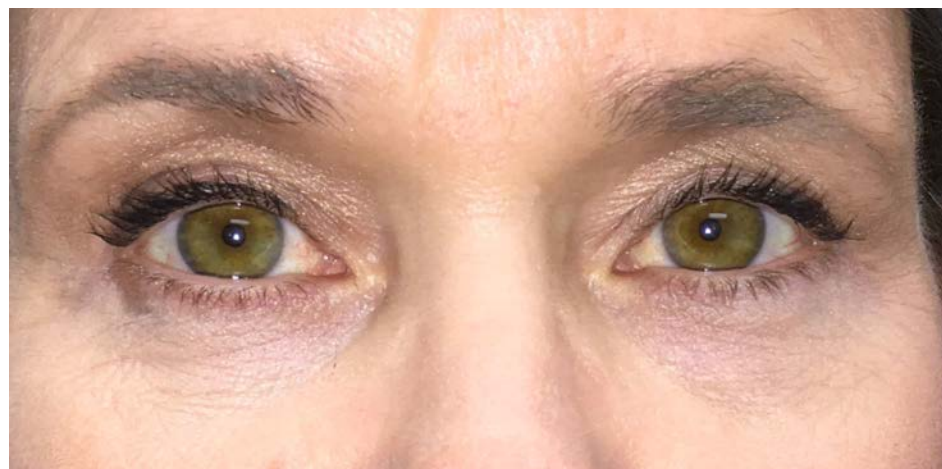

Before & After: Bilateral Upper and Lower
Lid Blepharoplasty (cosmetic self pay)



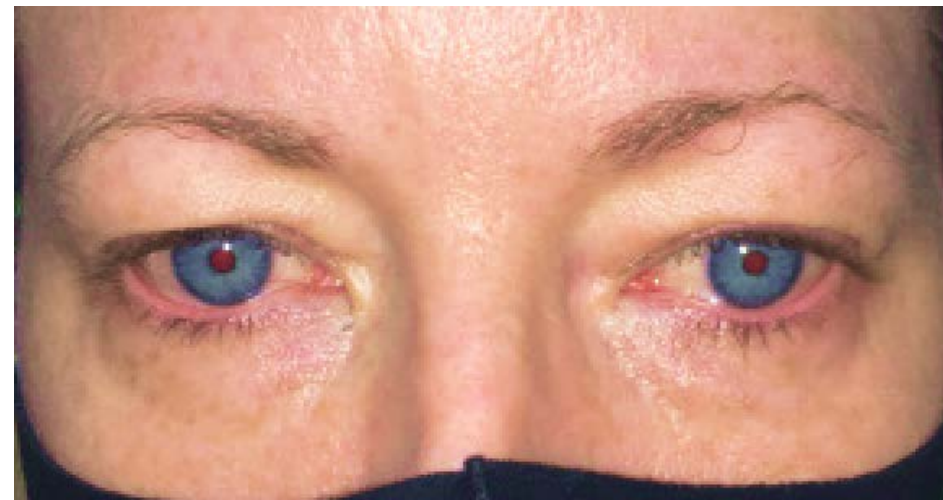

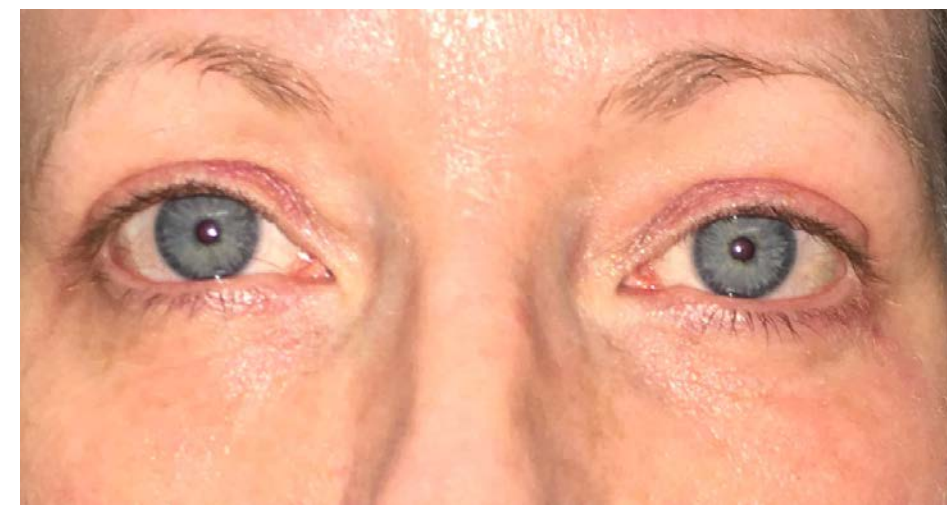

Before & Two Weeks After:
Bilateral Upper Lid Blepharoplasty



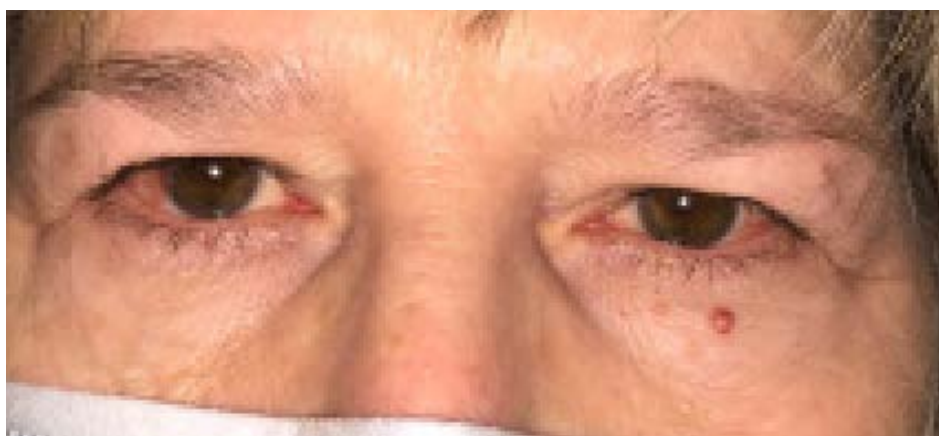

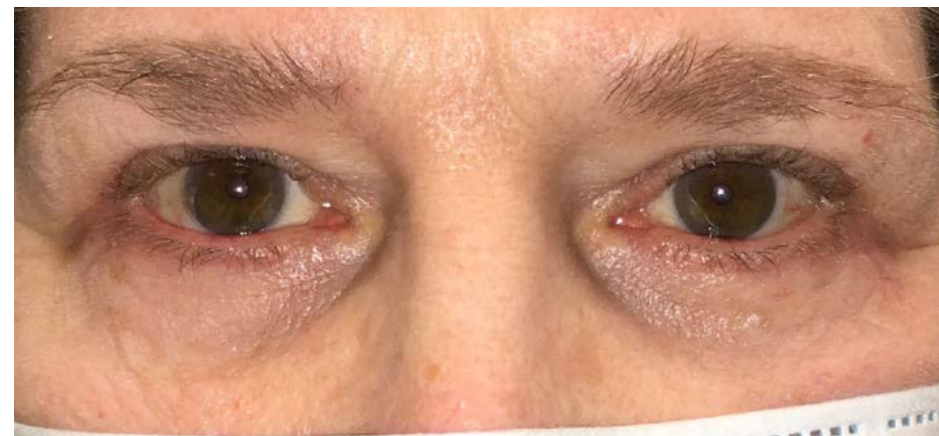

Before & After: Bilateral Upper Lid
Blepharoplasty and Brow Lift



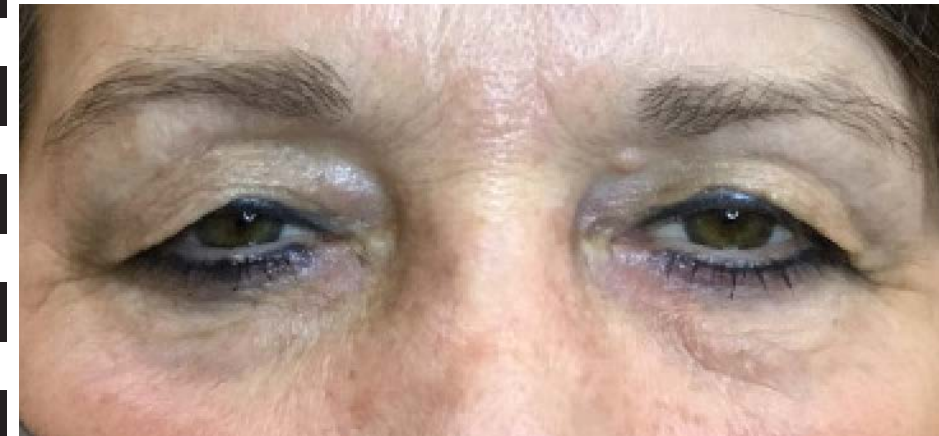

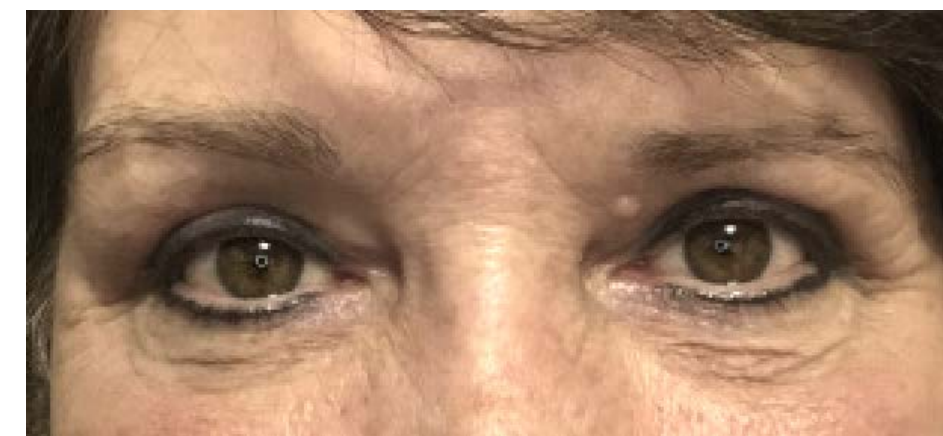

Before & After: Bilateral Upper Lid
Blepharoplasty and Brow Lift



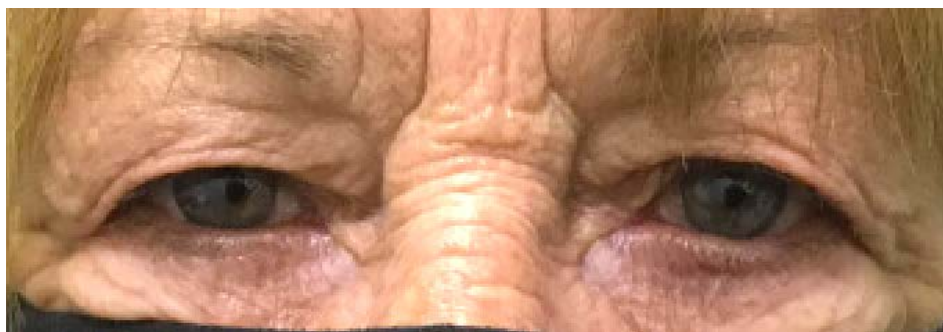

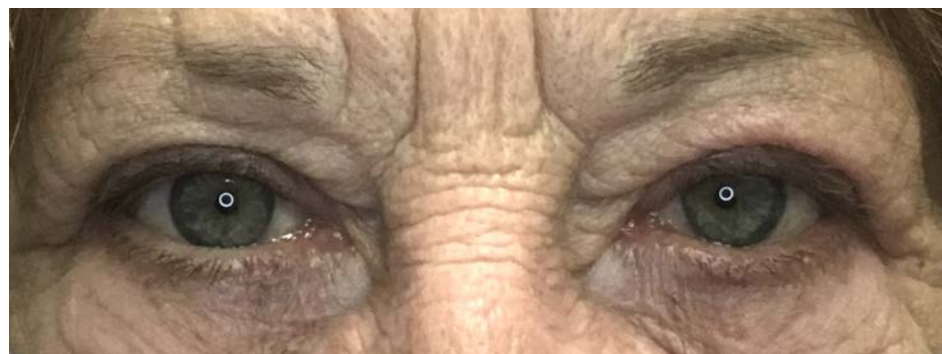

Before & After:
Bilateral Upper Lid Blepharoplasty



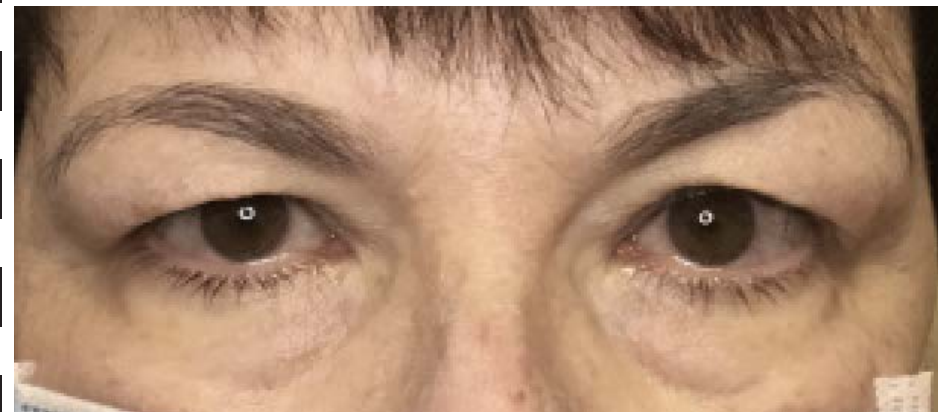

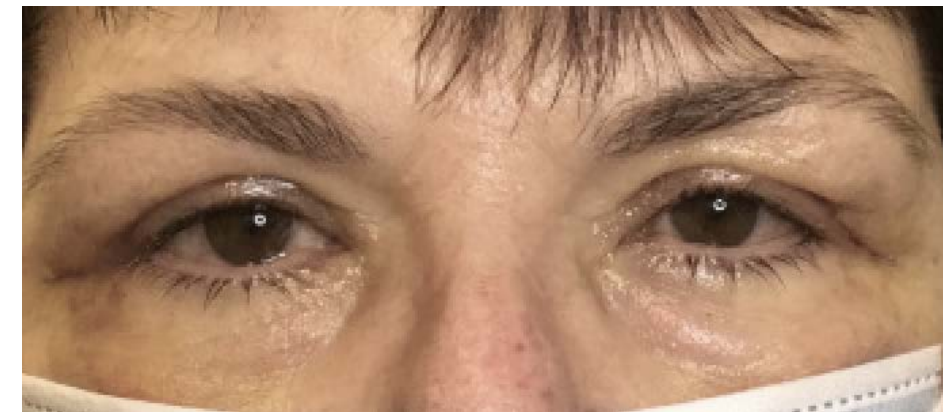

Before & After: Post-Op Day 7
Bilateral Upper Lid Blepharoplasty



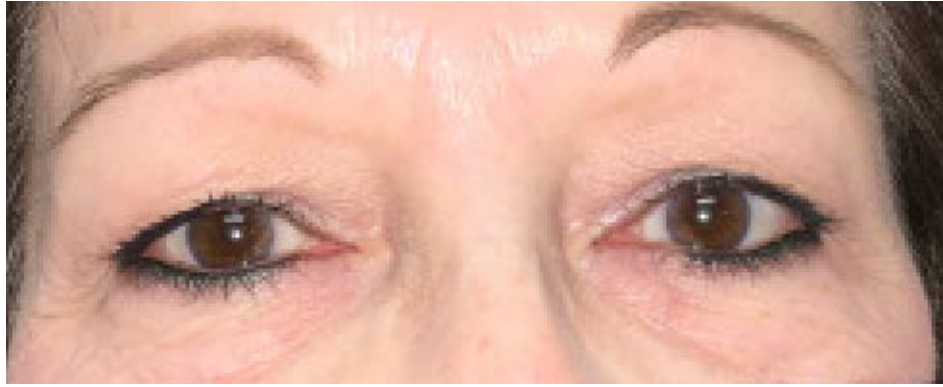

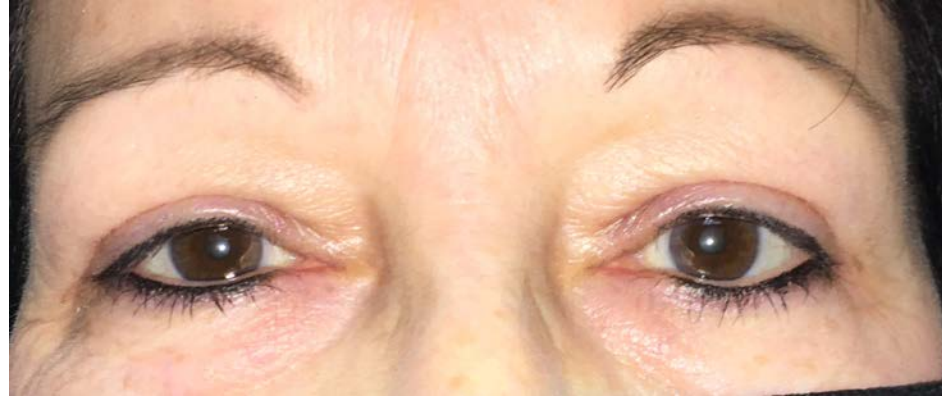

Before & After: Post-Op Day 7
Bilateral Upper Lid Blepharoplasty



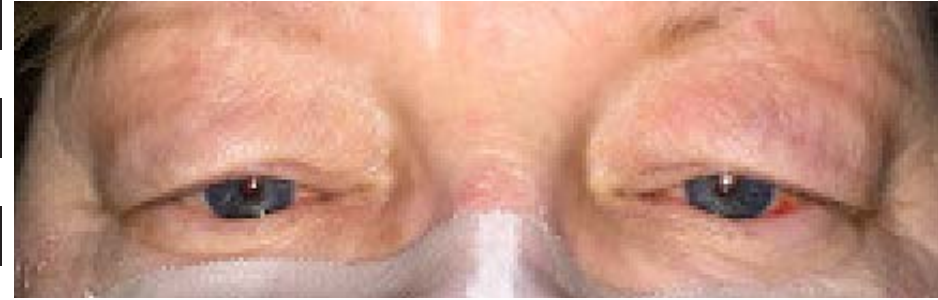

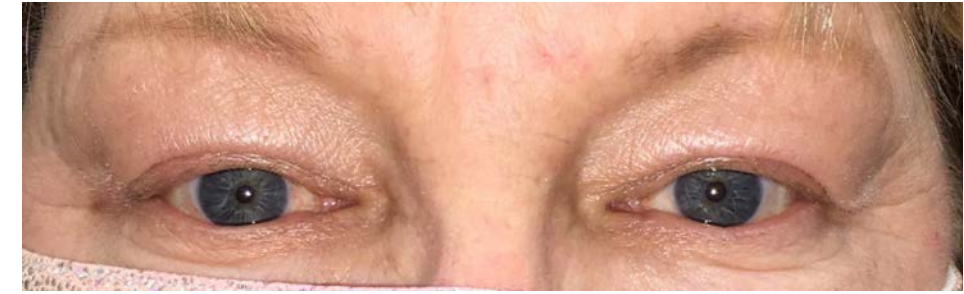

Before & One Month After:
Bilateral Upper Lid Blepharoplasty



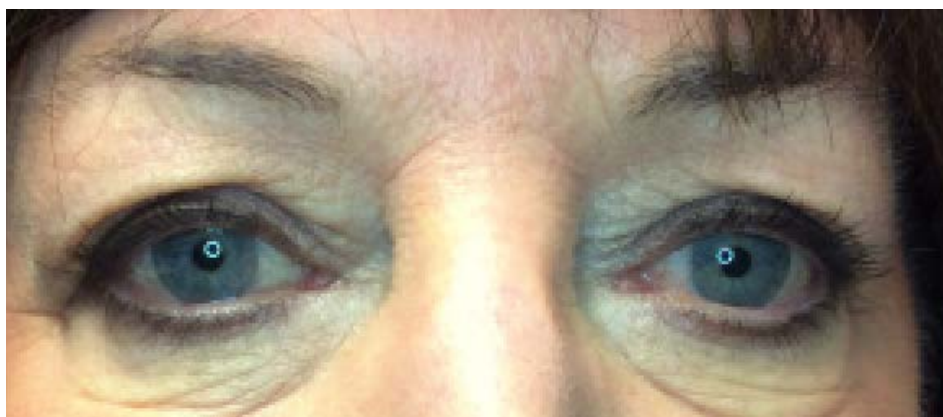

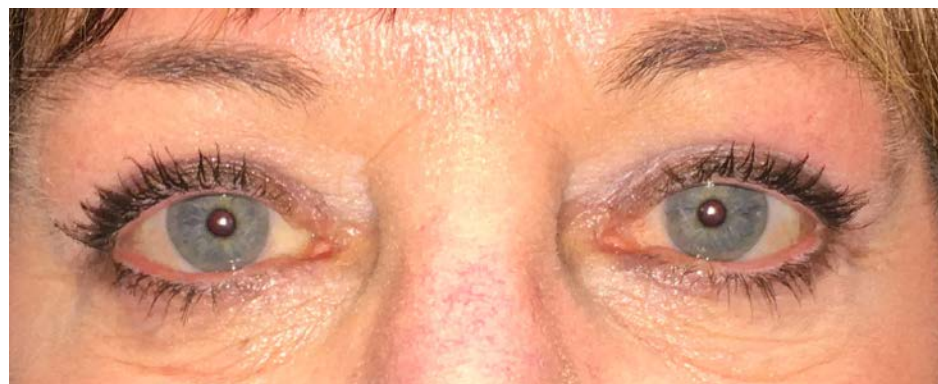

Before & Three Months After:
Upper Lid Blepharoplasty and Resurfacing
of Lower Eyelids



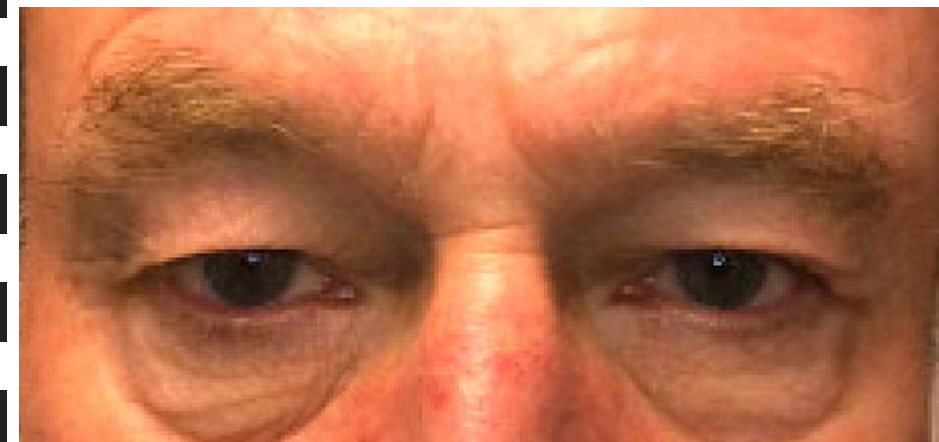

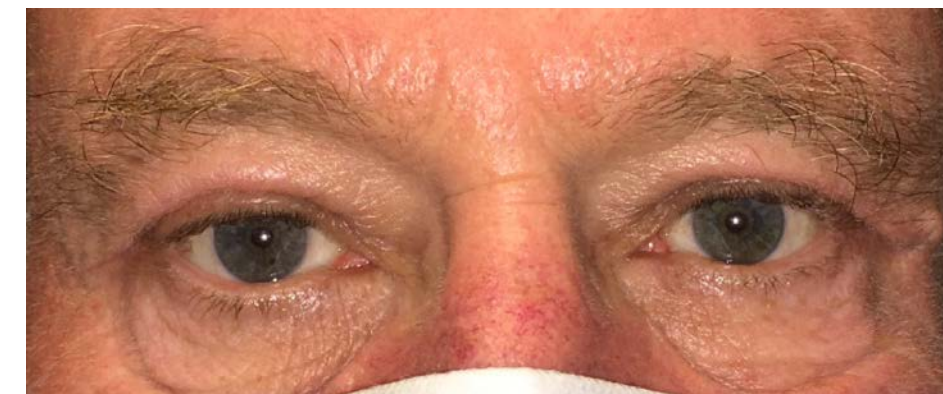

Before & One Month After:
Bilateral Upper Lid Blepharoplasty



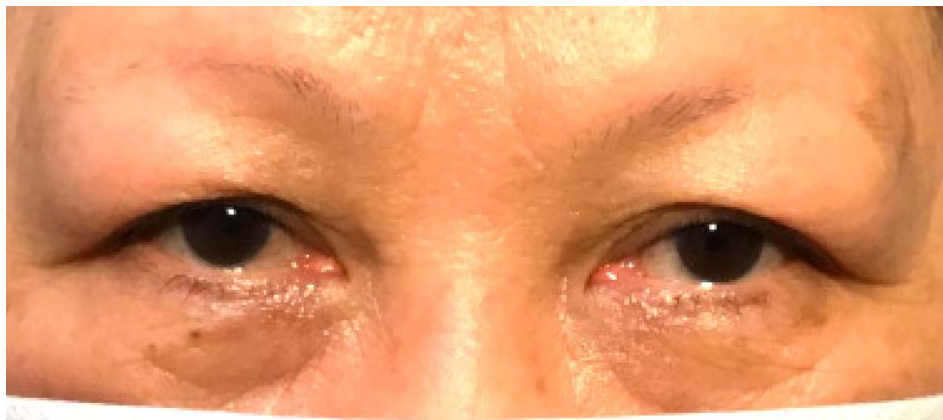

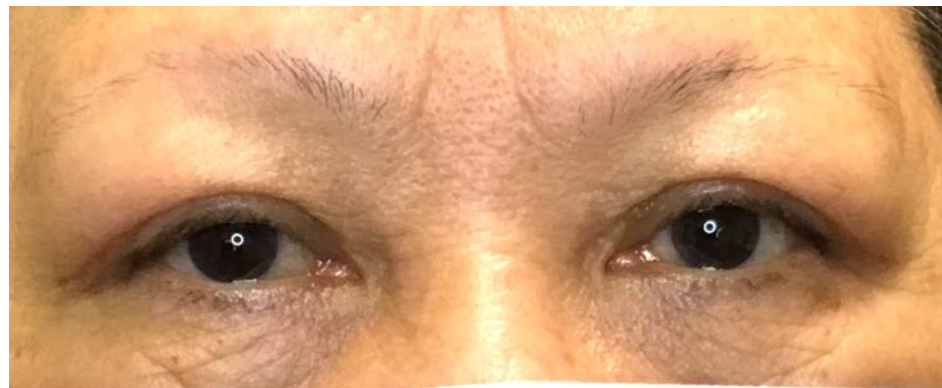

Before & One Month After:
Upper Lid Blepharoplasty



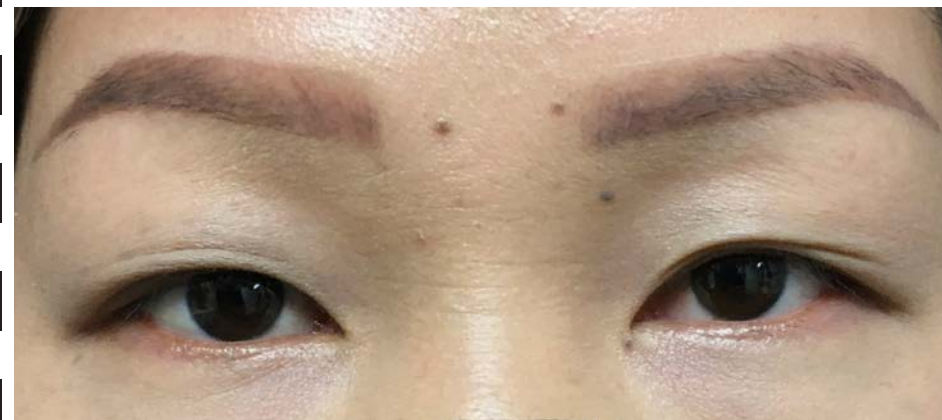

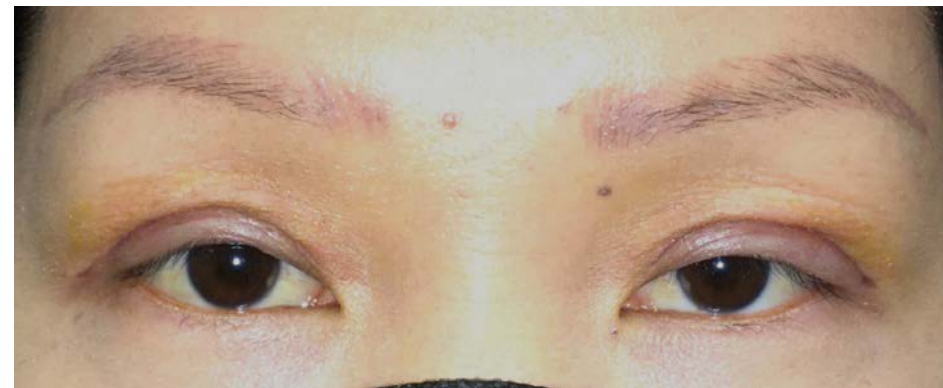

Before & One Week After:
Double Eyelid Surgery



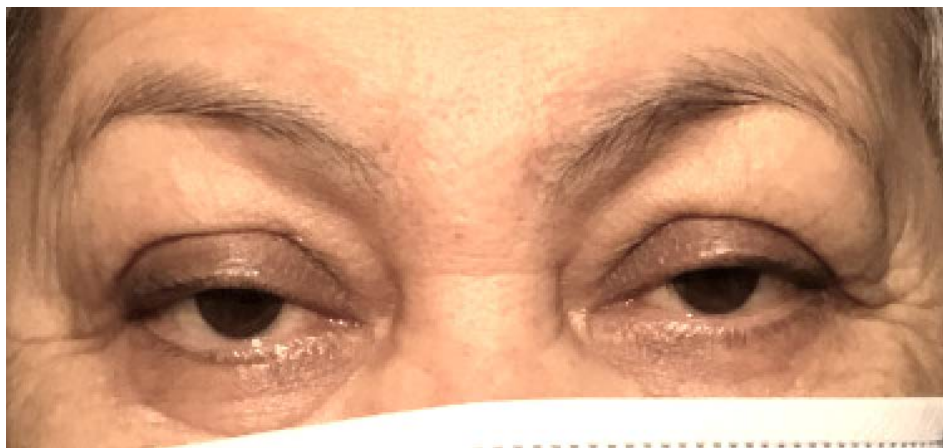

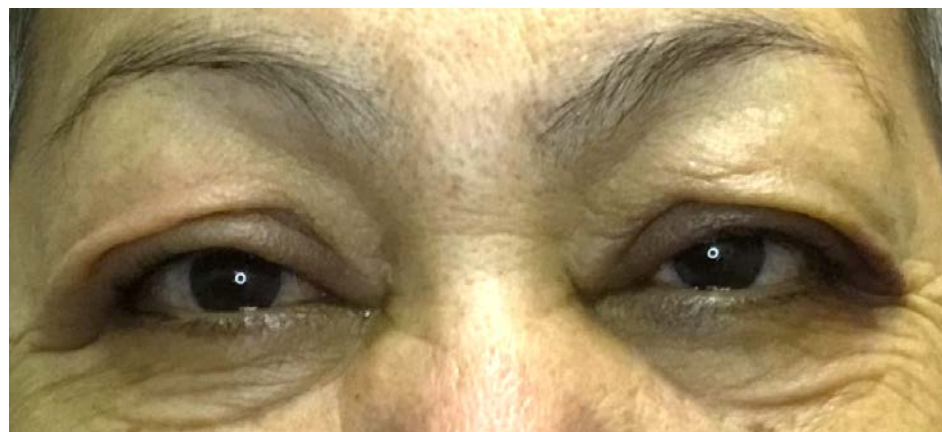

Before & One Month After: Bilateral Internal
Ptosis Repair for Weakened Eyelid Muscle
(No Skin Removal)



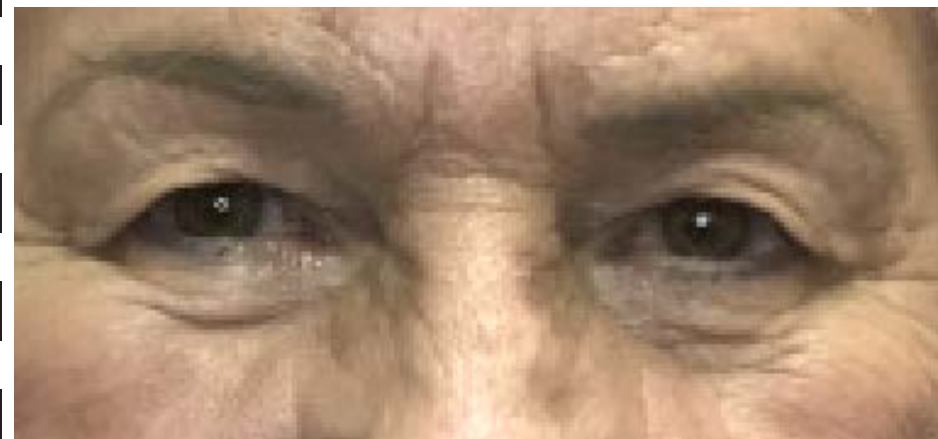

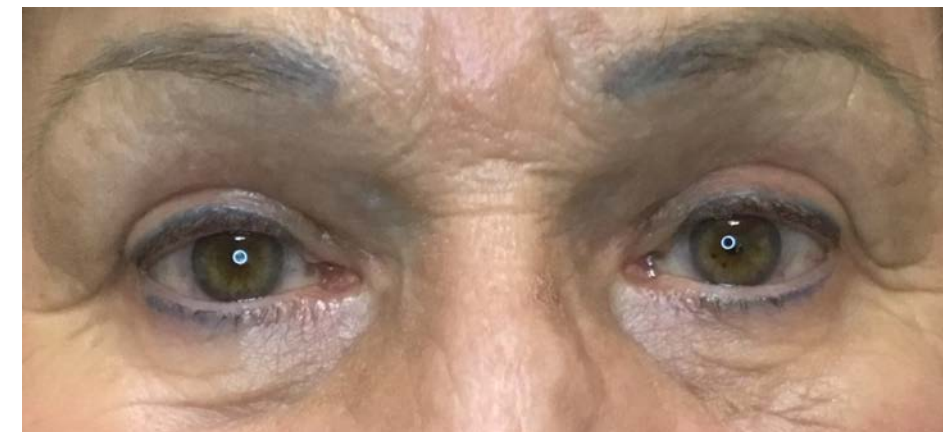

Before & Three Months After:
Upper Lid Blepharoplasty and Brow Lift



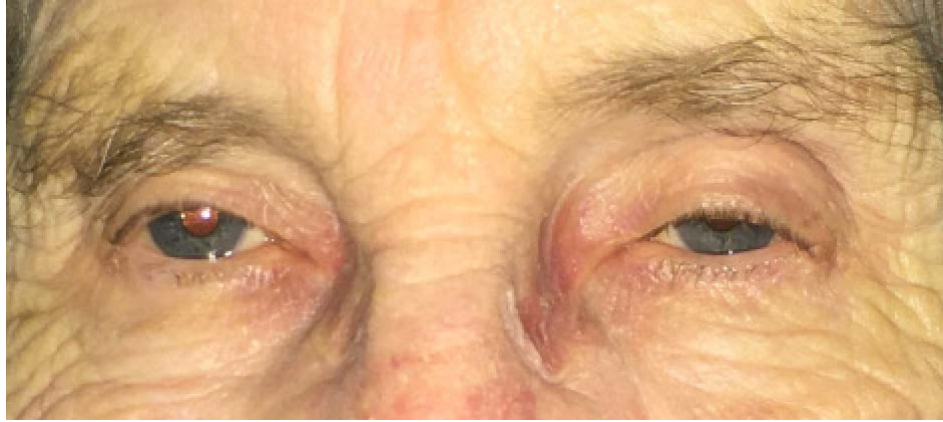

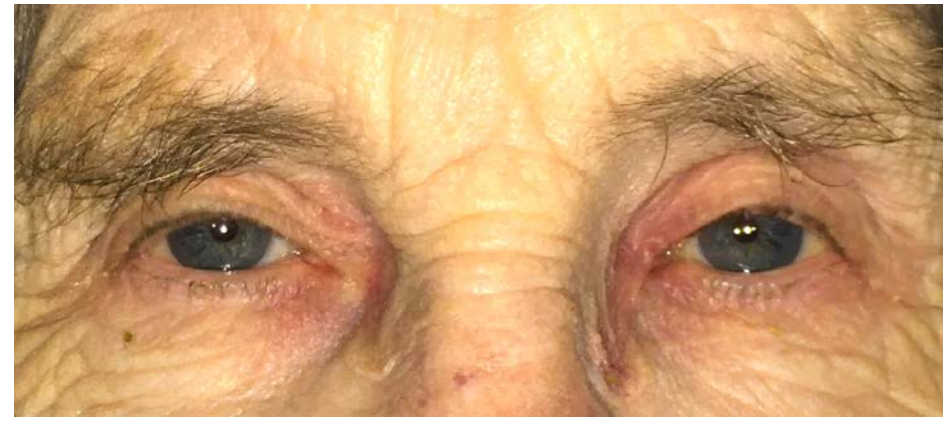

Before & Three Months After:
Internal Ptosis Repair for Drooping Eyelids
Due to Myasthenia Gravis



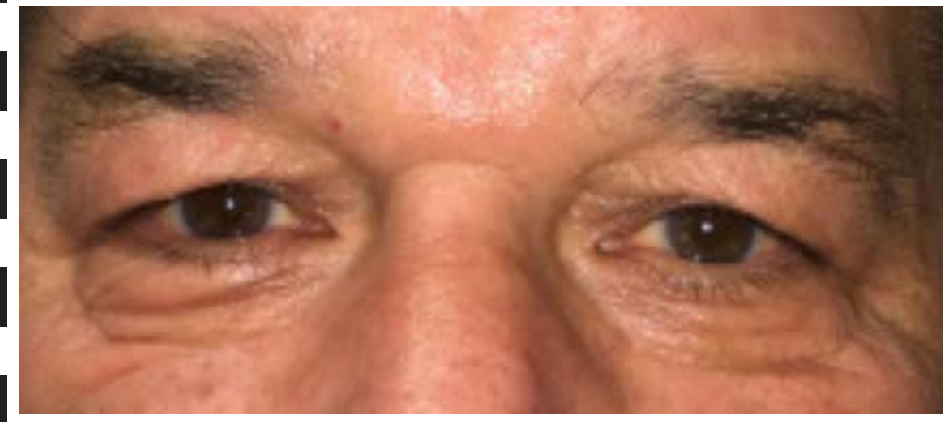

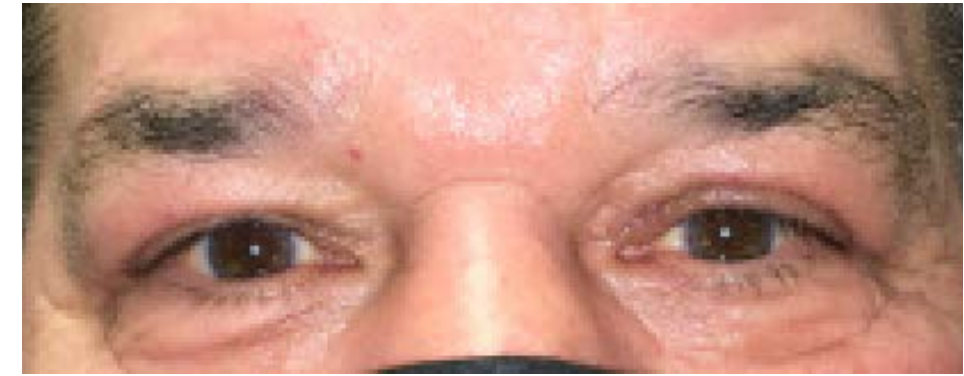

Before & Three Months After:
Upper Lid Blepharoplasty and Brow Lift



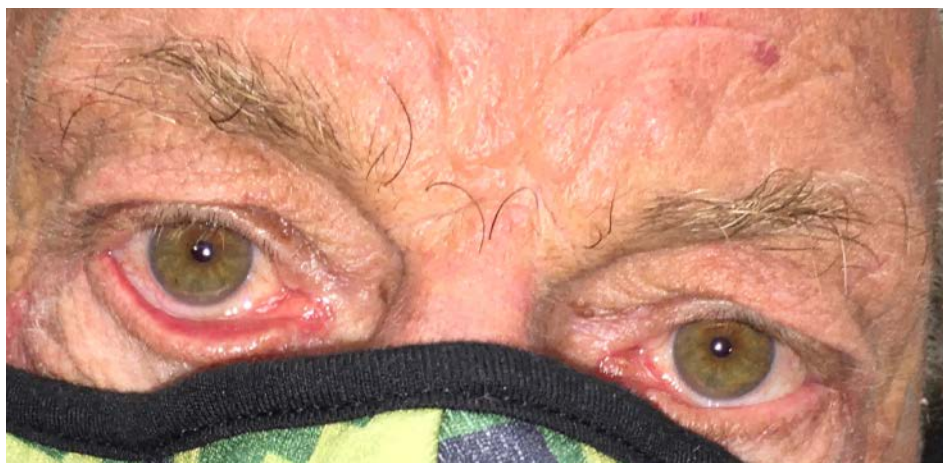

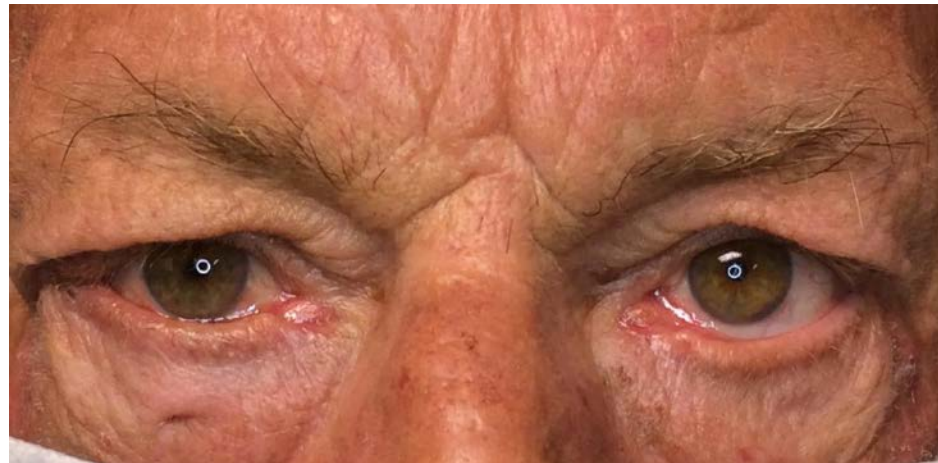

Before & Two Weeks After:
Right Lower Lid Ectropion Repair,
Left Lower Eyelid Surgery Planned in Future



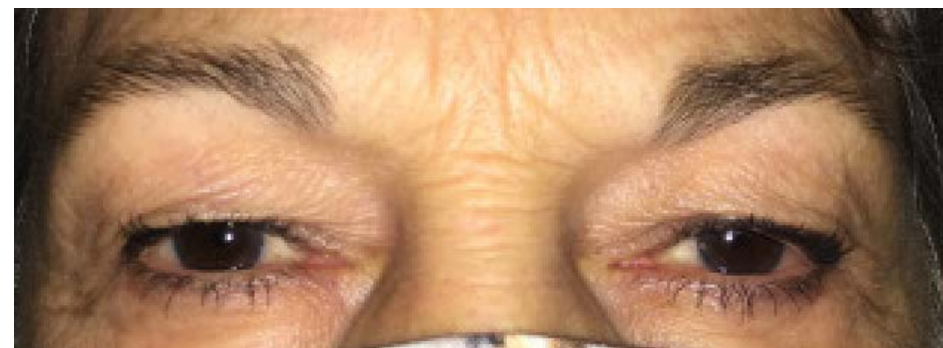

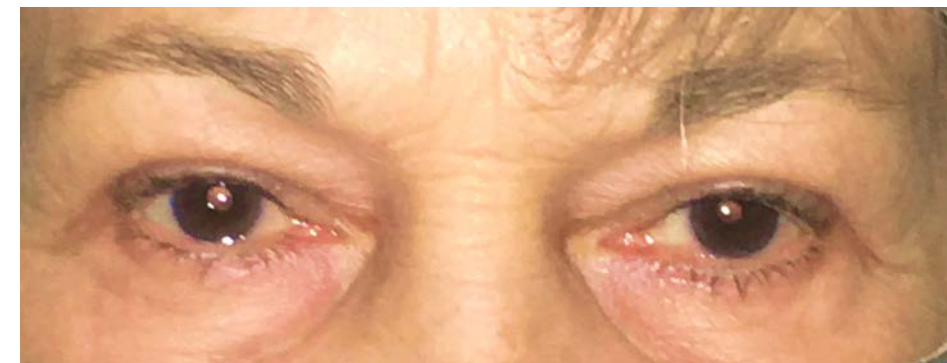

Before & One Month After:
Upper Lid Blepharoplasty



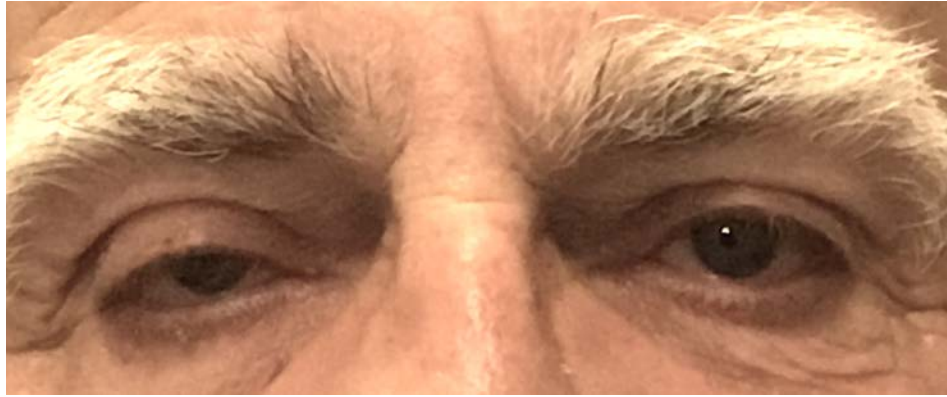

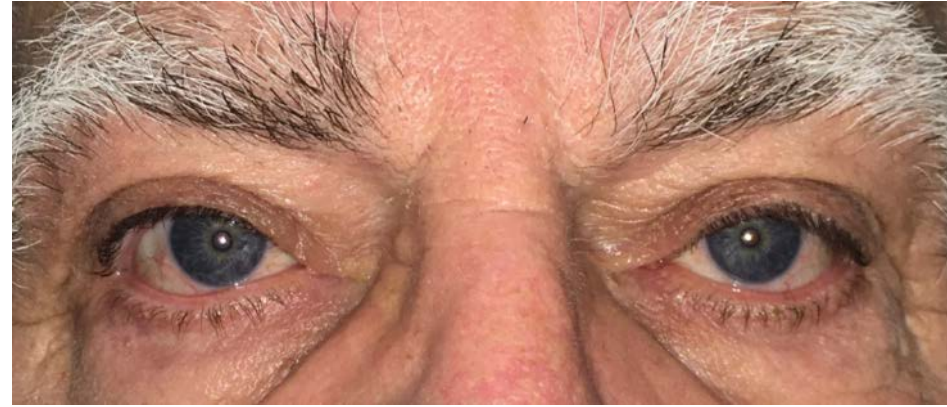

Before & One Month After:
Right Upper Eyelid Repair (Third Nerve Palsy)



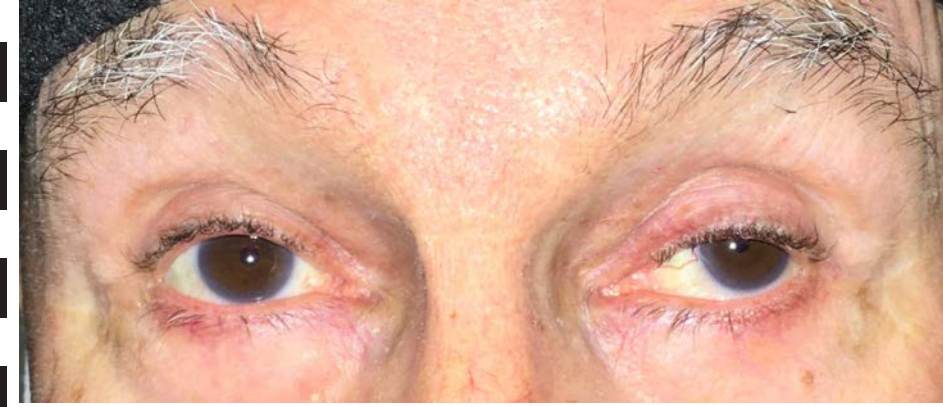

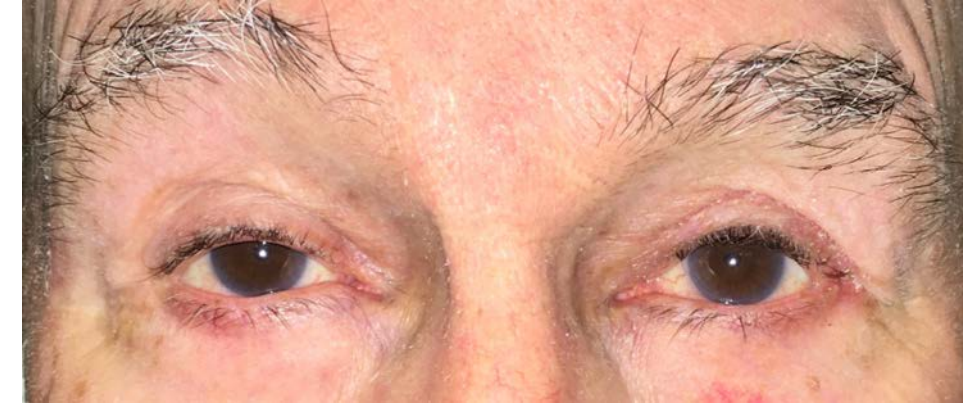

Before & Two Months After:
Left External Ptosis Repair (Myasthenia Gravis)



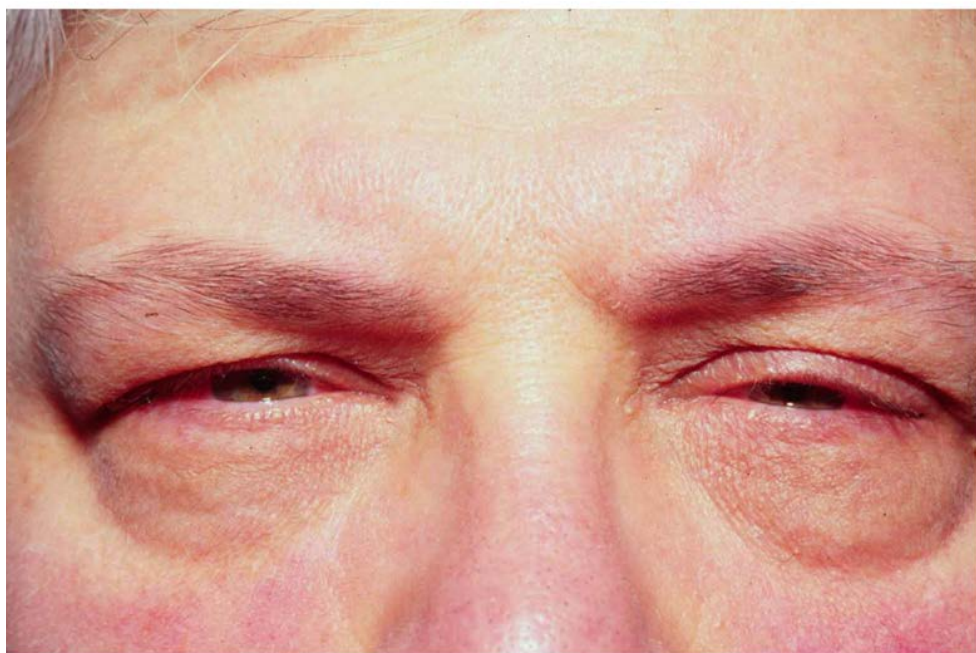

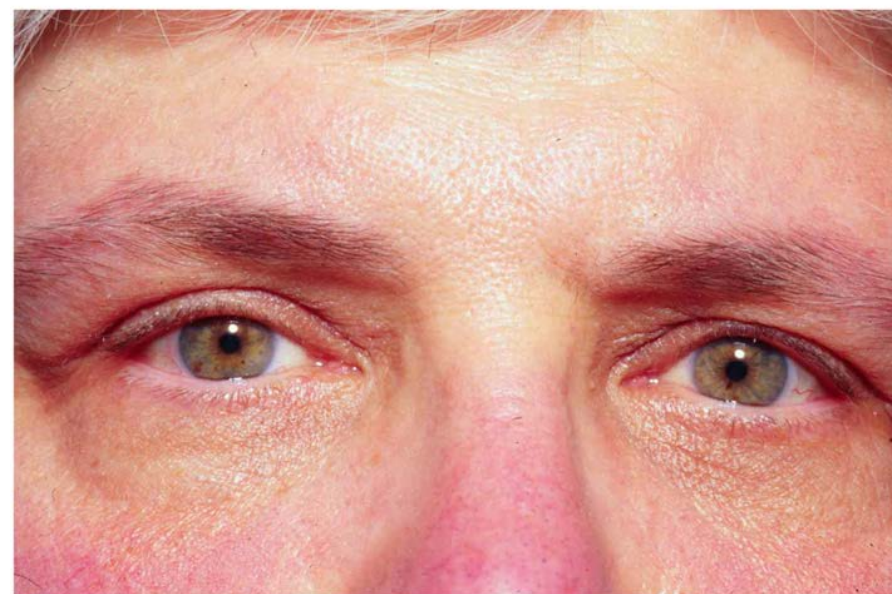

Before & Two Months After: Left External
Ptosis Repair, Internal Brow Lift and
Blepharoplasty (Myasthenia Gravis)



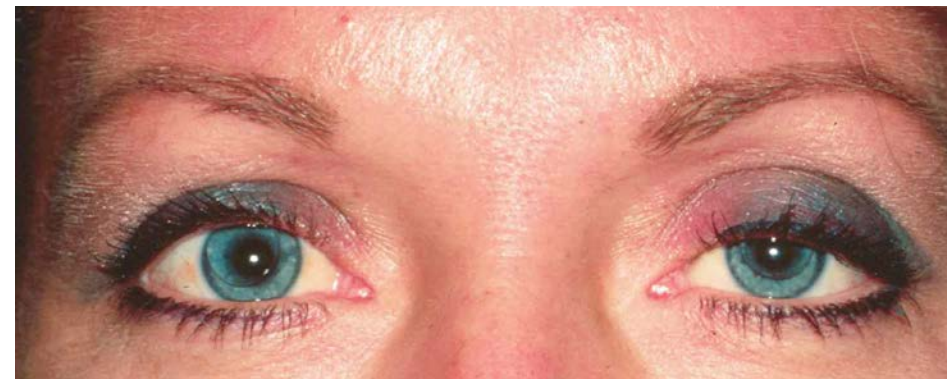

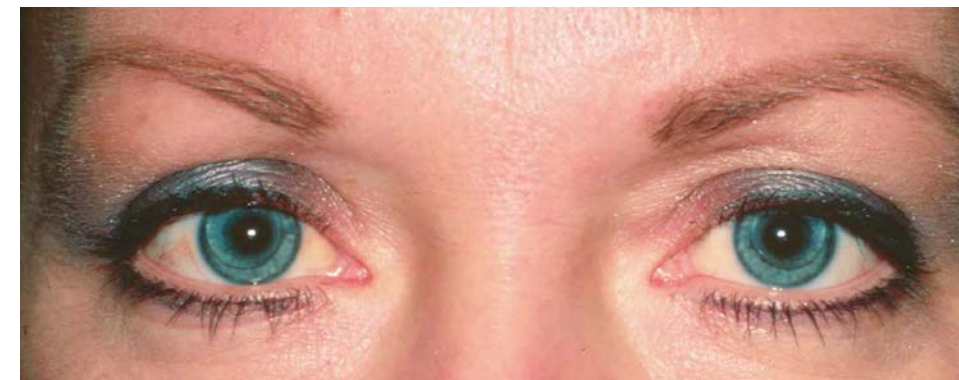

Before & After:
Left External Levator Tuck



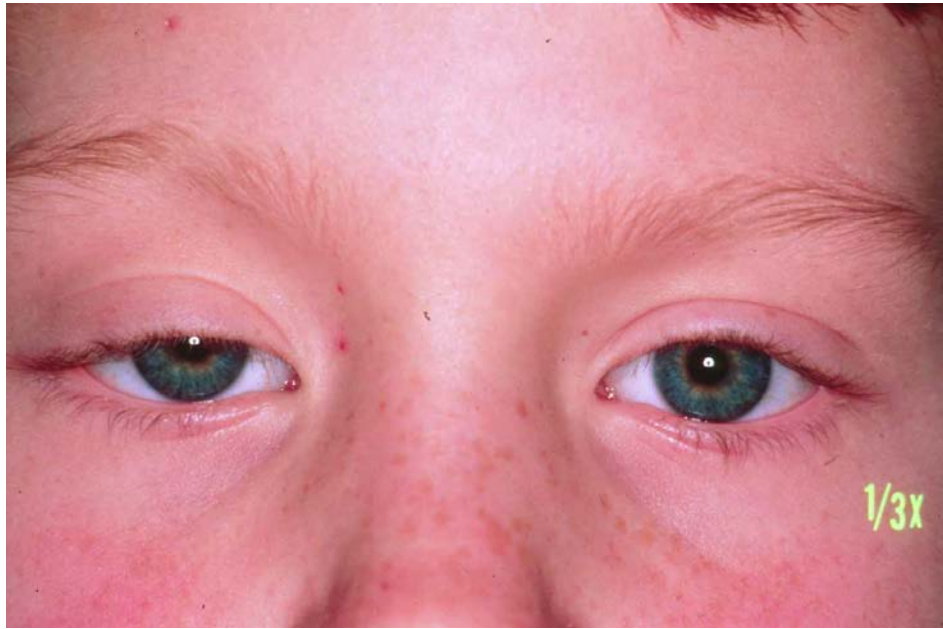

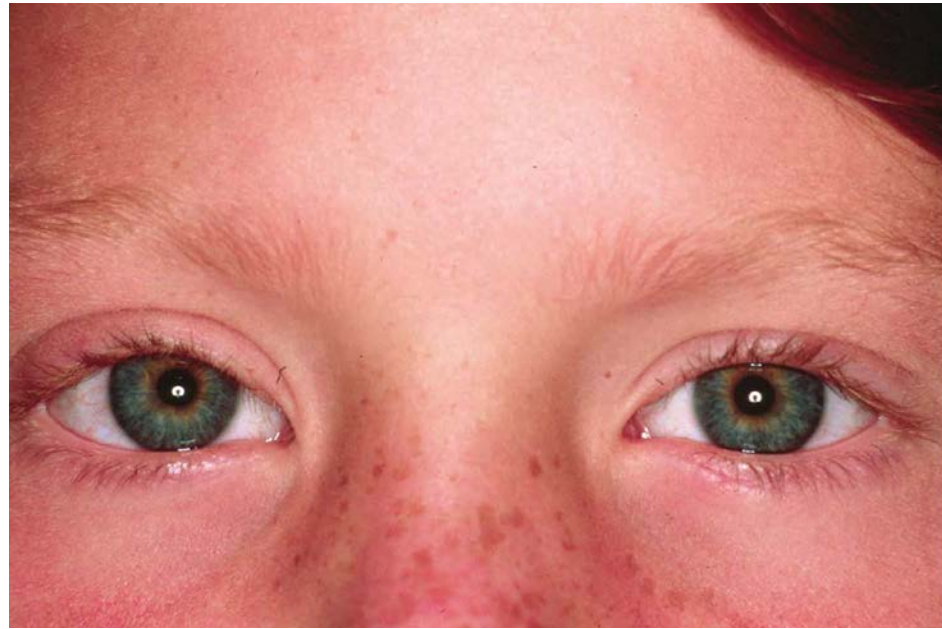

Before & After:
Unilateral Frontalis Sling For Congenital Ptosis



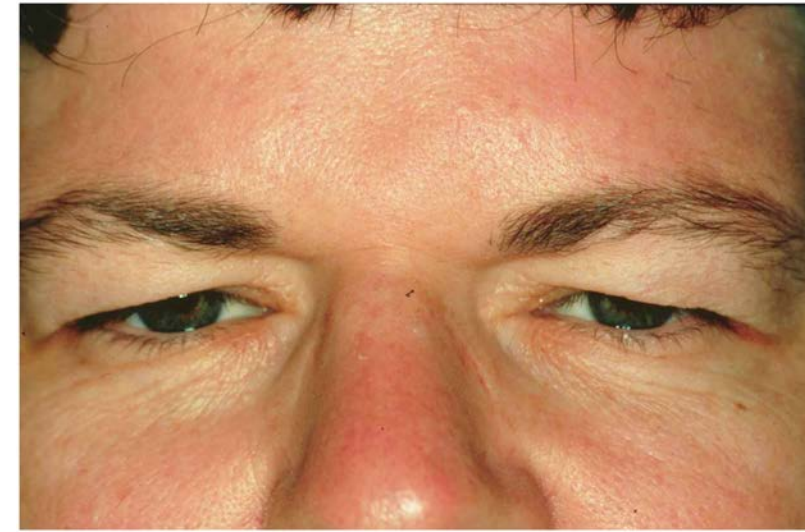

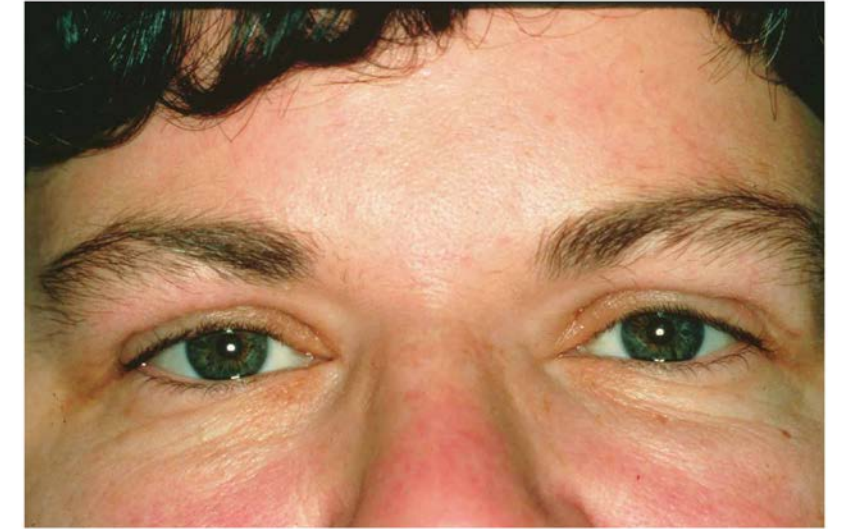

Before & After:
Upper Lid Blepharoplasty and Brow Lift



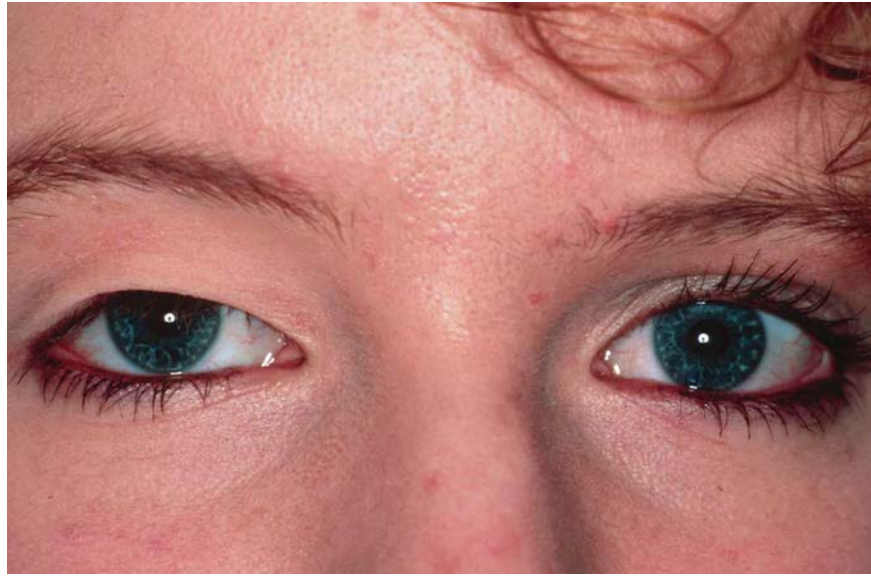

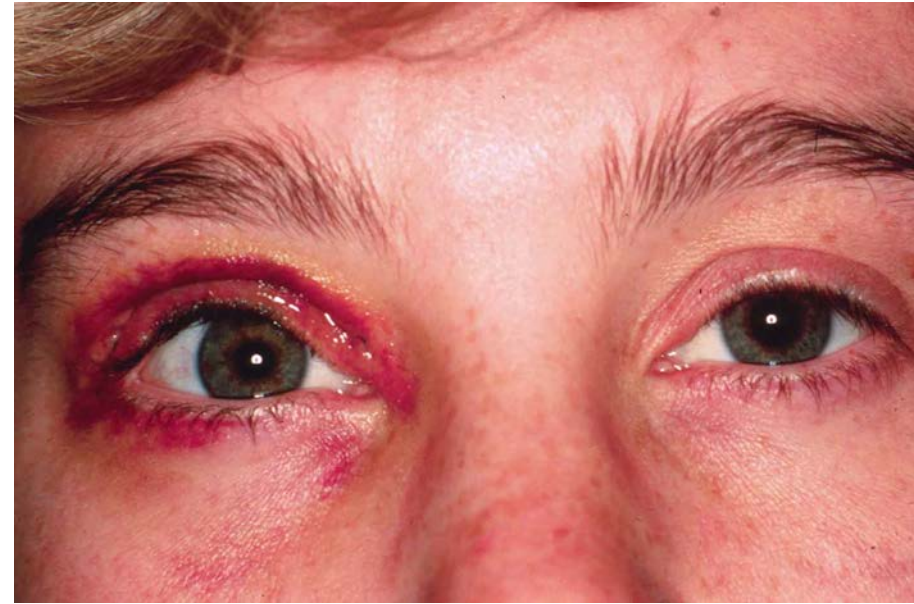

Before & One Week After:
External Ptosis Repair for Congenital Ptosis



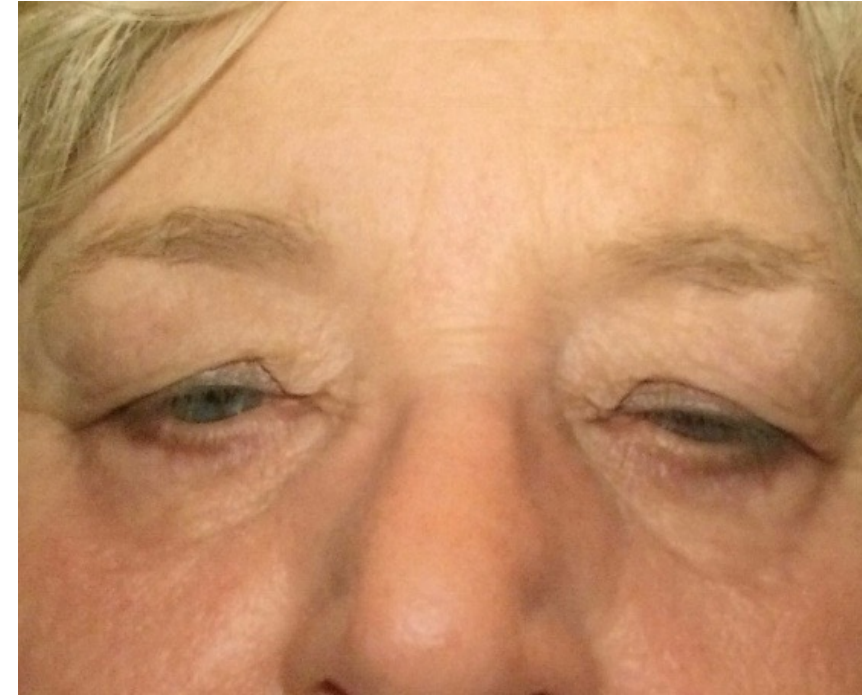

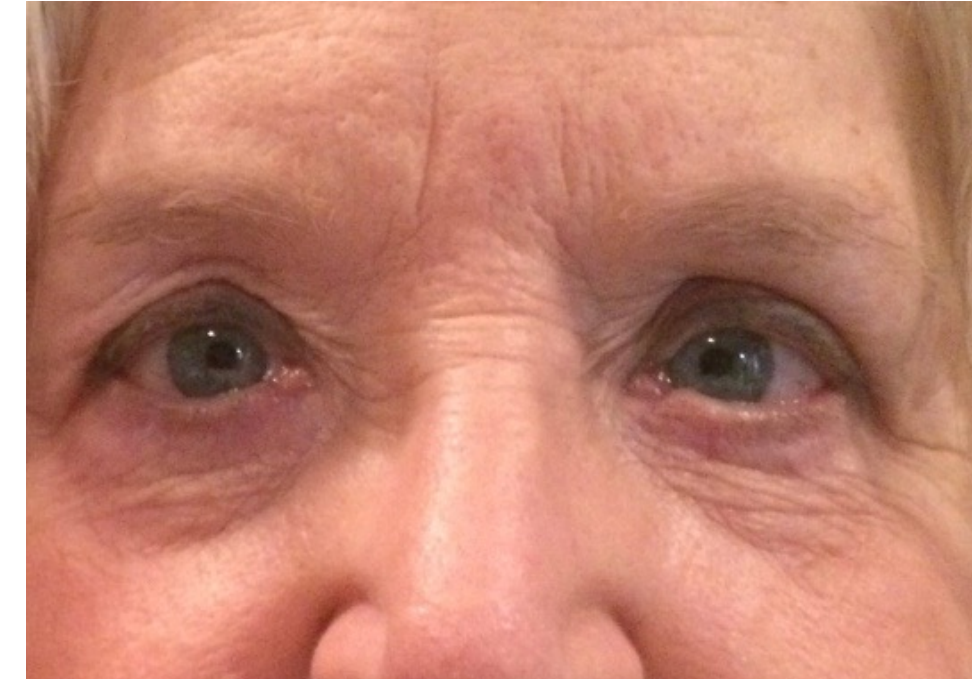

Before & After:
Upper Eyelid Blepharoplasty



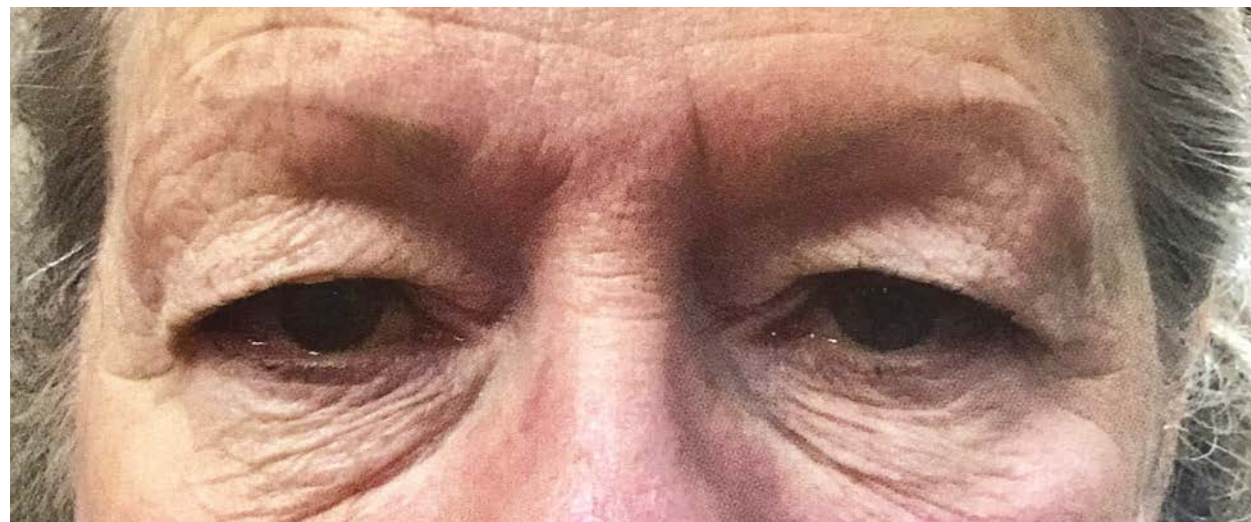

Before & After:
Upper and Lower Eyelid
Blepharoplasty



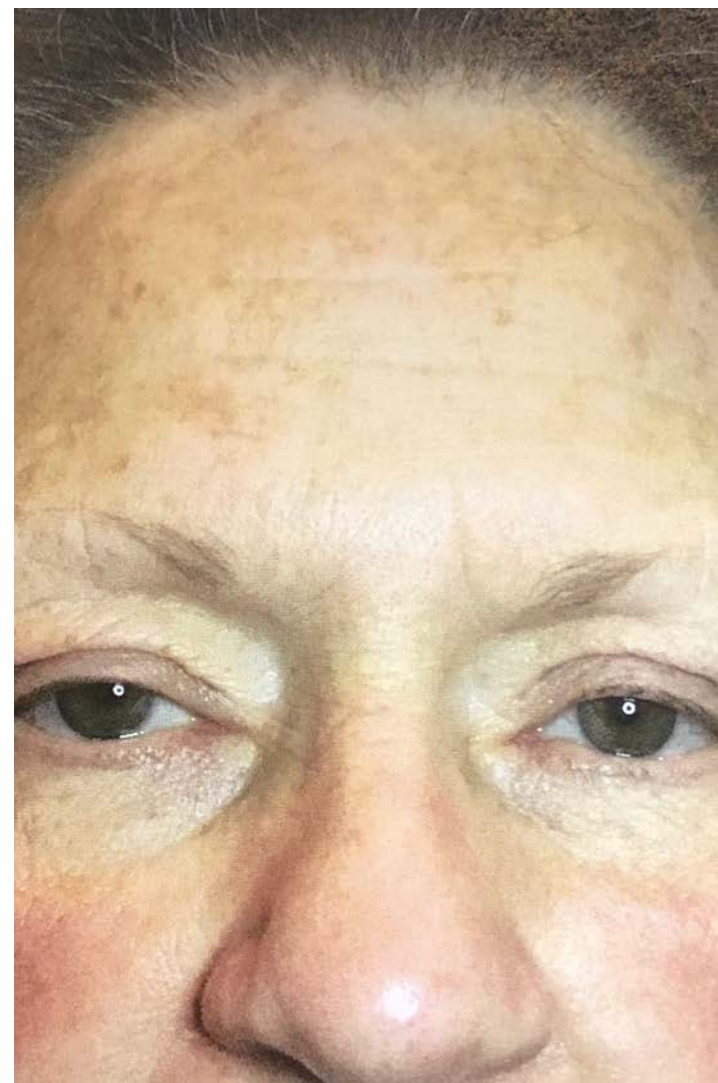

Before & After:
Upper Eyelid Blepharoplasty





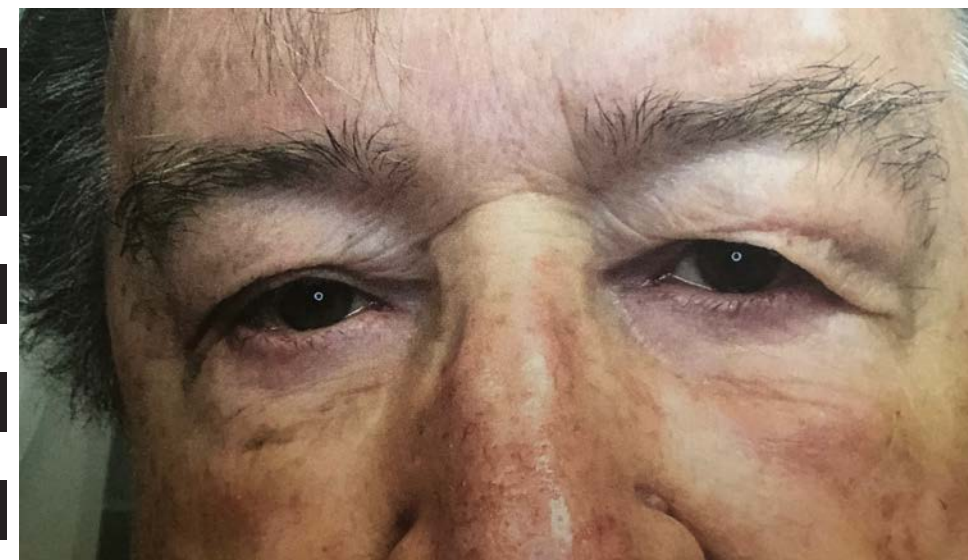

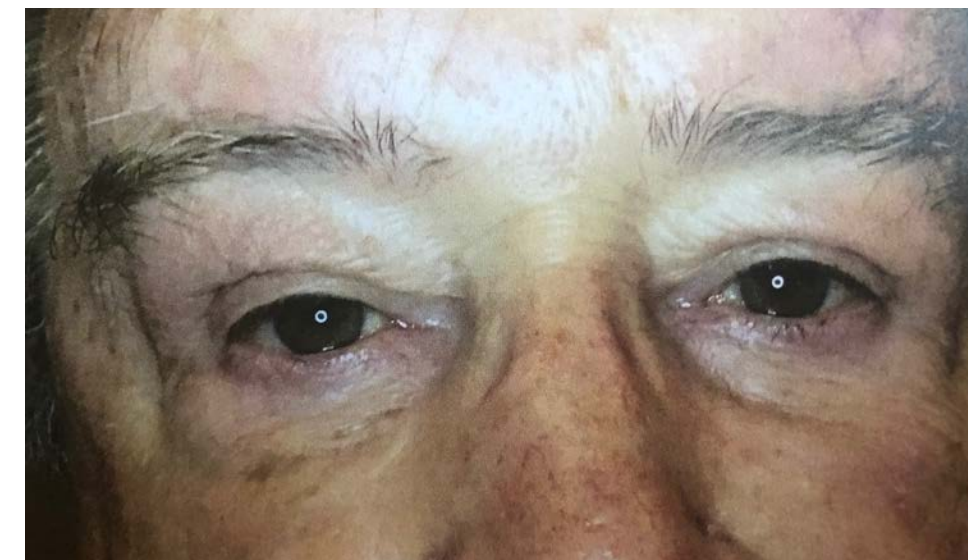

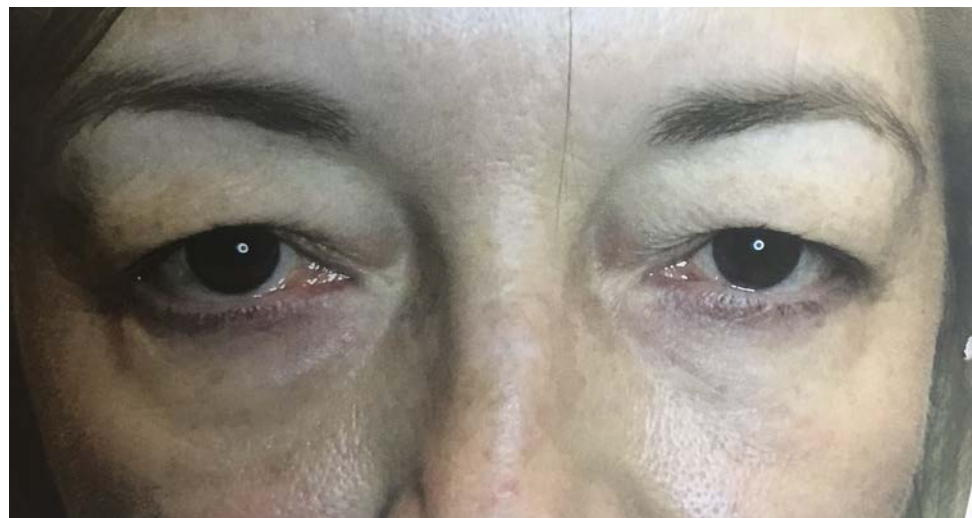

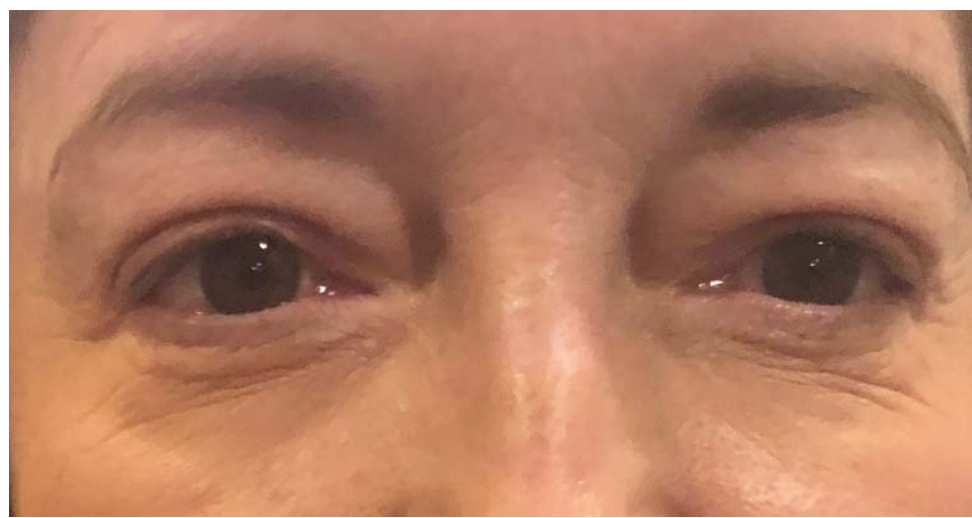

Before & After:
Upper Eyelid Blepharoplasty

Before & After:
Upper and
Lower Eyelid
Blepharoplasty
(Sleep Apnea)





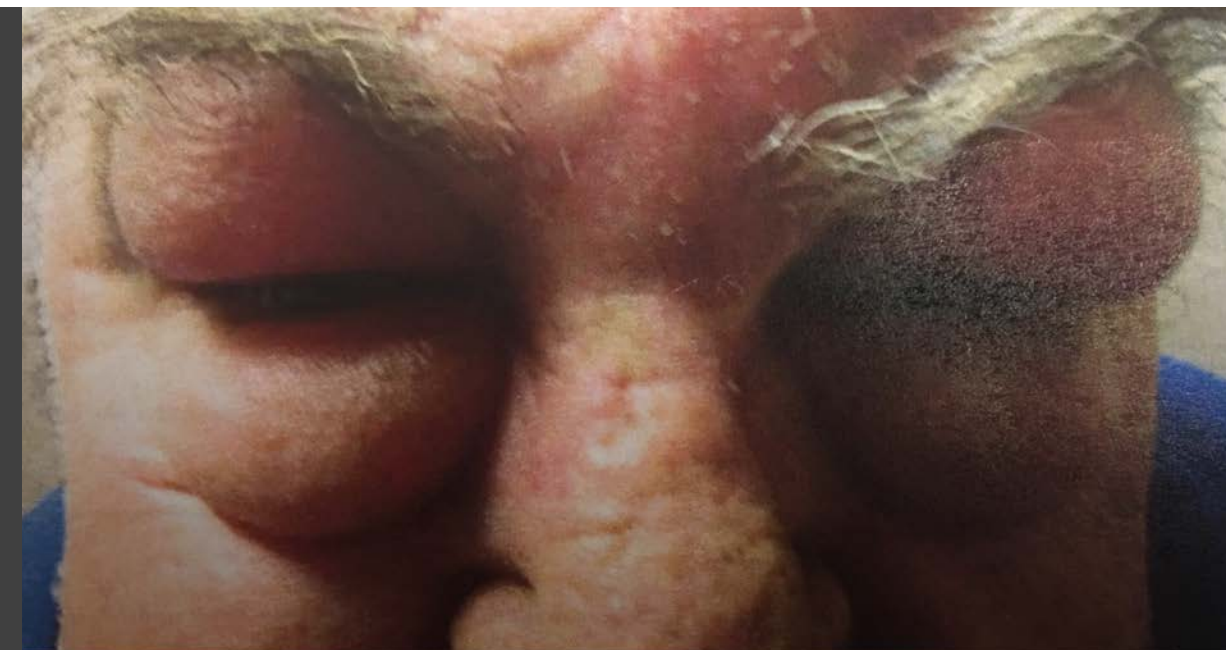

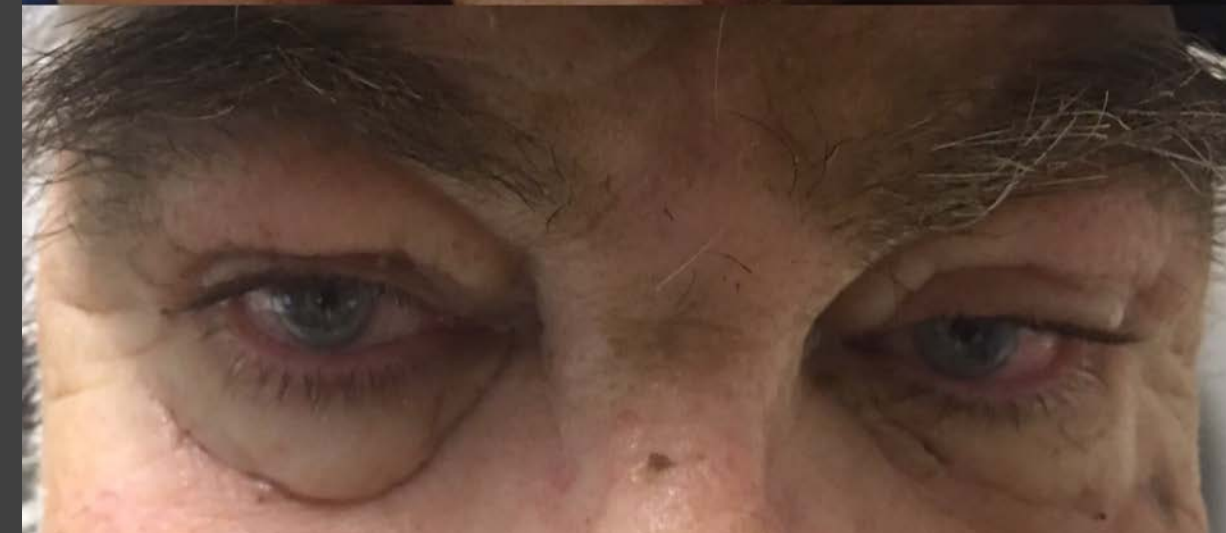

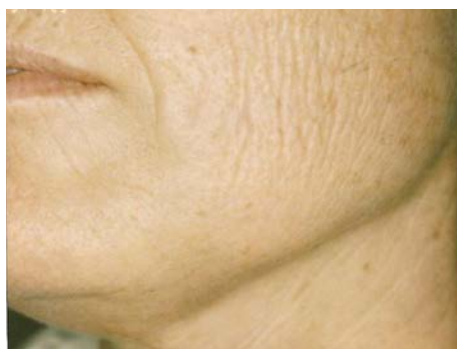

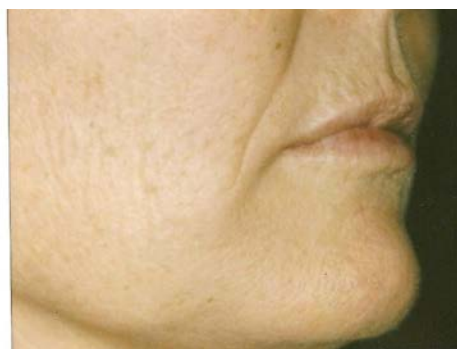

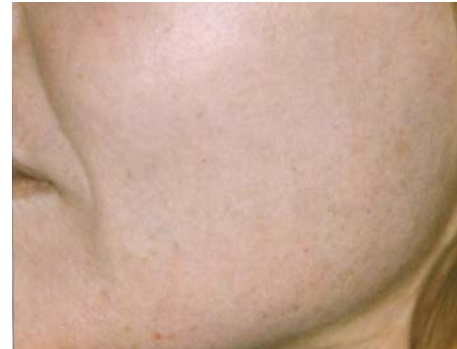

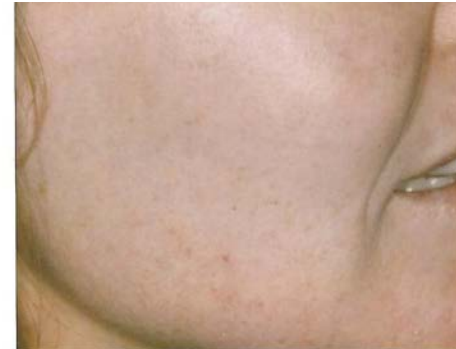

Before & One Month After:
Skin Resurfacing



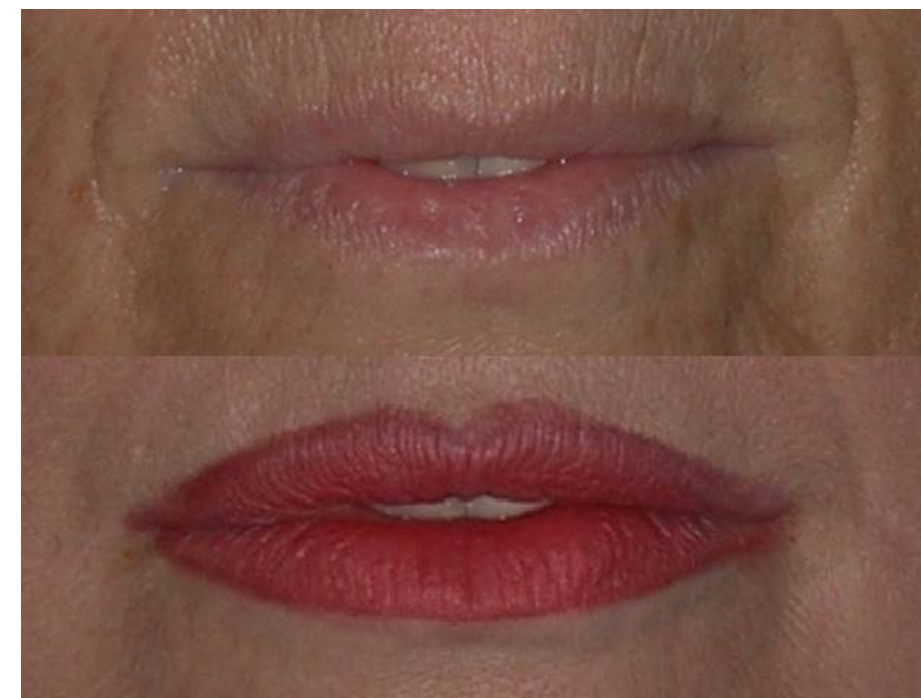

Before & One Month After:
Botox Lip Flip and Restylane Refyne



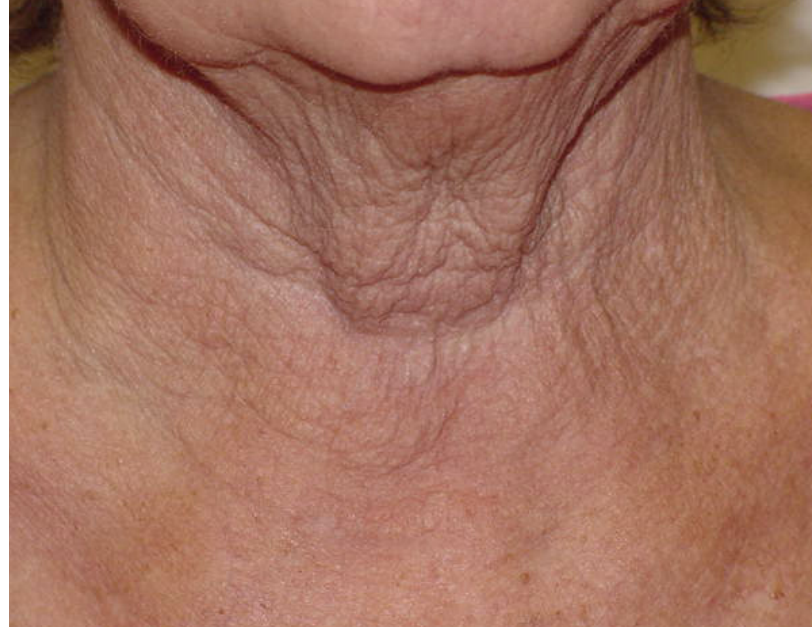

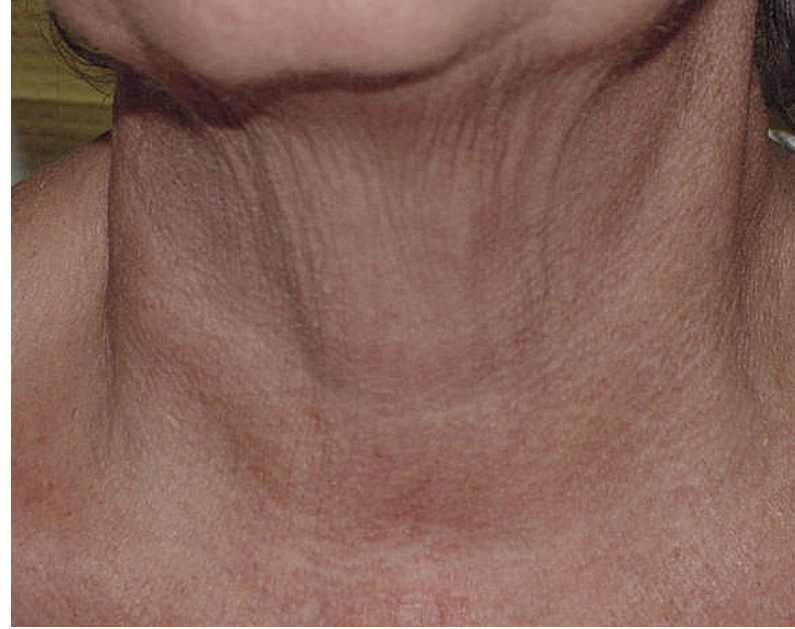

Before & Three Months After:
Skin Resurfacing x 3



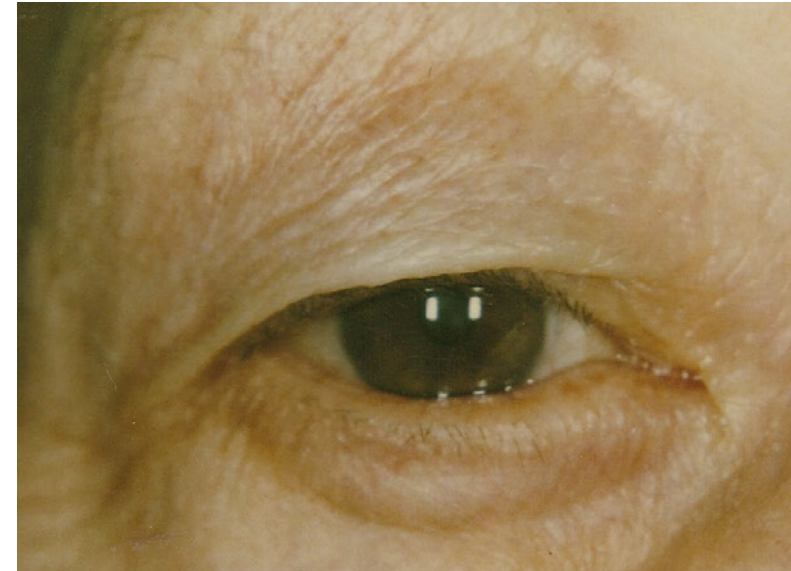

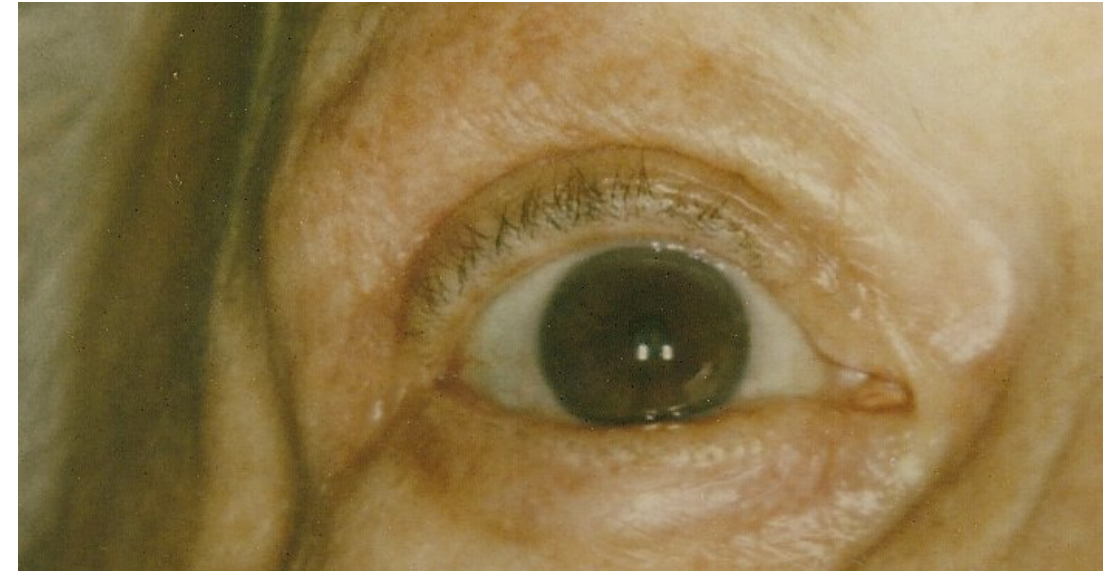

Before & After: Upper Lid Blepharoplasty
and External Levator Muscle Lift



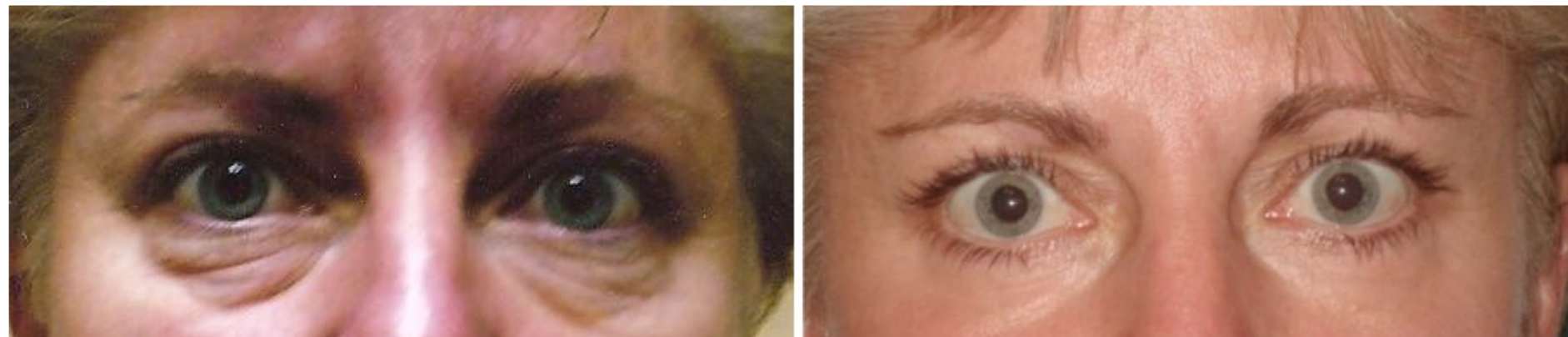

Before & After:
Lower Lid Blepharoplasty & Skin Resurfacing



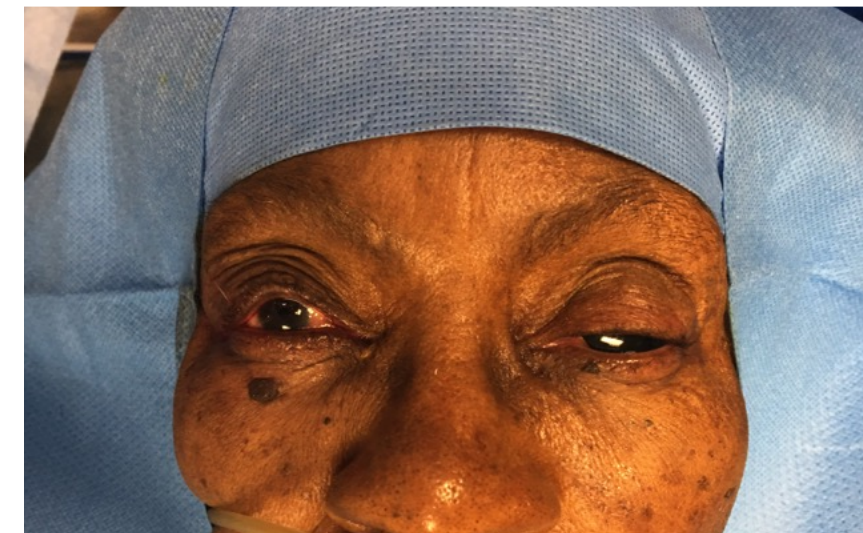

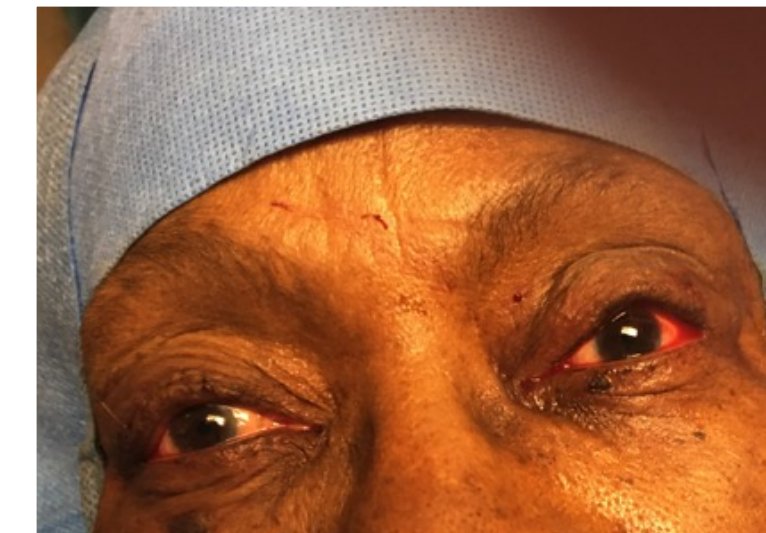

Before & Immediately After:
(in operating room) Internal Ptosis Repair



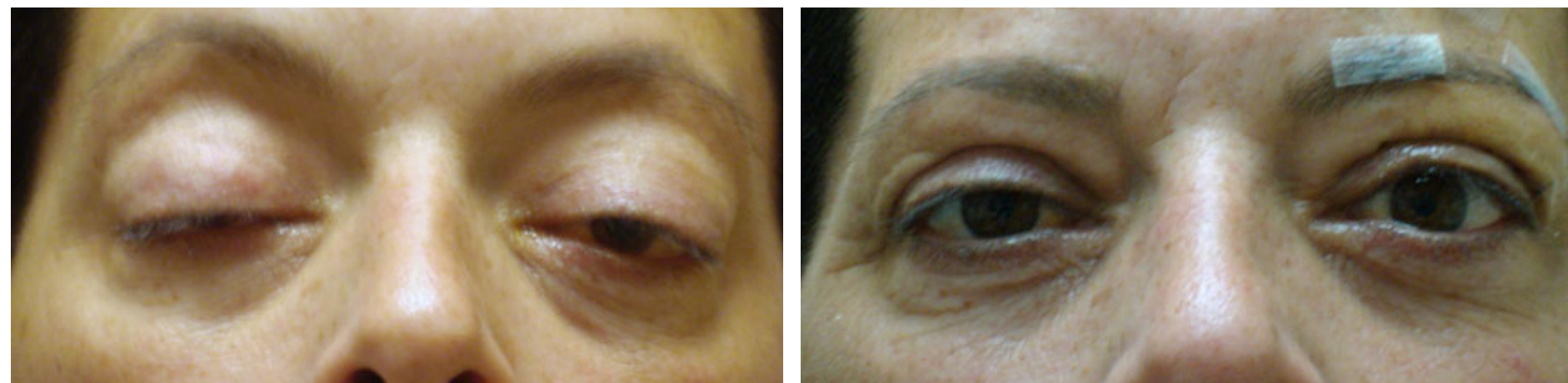

Before & After: One Week Post-Op
Frontalis Sling for Myasthenia Gravis



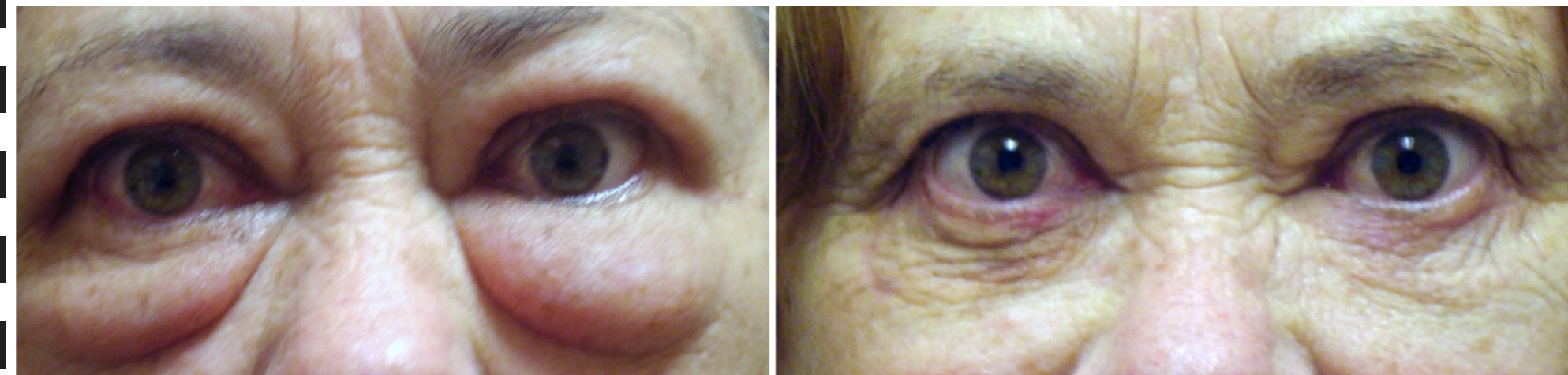

Before & After:
Thyroid Eye Disease Decompression



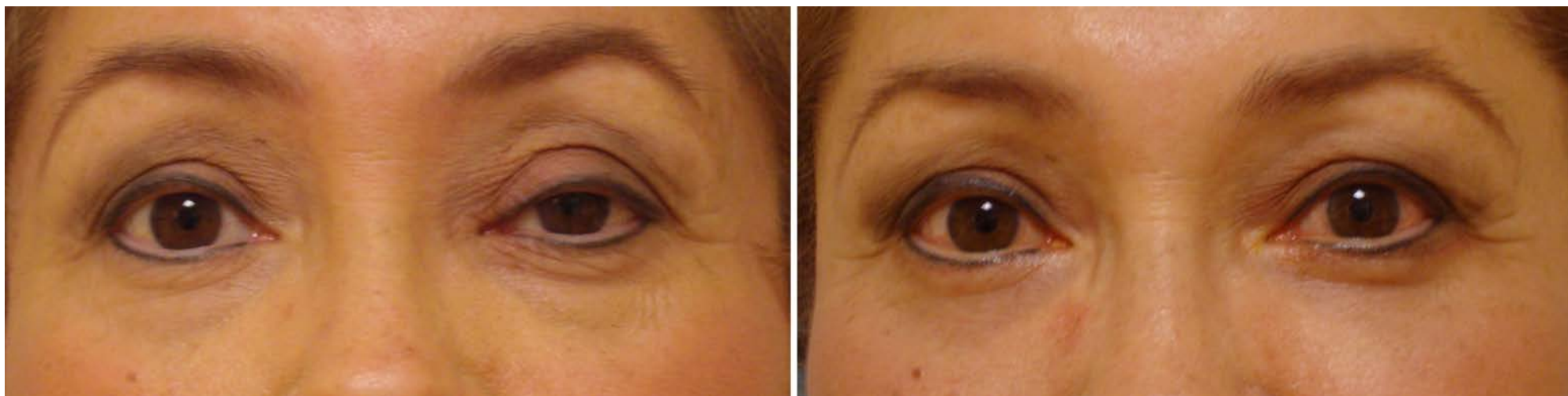

Before & After:
Internal Ptosis Repair Left Eye



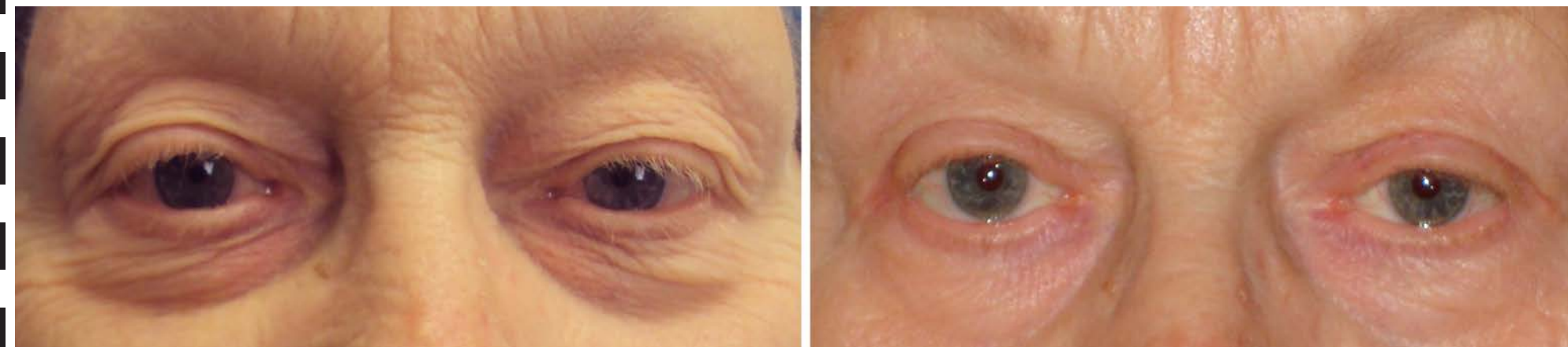

Before & After:
Upper and Lower Lid Blepharoplasty



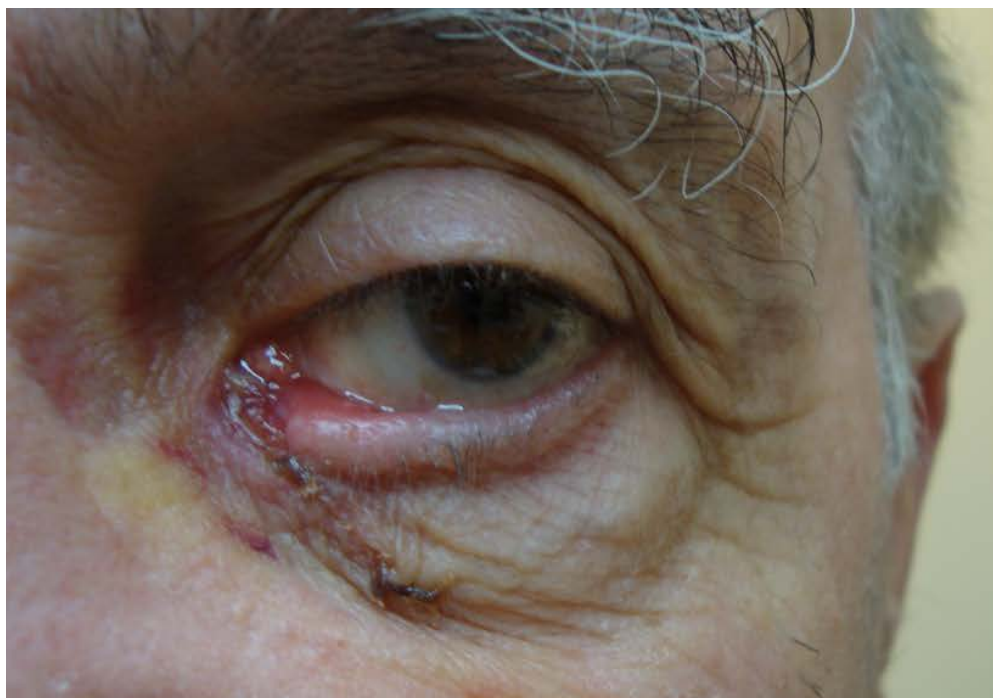

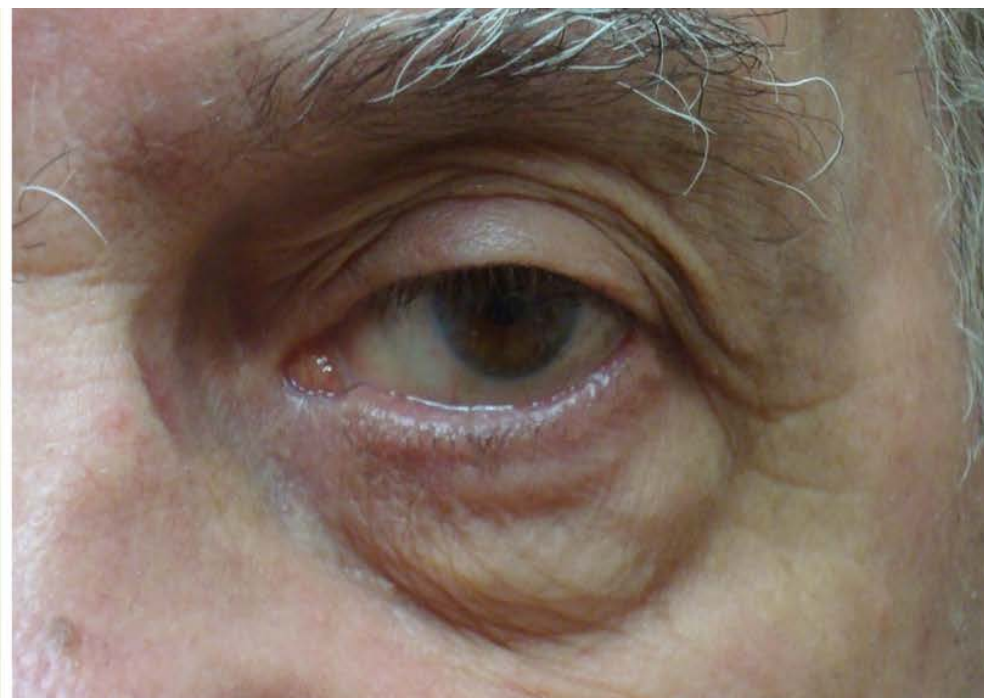

Before & After: Left Lower Eyelid Excision
of Cancer and Reconstruction



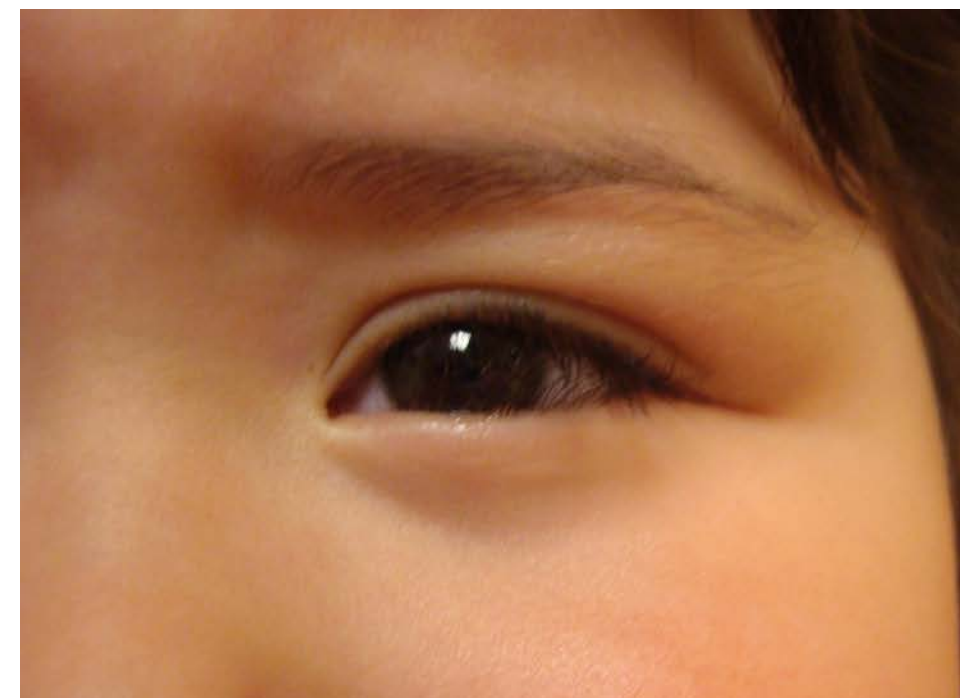

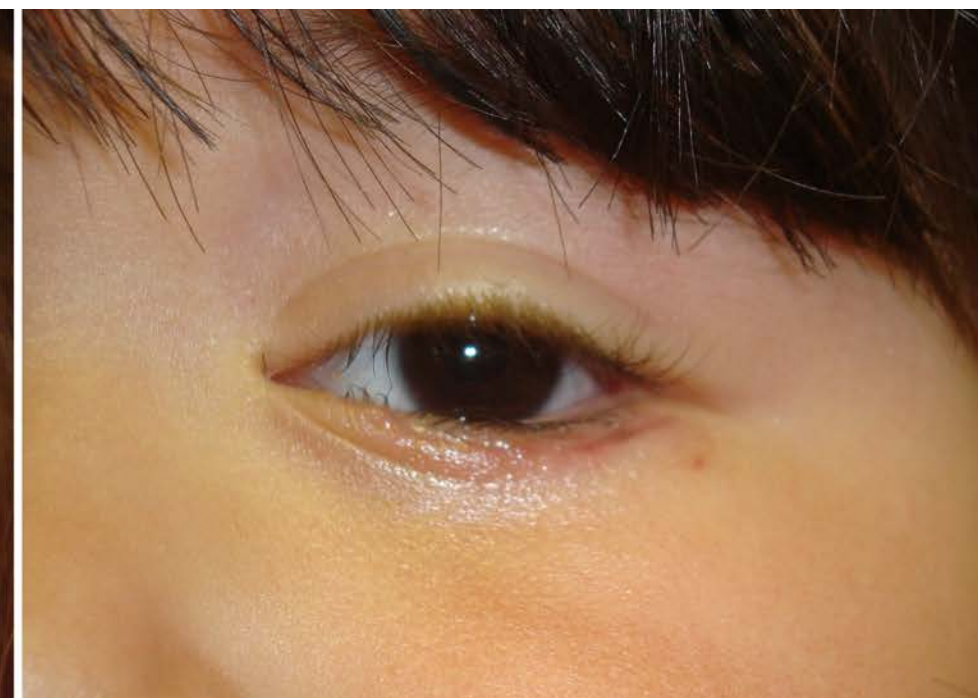

Before & After:
Left Entropion Repair



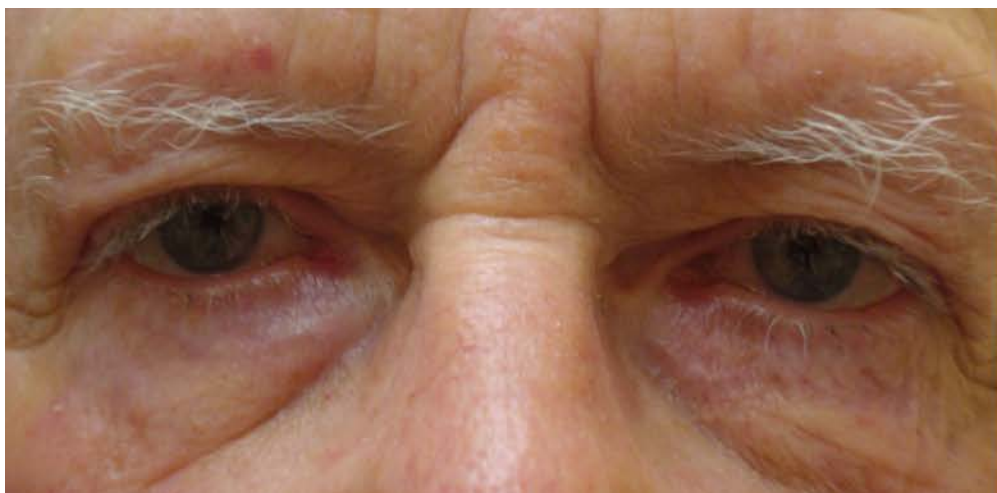

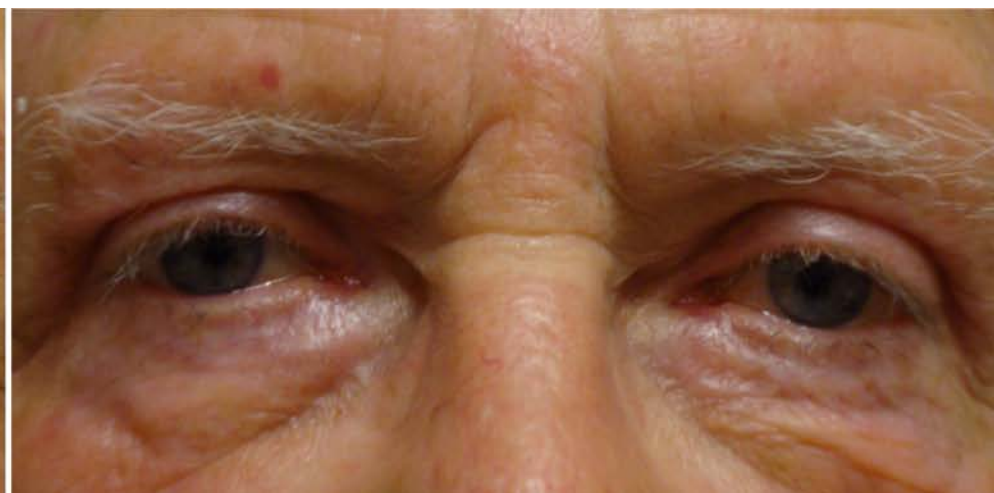

Before & After:
Upper Eyelid Blepharoplasty



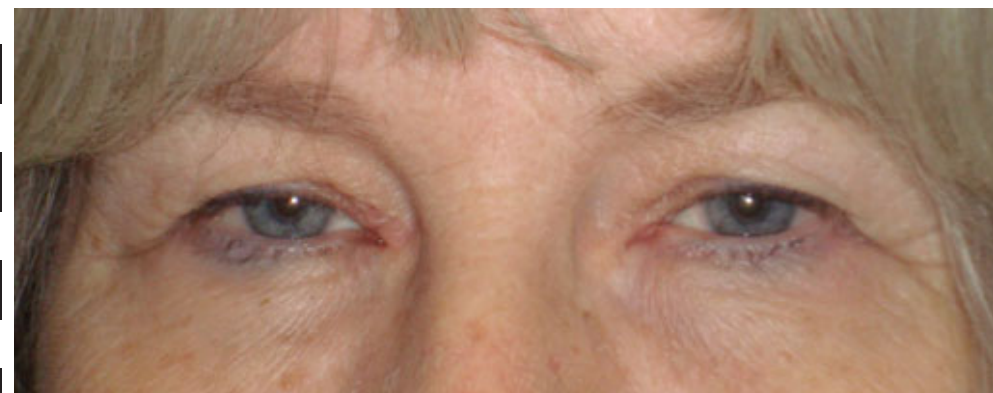

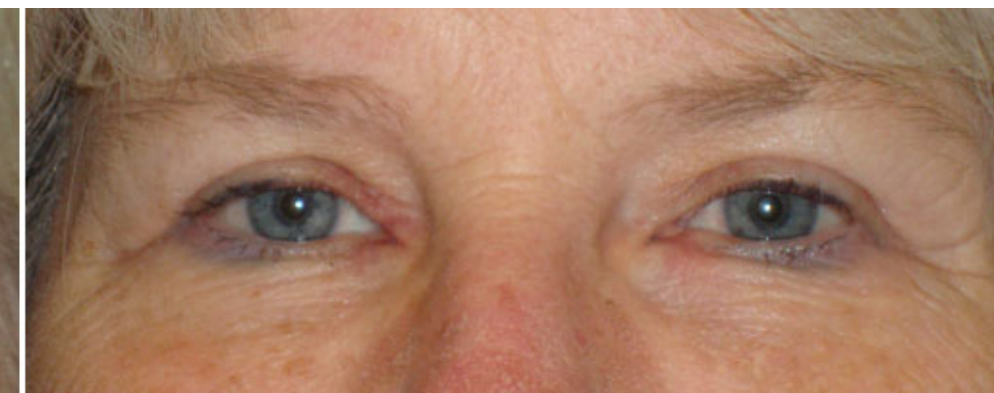

Before & After:
Upper Lid Blepharoplasty



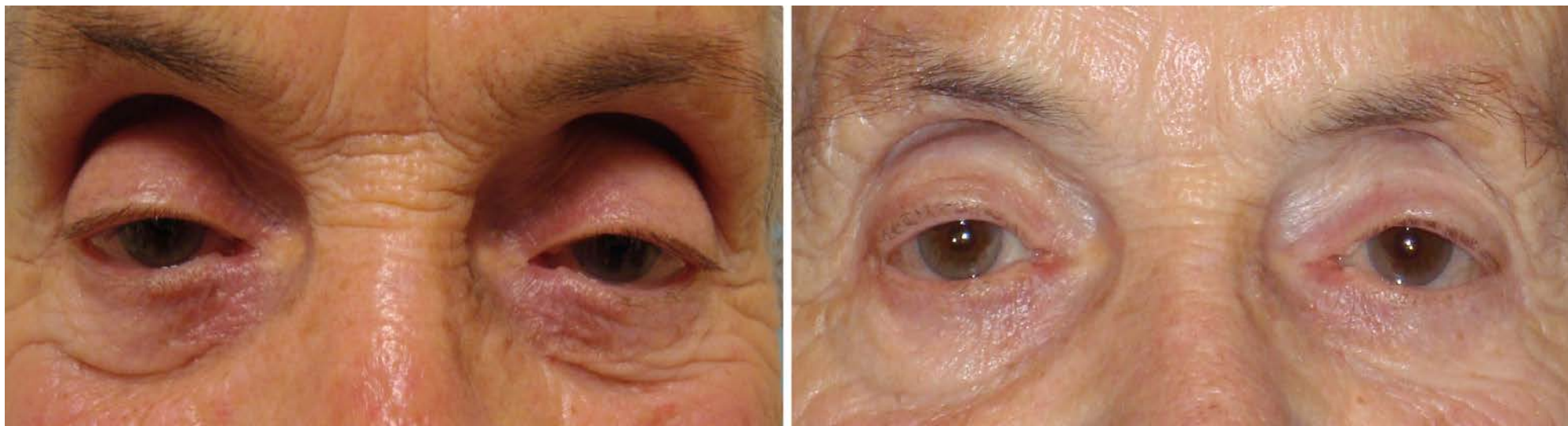

Before & After:
Internal Ptosis Repair



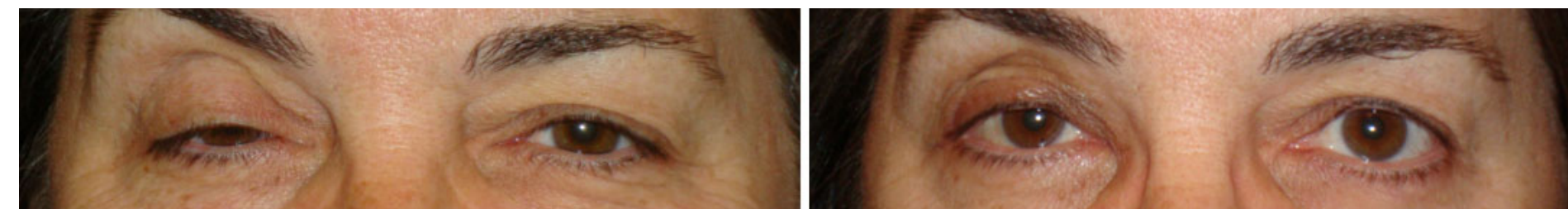

Before & After: External Ptosis Repair,
Right Eye (Myasthenia Gravis)



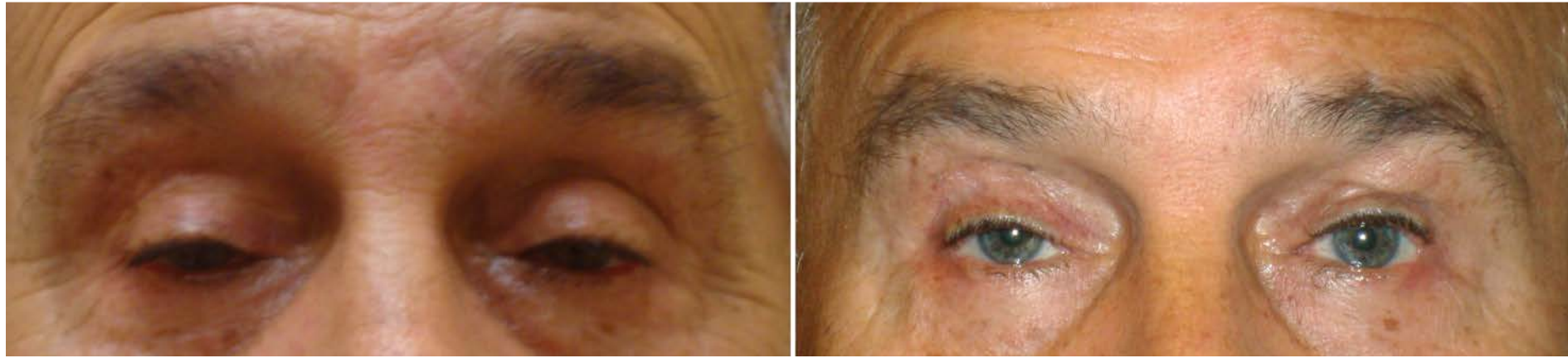

Before & After:

 Frontalis Sling for CPEO (Chronic
 Progressive External Ophthalmoplegia)



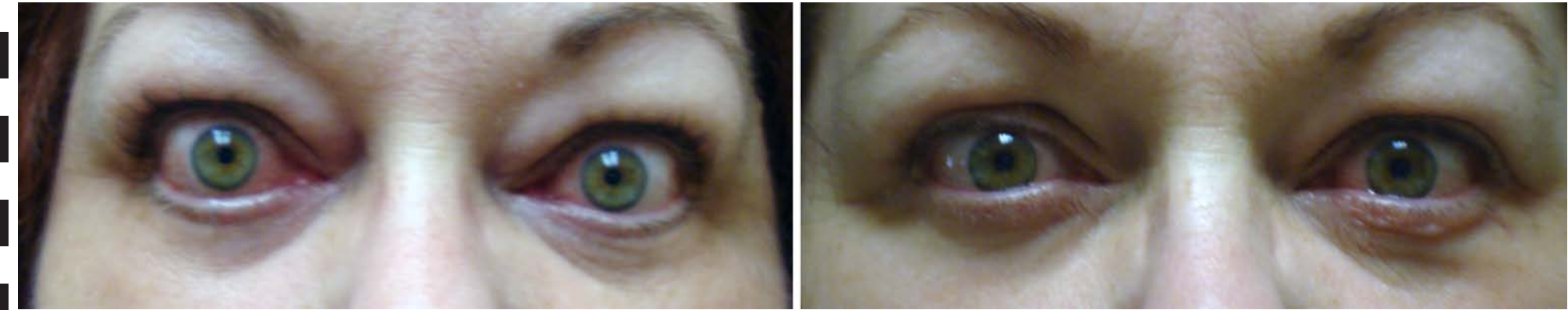

Before & After: Eyelid Retraction Repair

 for TED (Thyroid Eye Disease)



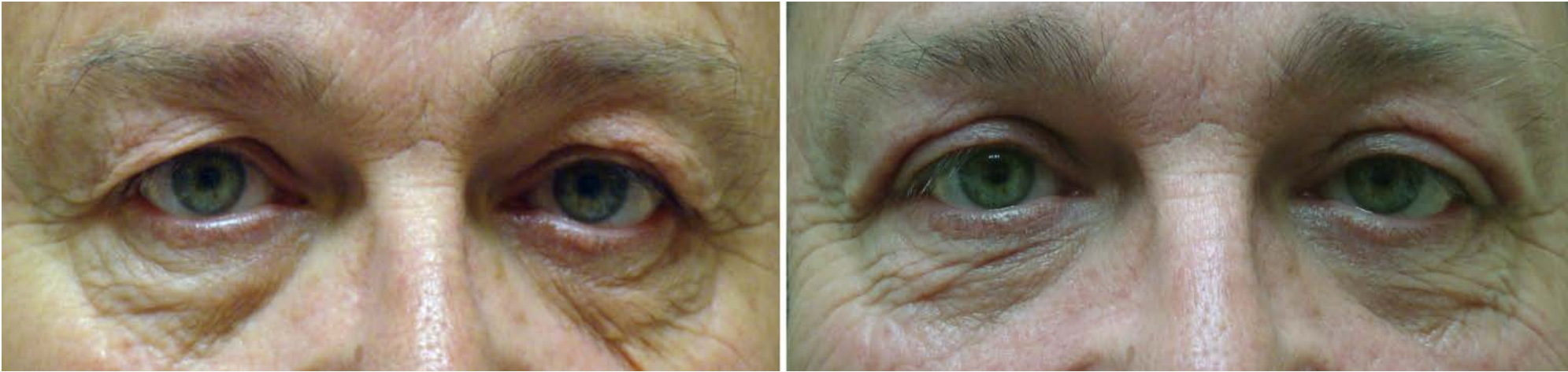

Before & After:

Upper Eyelid Blepharoplasty



Kimberly Cockerham, MD



C: 650-804-9270

O: 619-810-1275

F: 619-215-0404



CockerhamMD@gmail.com



CockerhamMD.com